

# Kronik total oklüzyonda retrograd yaklaşım

---



**UZM.DR. MÜSLÜM ŞAHİN**

**KARTAL KOŞUYOLU YÜKSEK İHTİSAS  
EĞİTİM VE ARAŞTIRMA HASTANESİ**

# Hasta

---

- 65 yaşında erkek hasta
- CCS class II SAP kliniği mevcut.

# Hikayesi



- 2008 de RCA ve Cx'e stent implantasyonu, 2010 da CABGx3( Lima-LAD, Ao-Cx, Ao-RCA)

## Risk faktörleri

1. Hipertansiyon
2. Hiperlipidemi

# Fizik Muayene

---

- Apikal sistolik üfürüm(2/6).
- Solunum sistemi muayenesi normal.
- Kan basıncı : 145/80 mmHg
- Kalp hızı : 82 bpm.



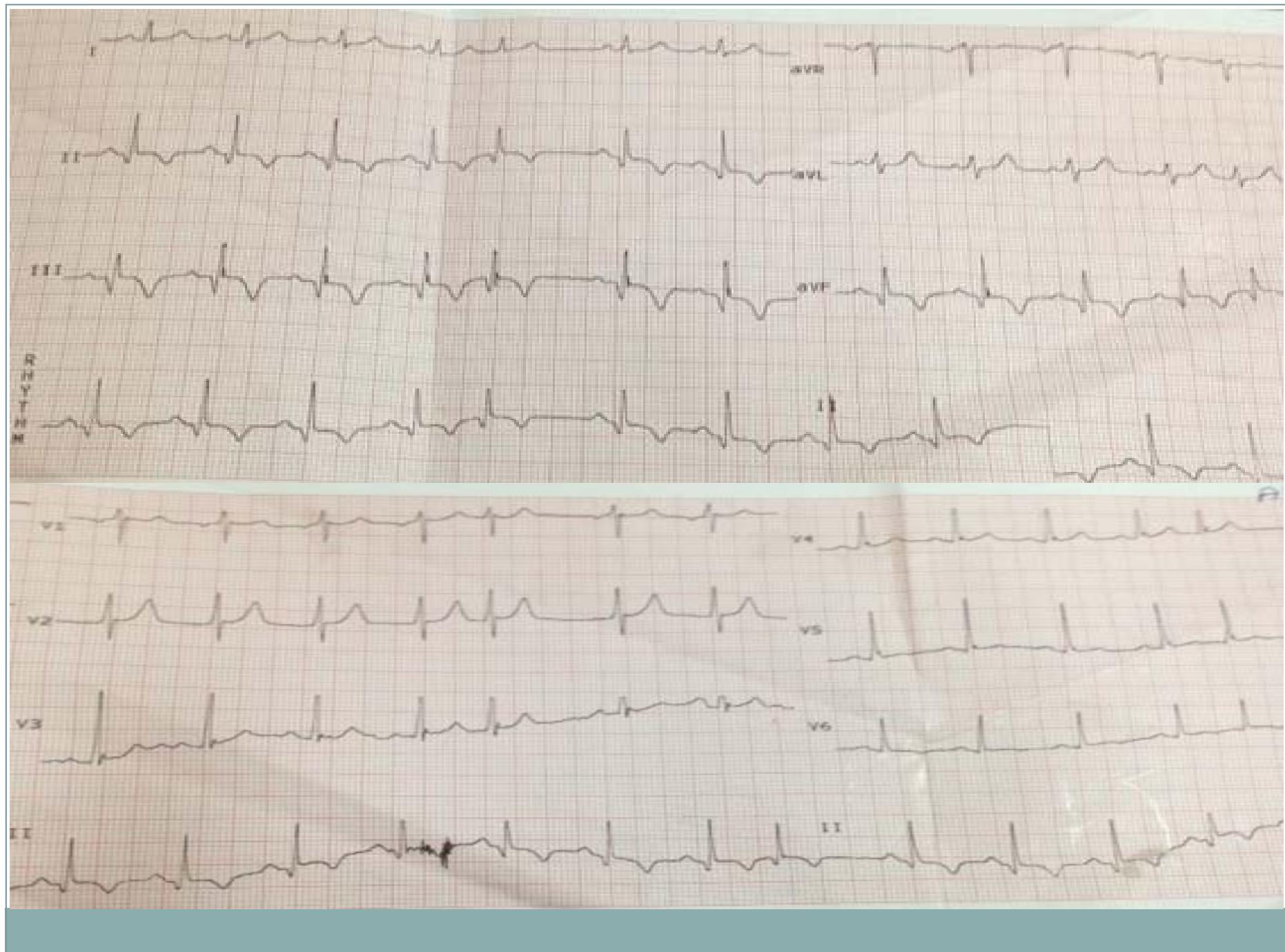

# Ekokardiyografi

---

- Sol ventriküler end- diyastolik çap: 56 mm
- Sol ventriküler end- sistolik çap: 37 mm
- Sol atrium: 38 mm
- Hafif mitral yetersizliği (color doppler)
- Inferior duvar hipokinetik
- EF: %45 (Simpson's rule)
- Sol ventrikül diyastolik disfonksiyonu

# Miyokard Perfüzyon sintigrafisi

---



- İnfarct duvarda peri-infarkt iskemi

# Laboratuvar sonuçları

- HGB: 13,4 g/l,
- HCT: % 38.8,
- PLT: 135000/ $\mu$ l,
- WBC: 3500/ $\mu$ l
- Açılk kan glukozu: 94 mg/dl,
- UREA: 23 mg/dl, Creatinin: 0.79 mg/dl
- ALT:27 U/L, AST:21 U/L,
- CK: 87 U/L, CKMB:20 U/L, Troponin I: 0.005 ng/ml
- T-Chol: 123 mg/dl, LDL-C: 41 mg/dl, HDL-C: 52 mg/dl,  
TRİG: 148 mg/dl

# Medikasyon

---

- ASA 150 mg
- metoprolol 50 mg
- statin 40 mg









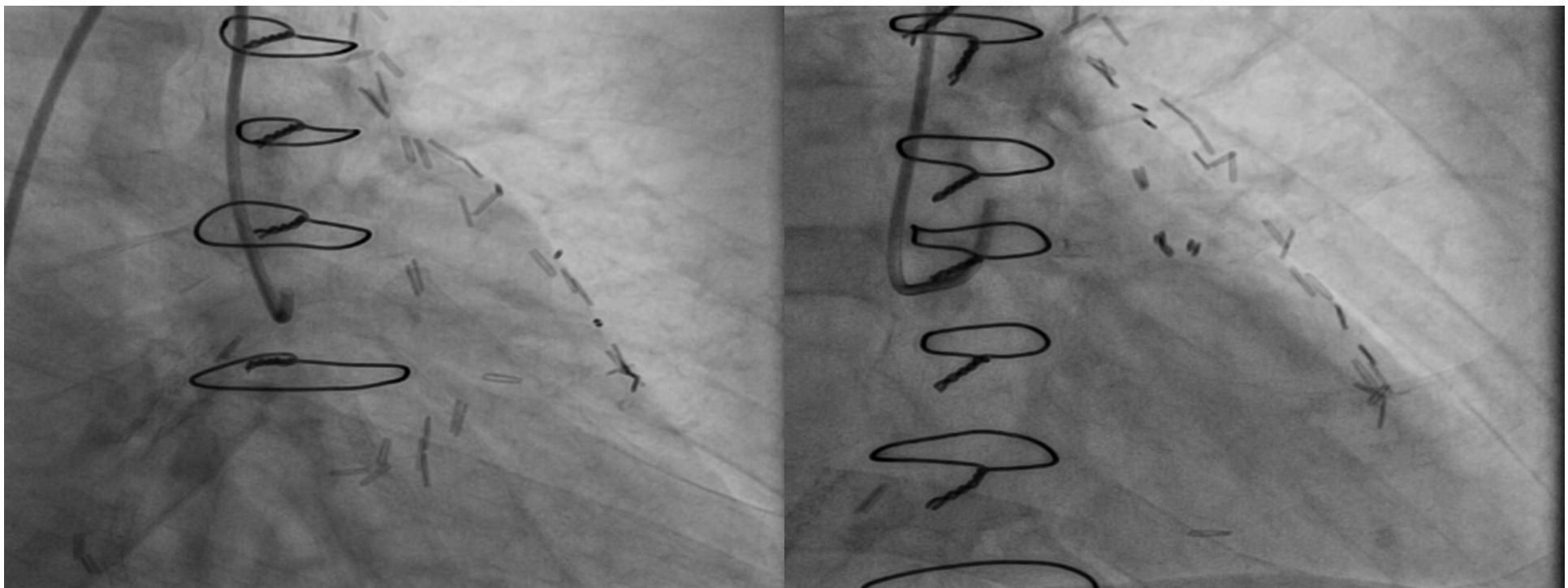

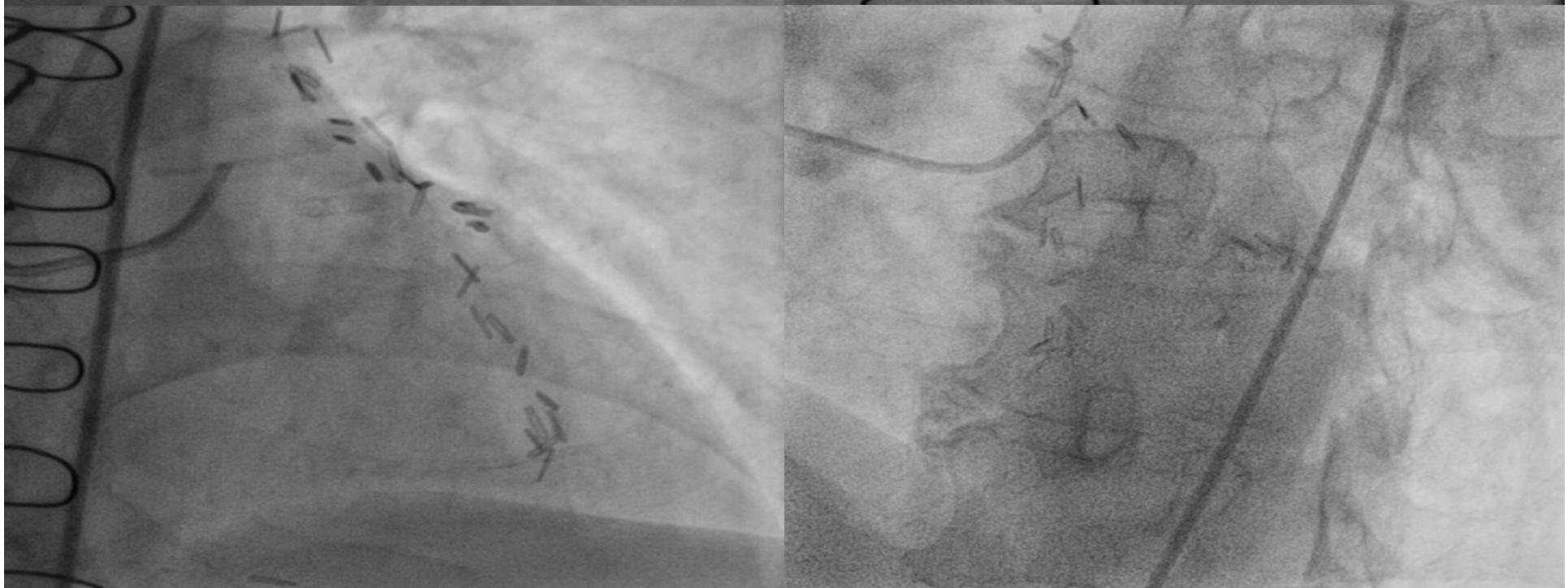

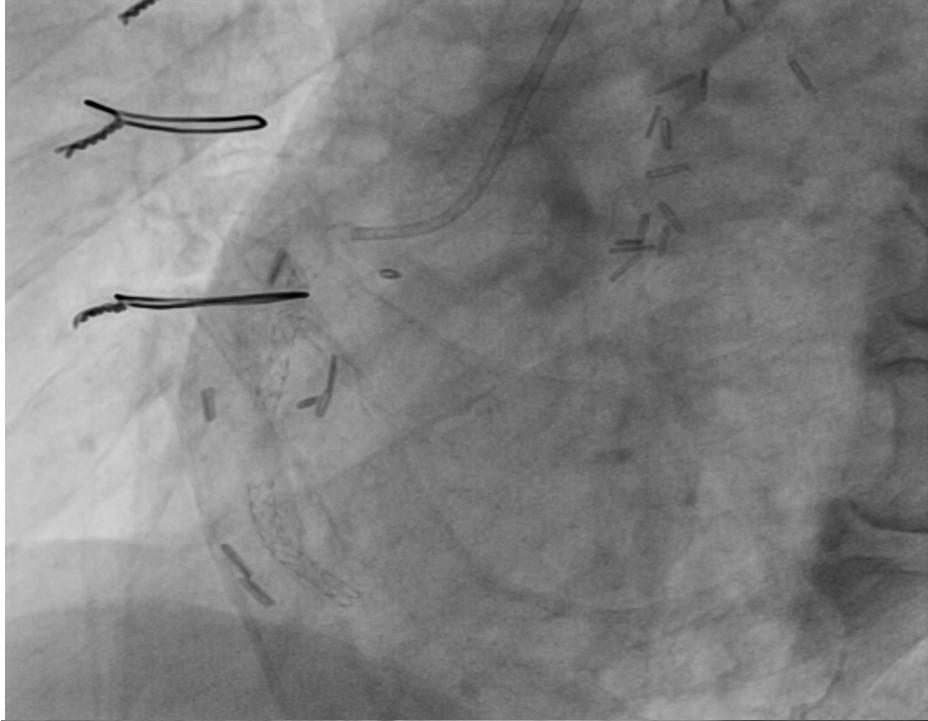

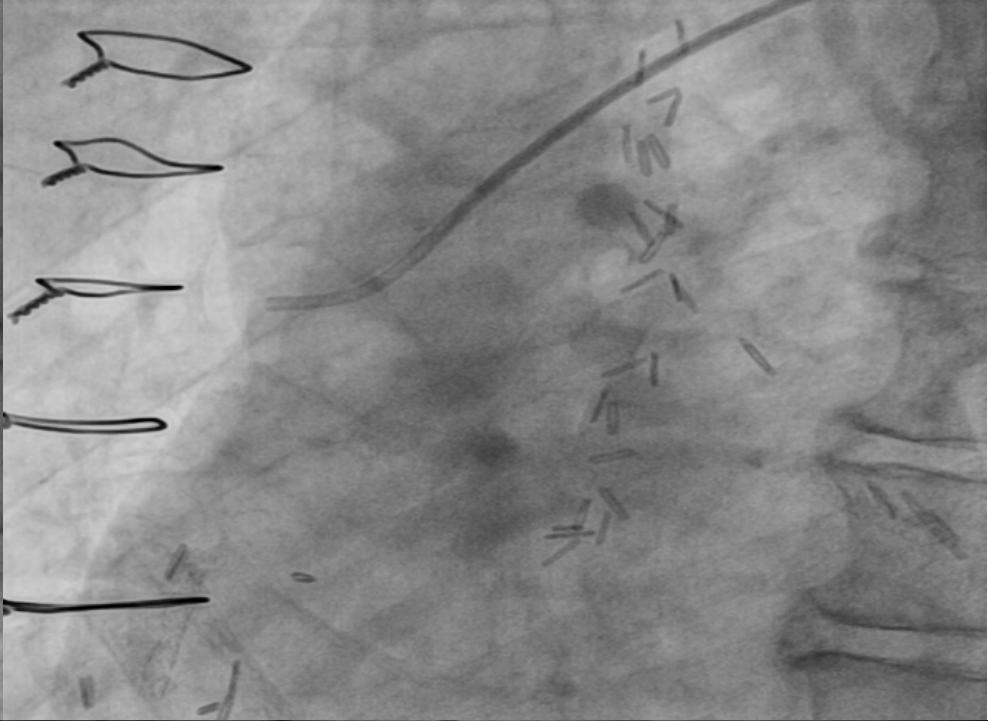

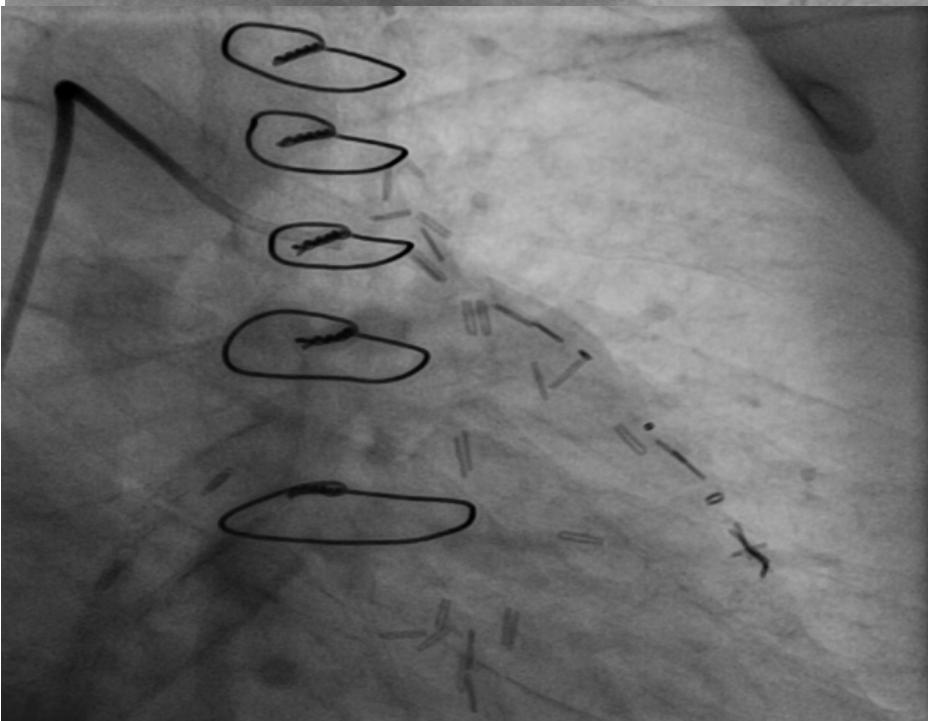

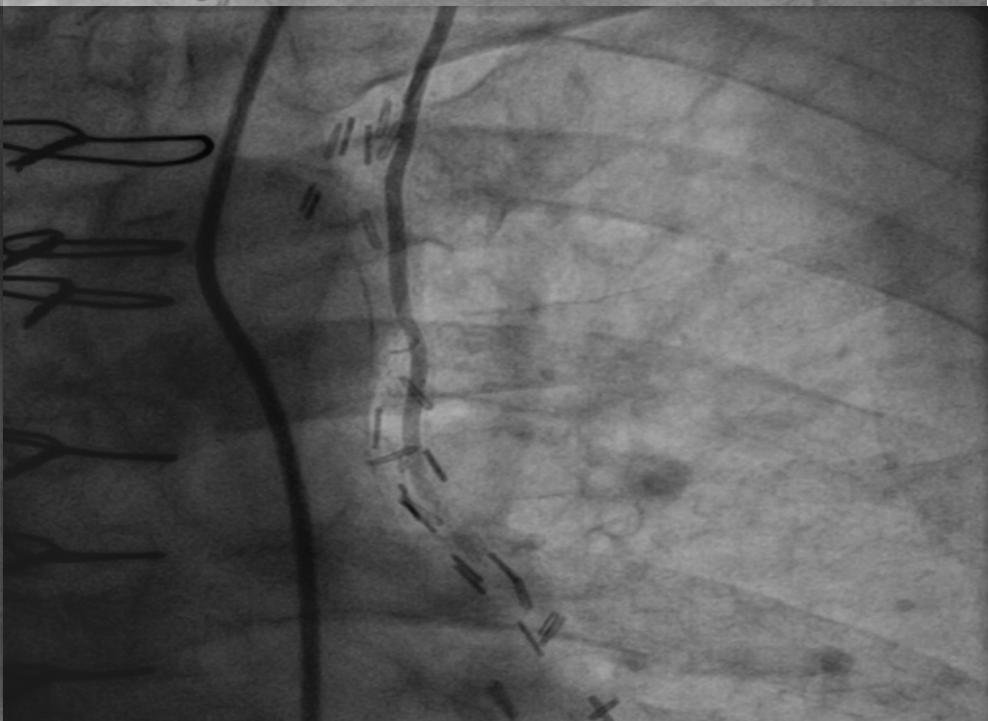

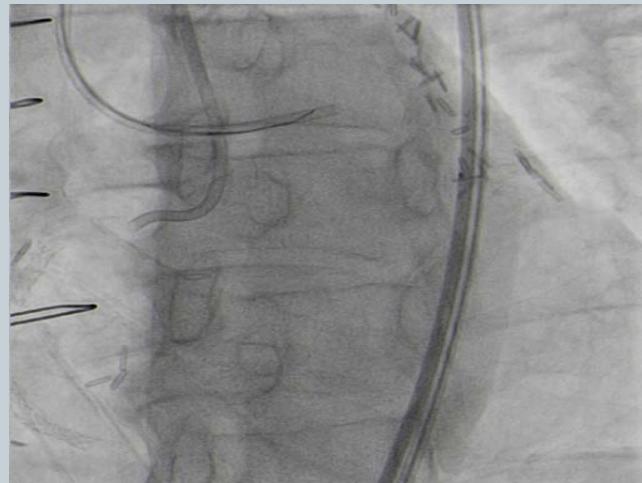

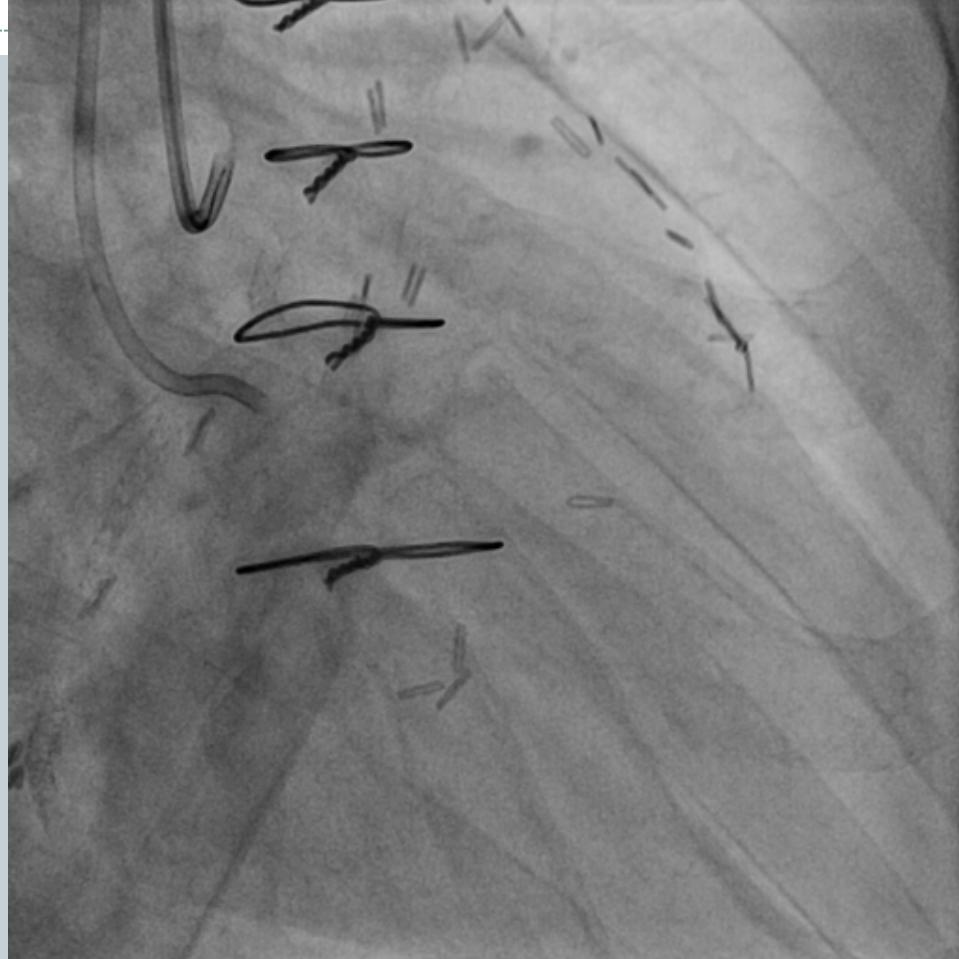

GUZ\*TURABI  
M  
ID: 11825140642  
Acc: A201203060922394

06.03.2012  
Ser: 2  
Img: 2  
Frame: 40

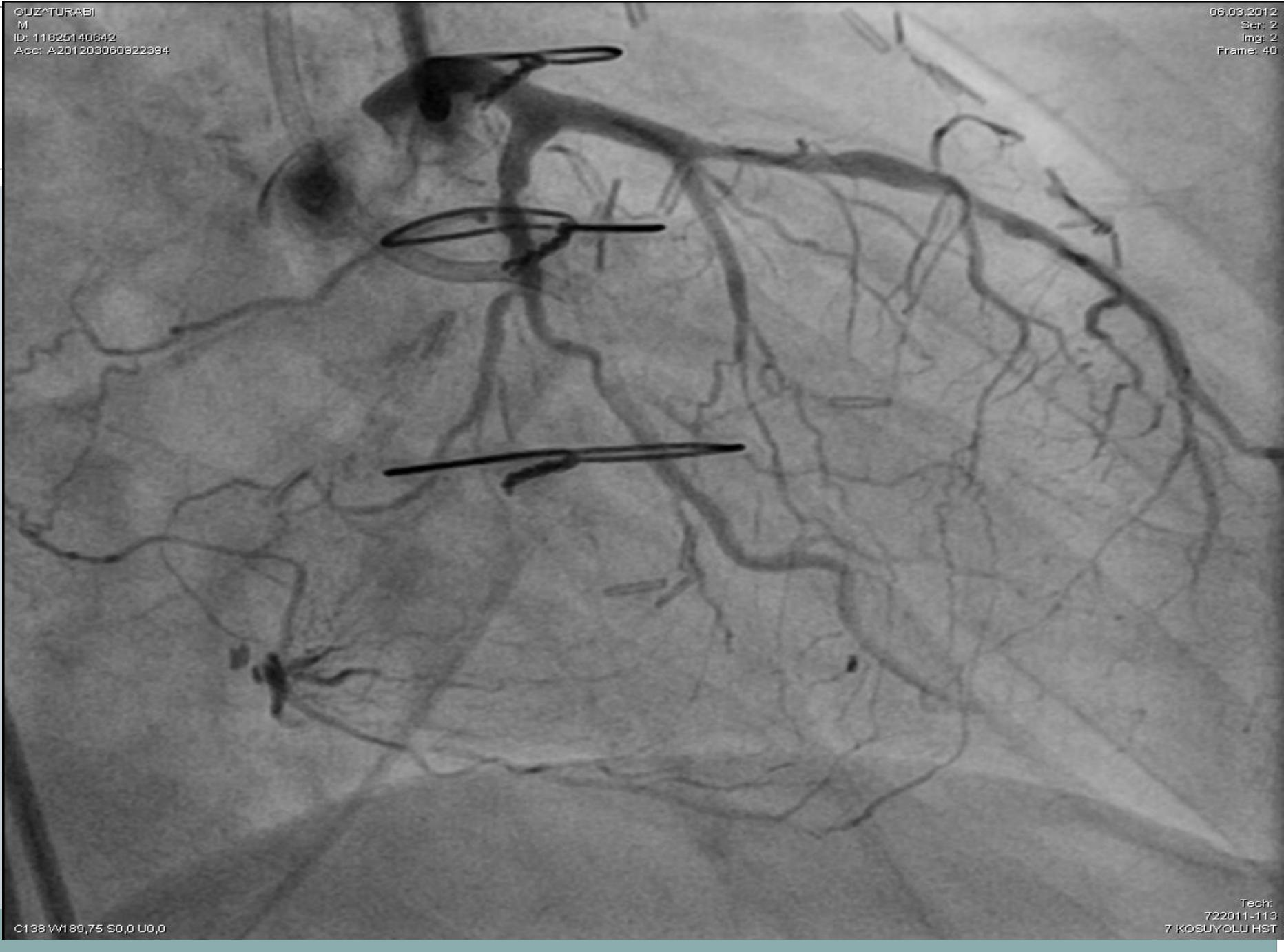

Tech:  
722011-113  
7 KOSUYOLU HST

C138VV189,75 S0,0 U0,0

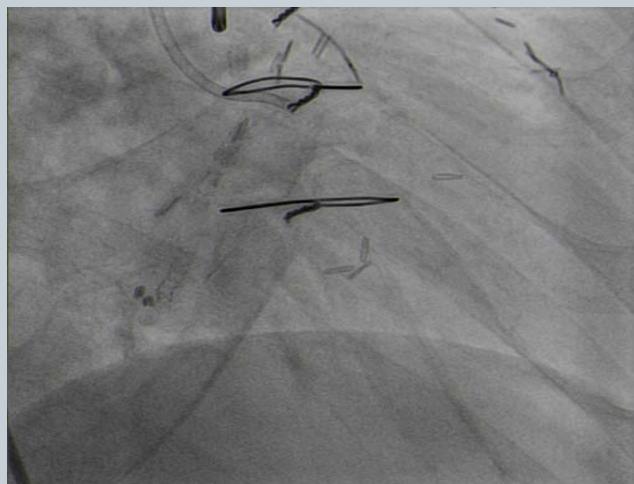

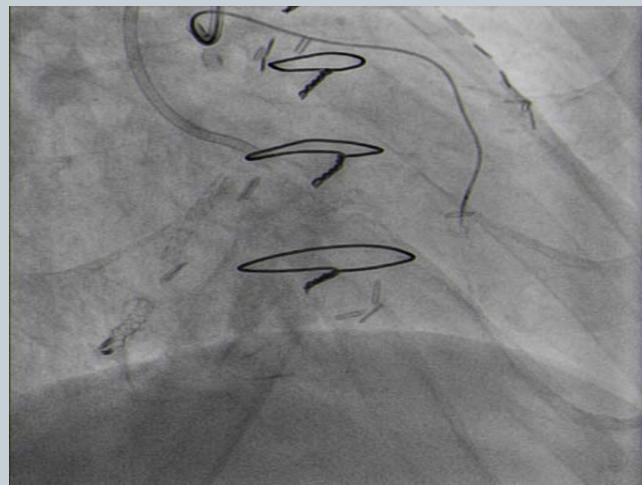

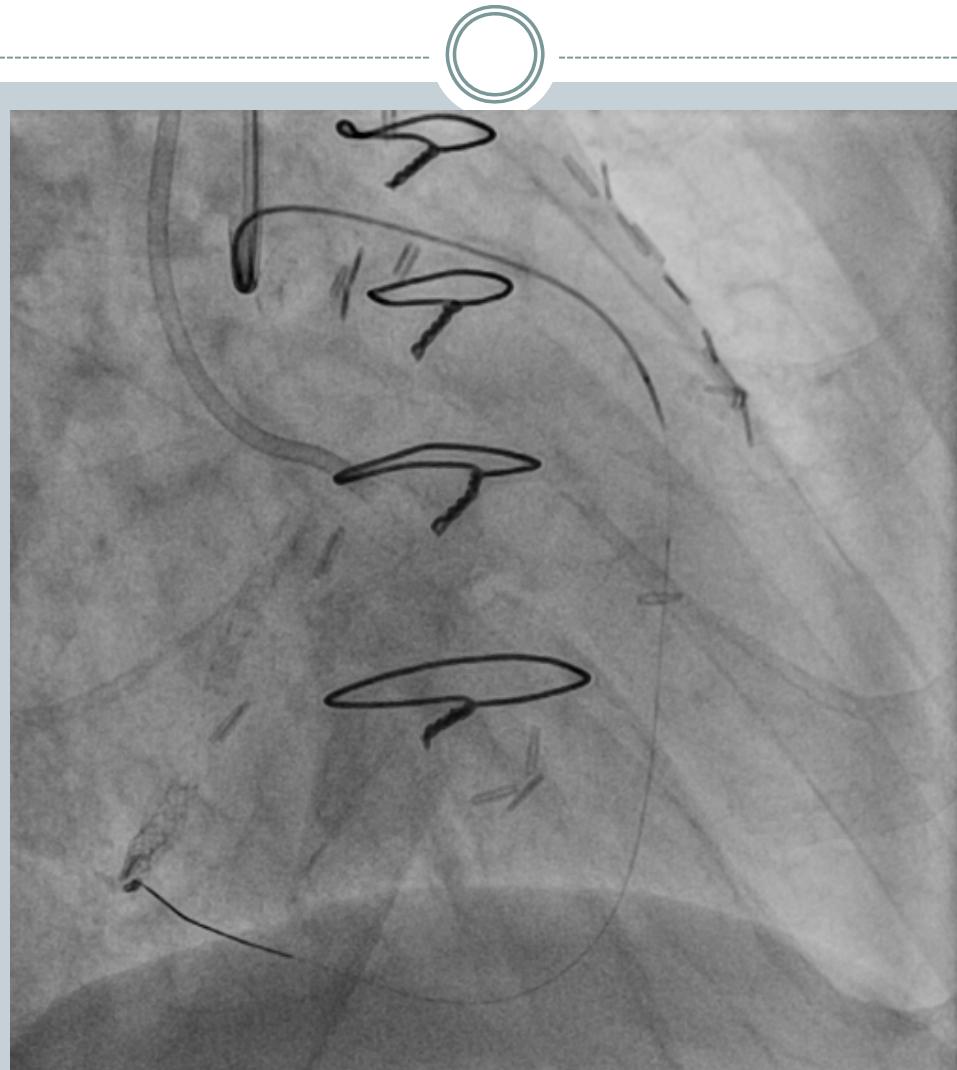

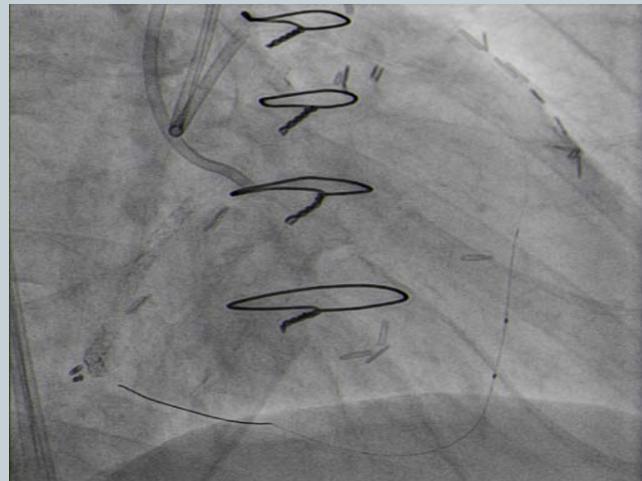

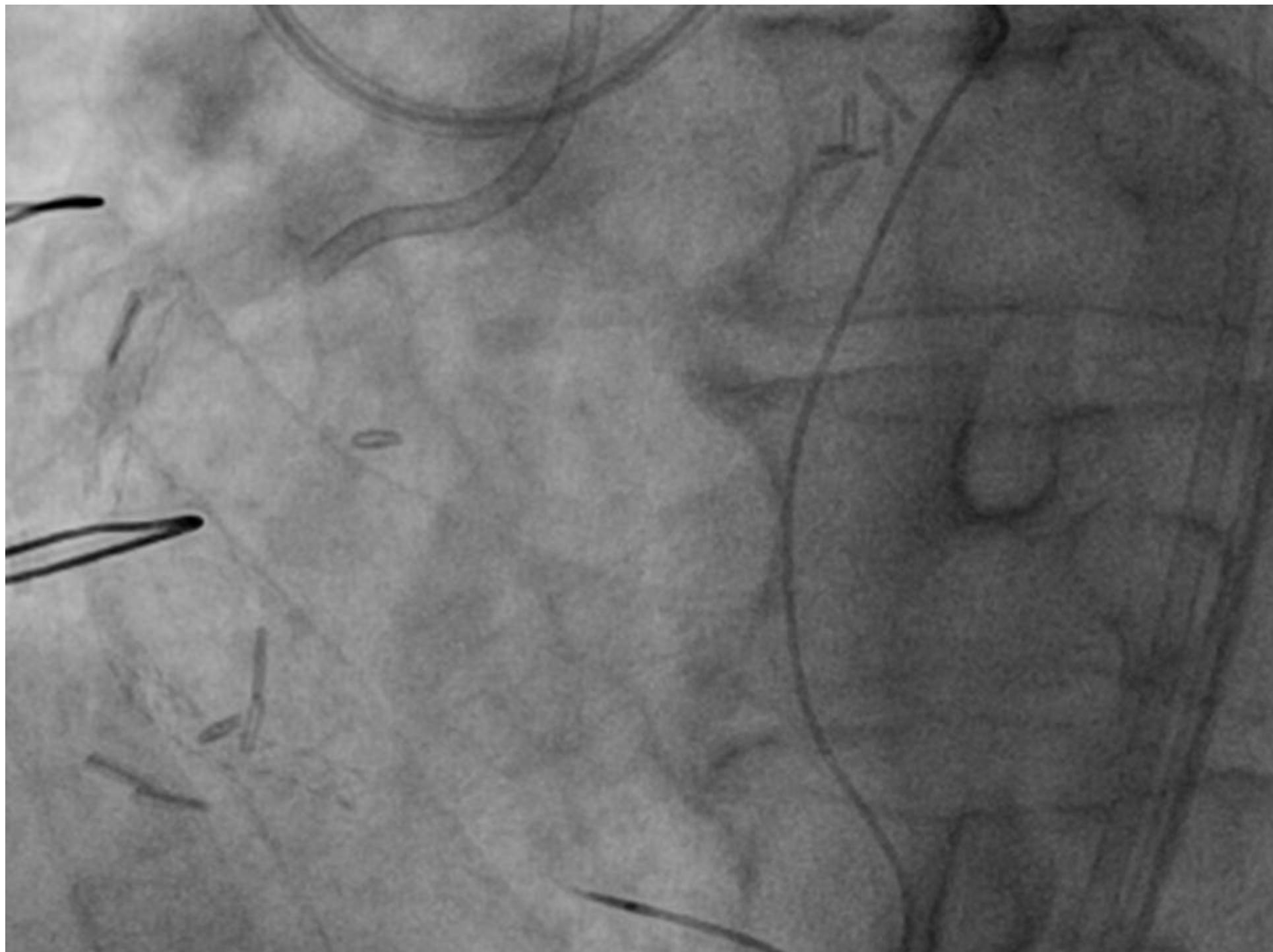

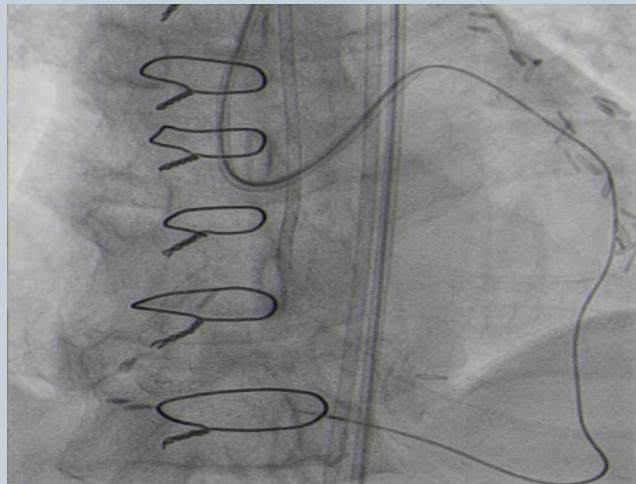

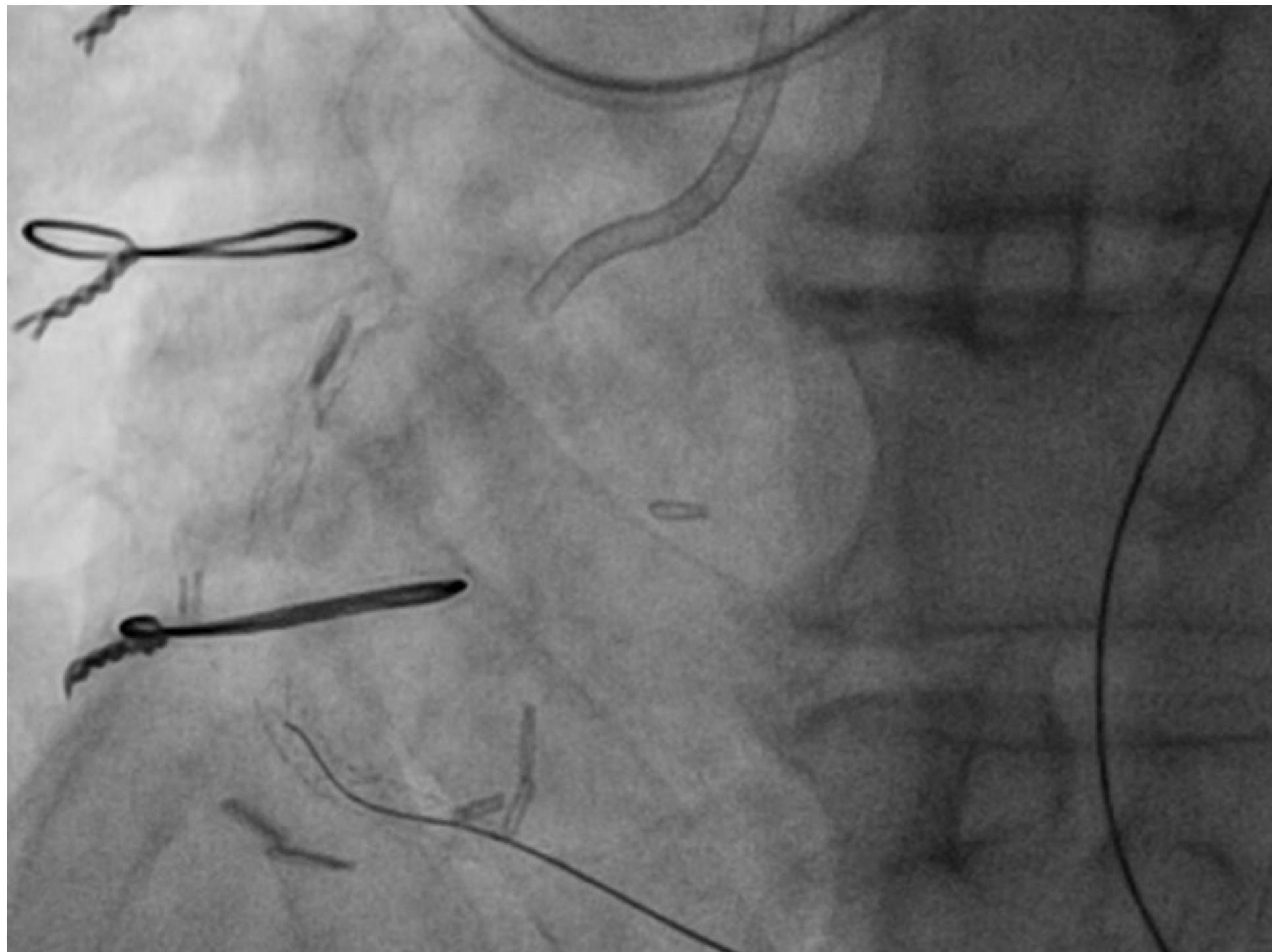

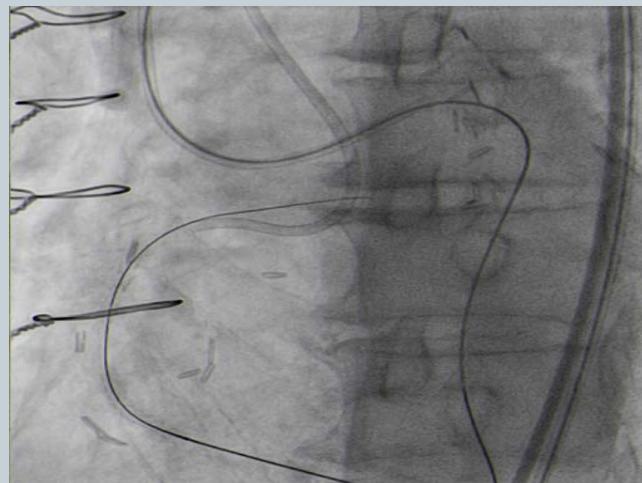

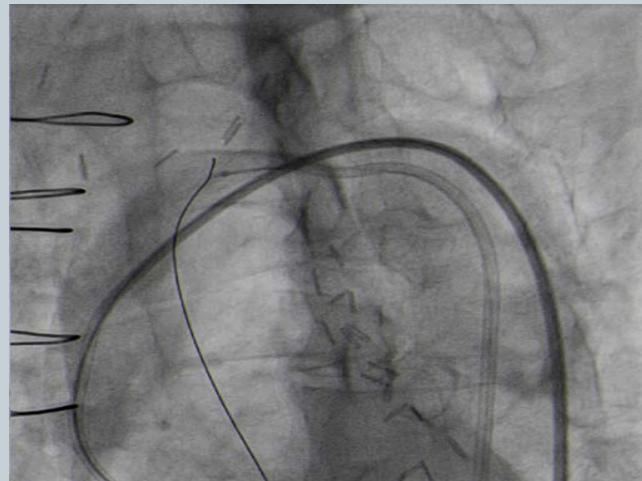

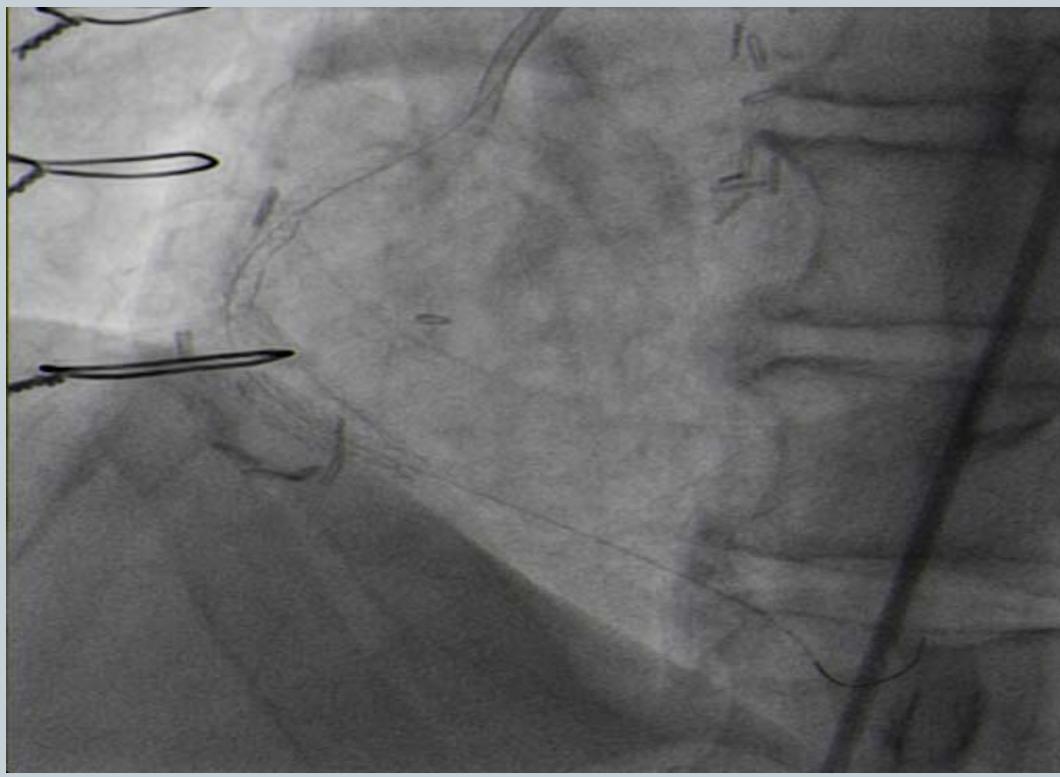

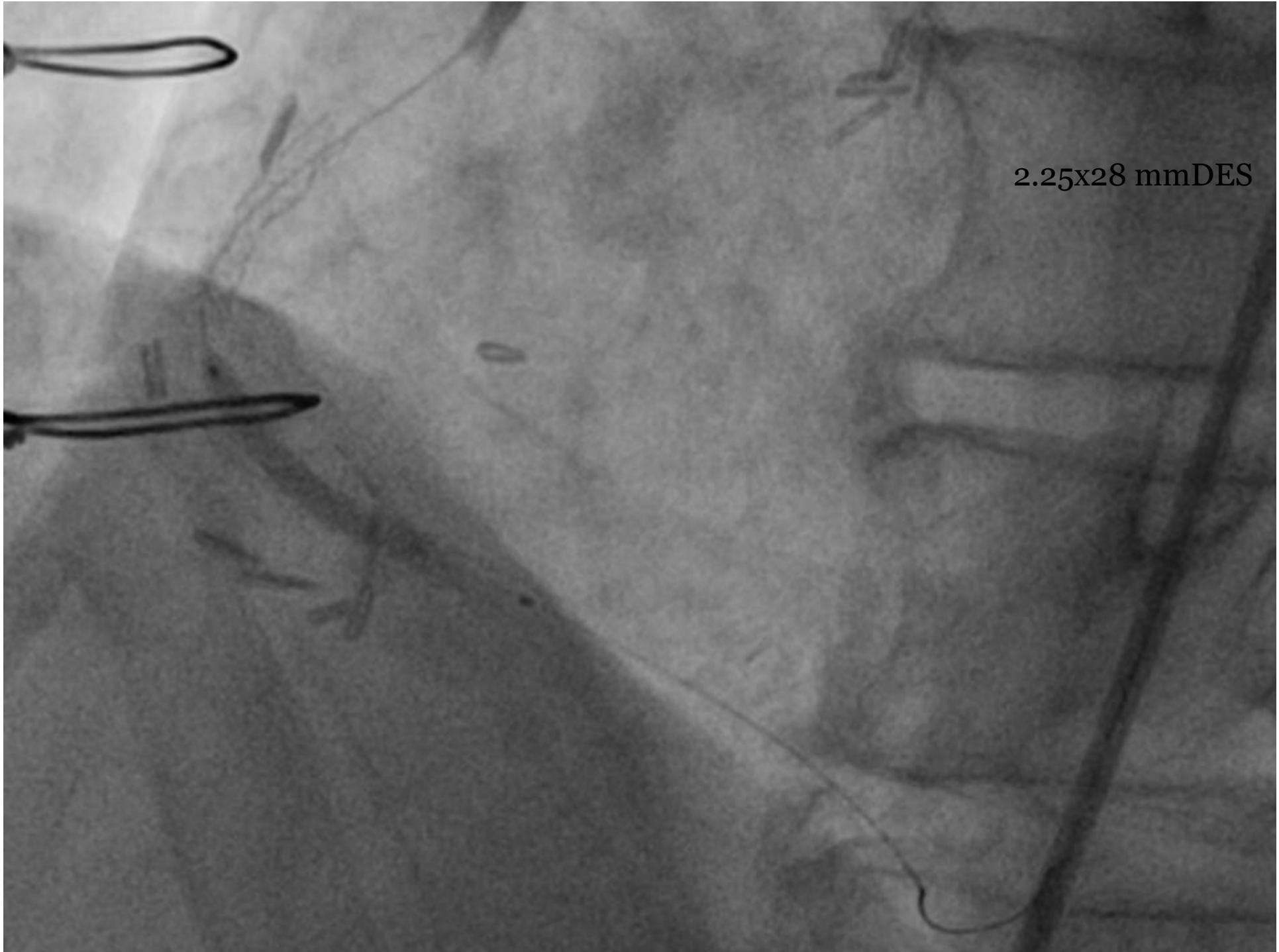

2.25x28 mmDES

This angiogram shows a coronary artery with a stent deployed. The stent is labeled as 2.25x28 mmDES. The vessel appears to be the left anterior descending (LAD) artery.



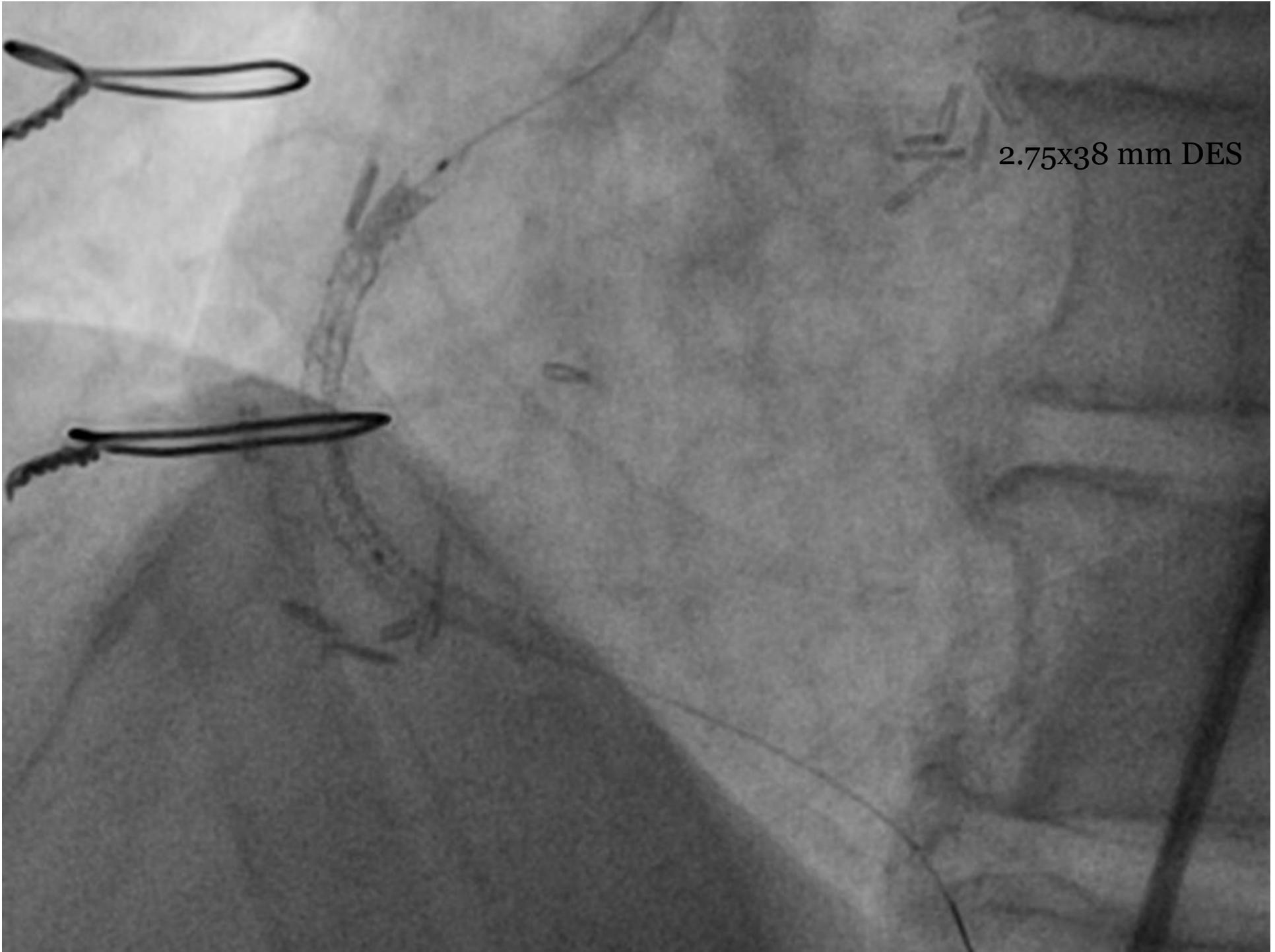

2.75x38 mm DES





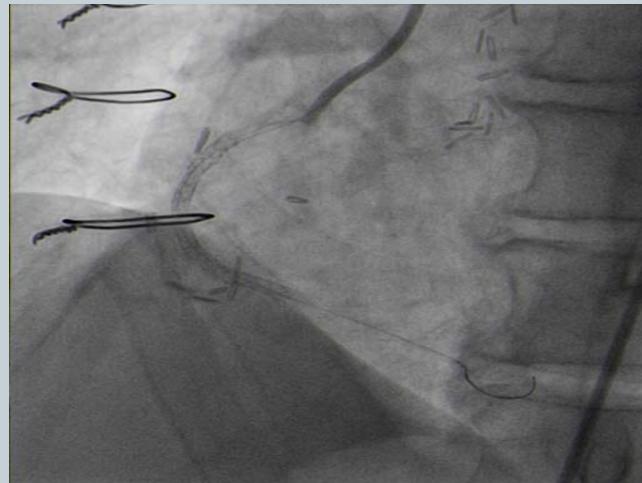

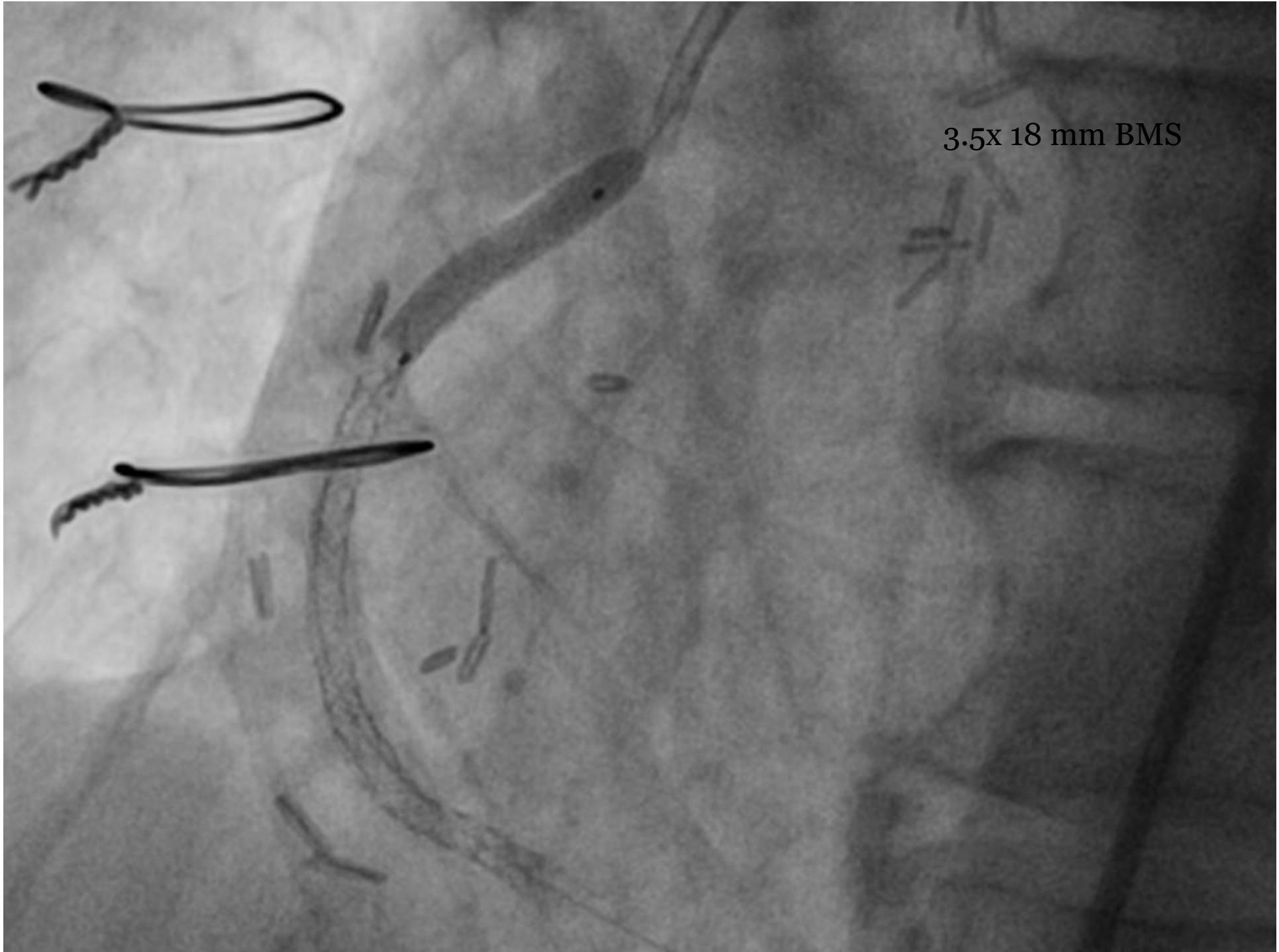

3.5x 18 mm BMS

