Uzm. Dr. Osman CENGİZ

- *55 yaşında erkek
- *2 ay önce anterior MI: LAD stent
- *Risk faktörleri: Sigara, HT ve Aile öyküsü
- *EKO:EF 30-35
- *Laboratuvar bulgular:Kreatin 0.9, Glukoz 110, Trombosit 360, Hb 12.4

Şikayeti efor Anjinası

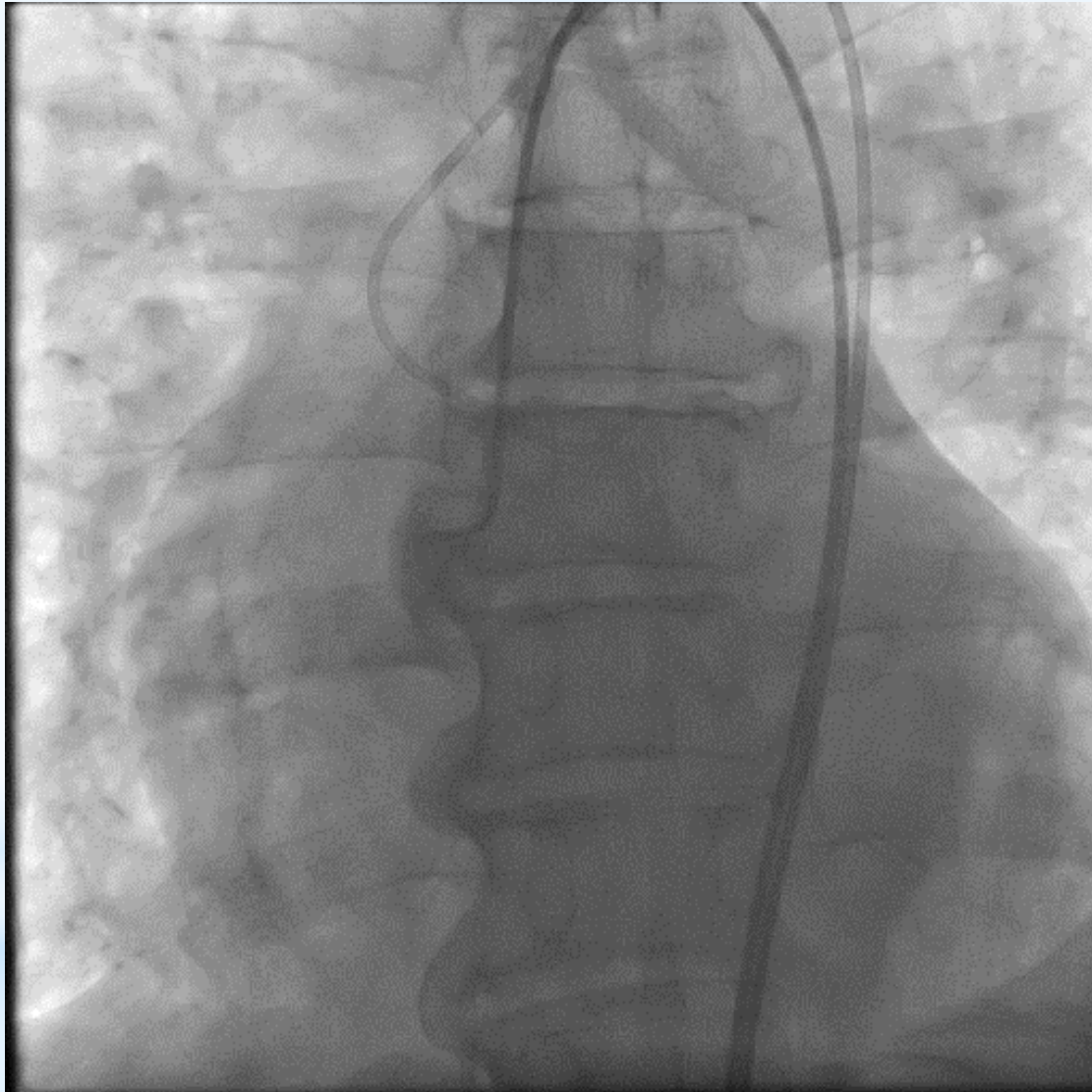

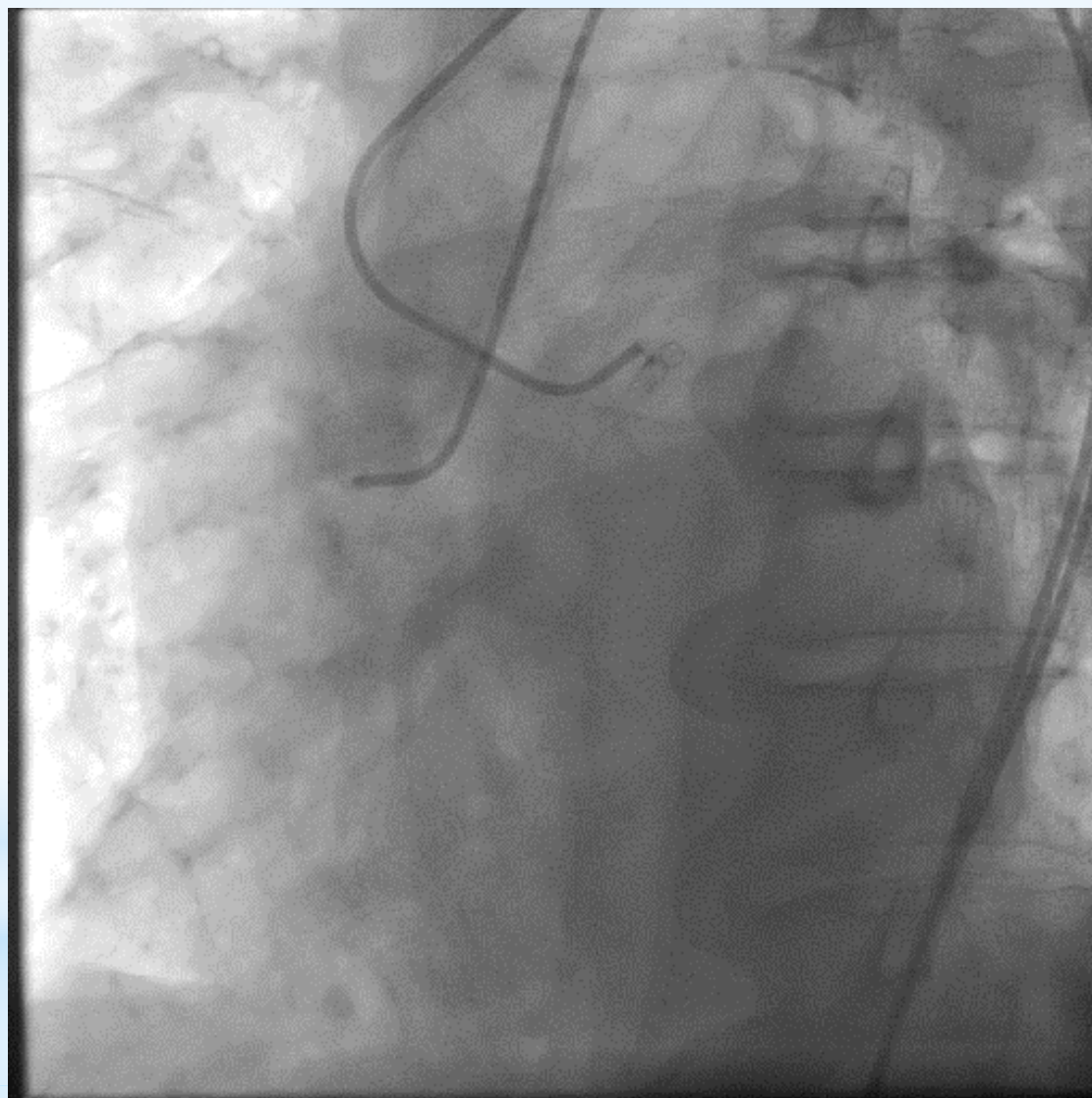

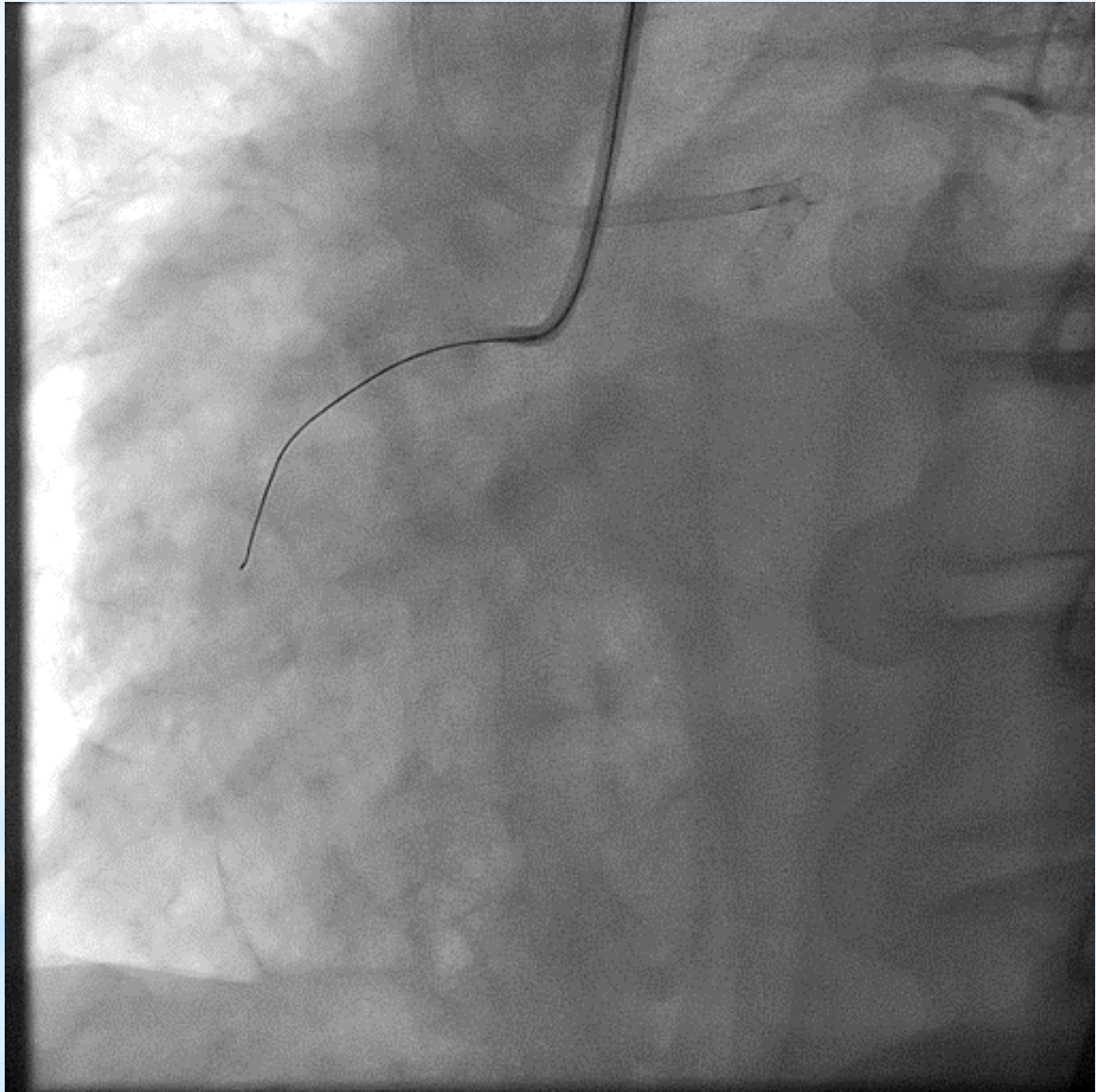

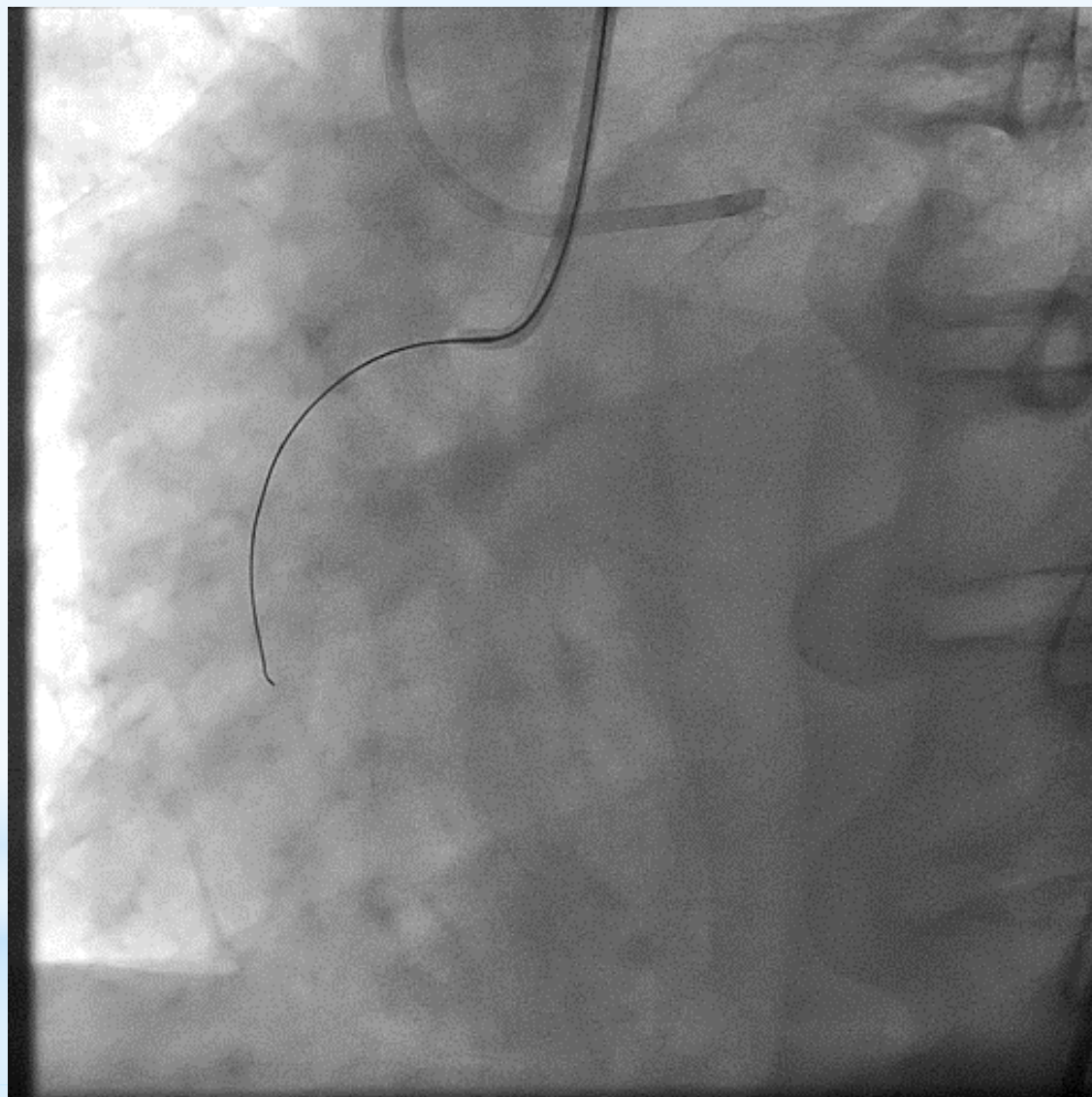

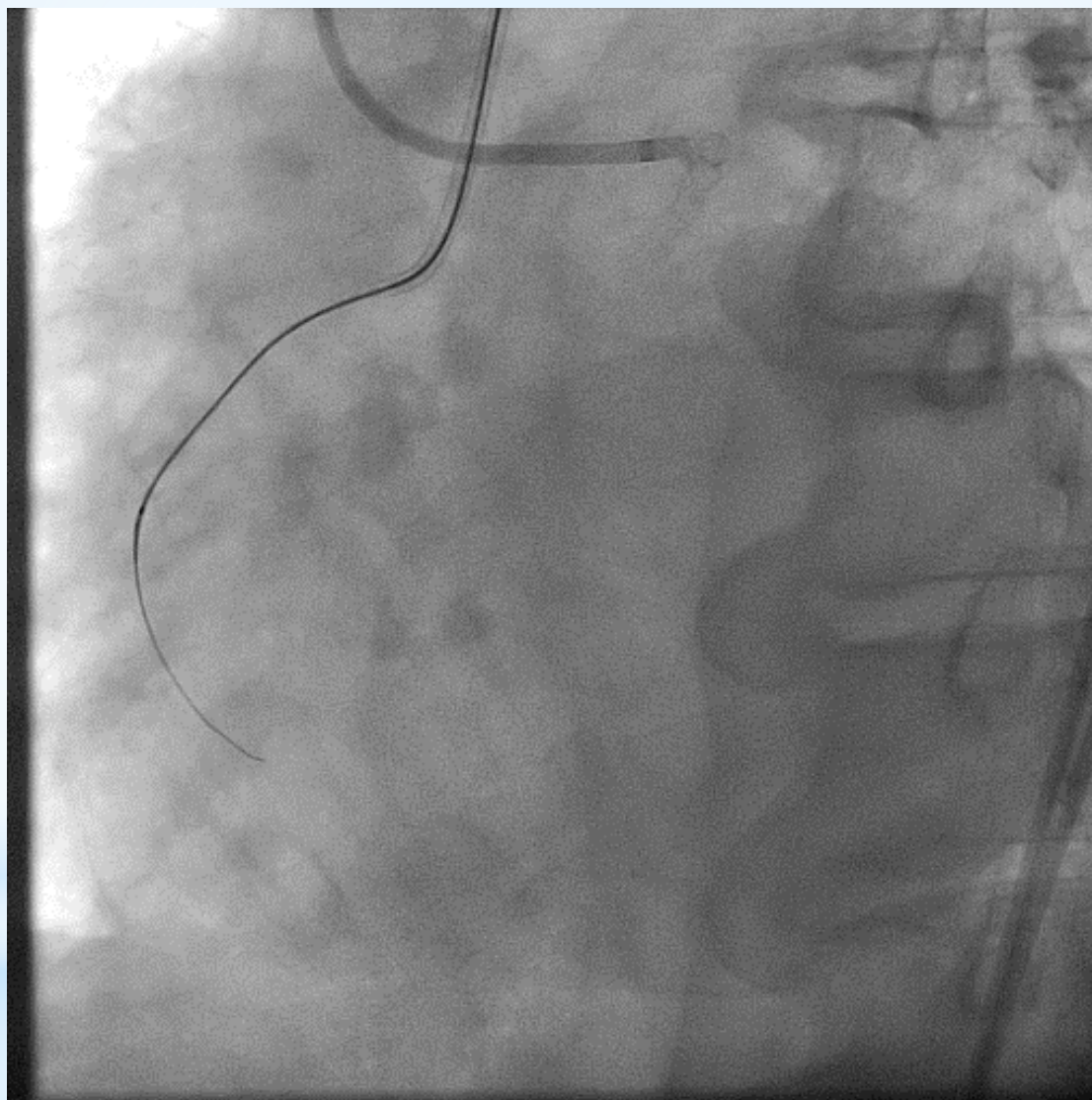

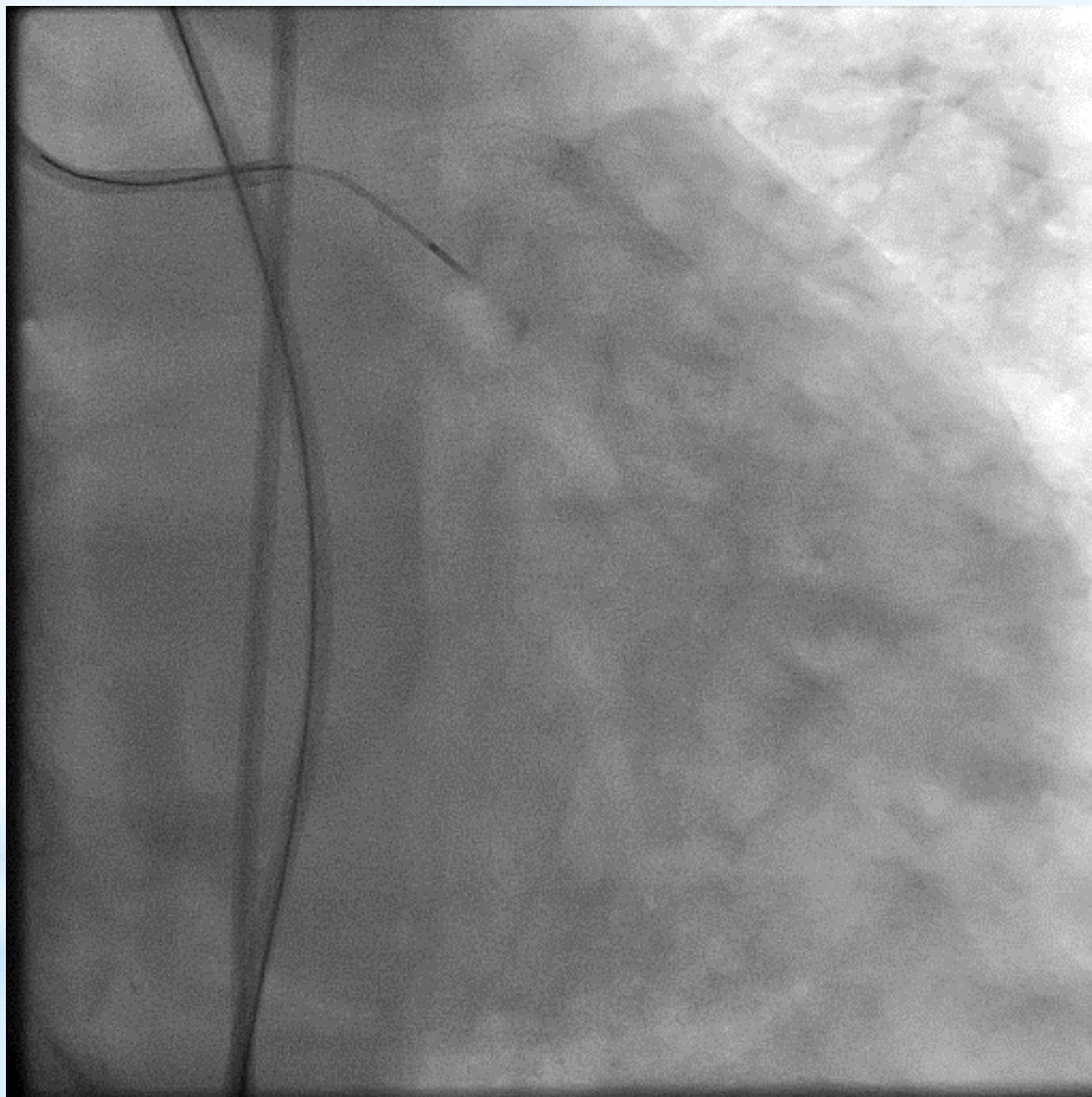

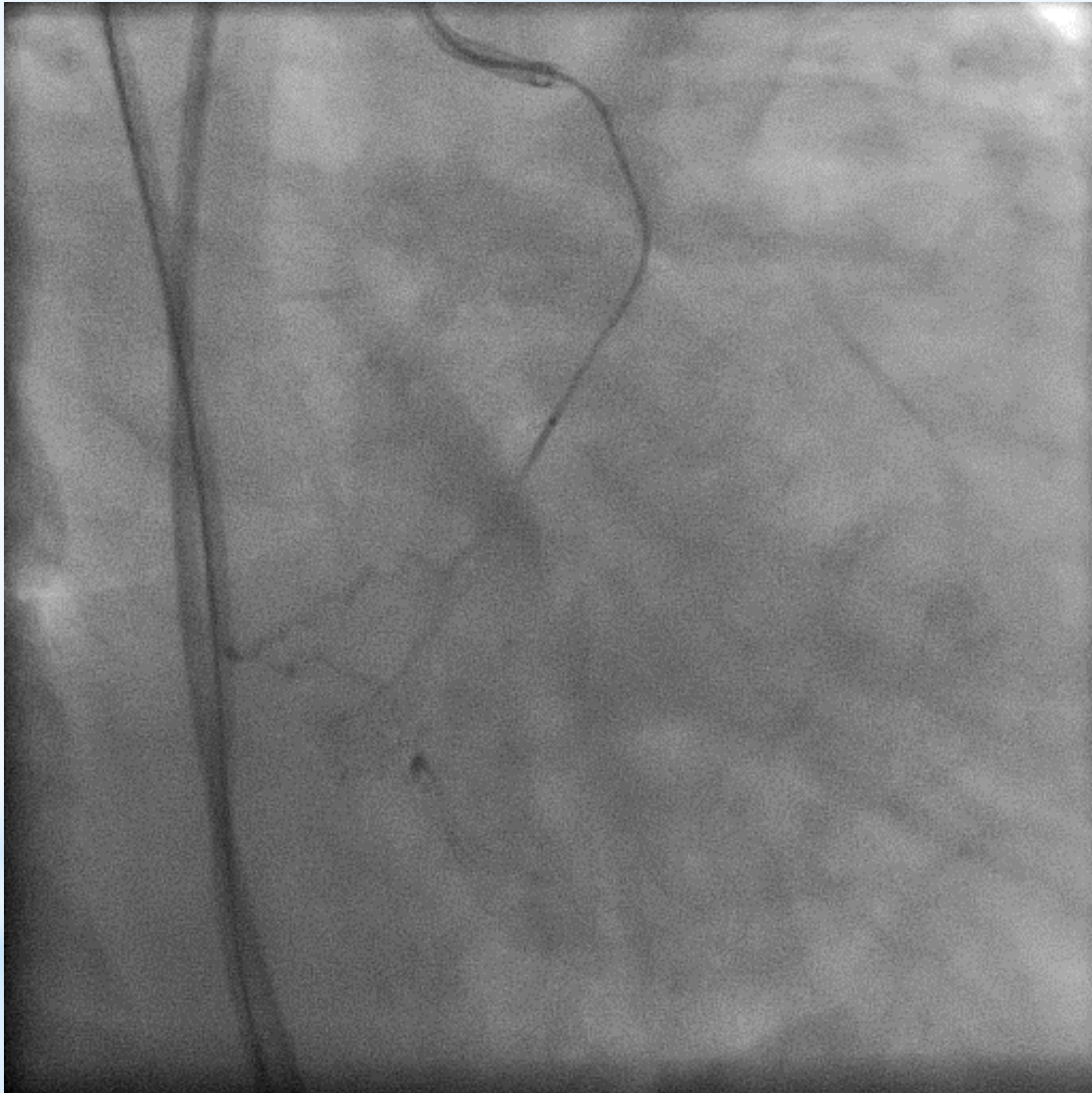

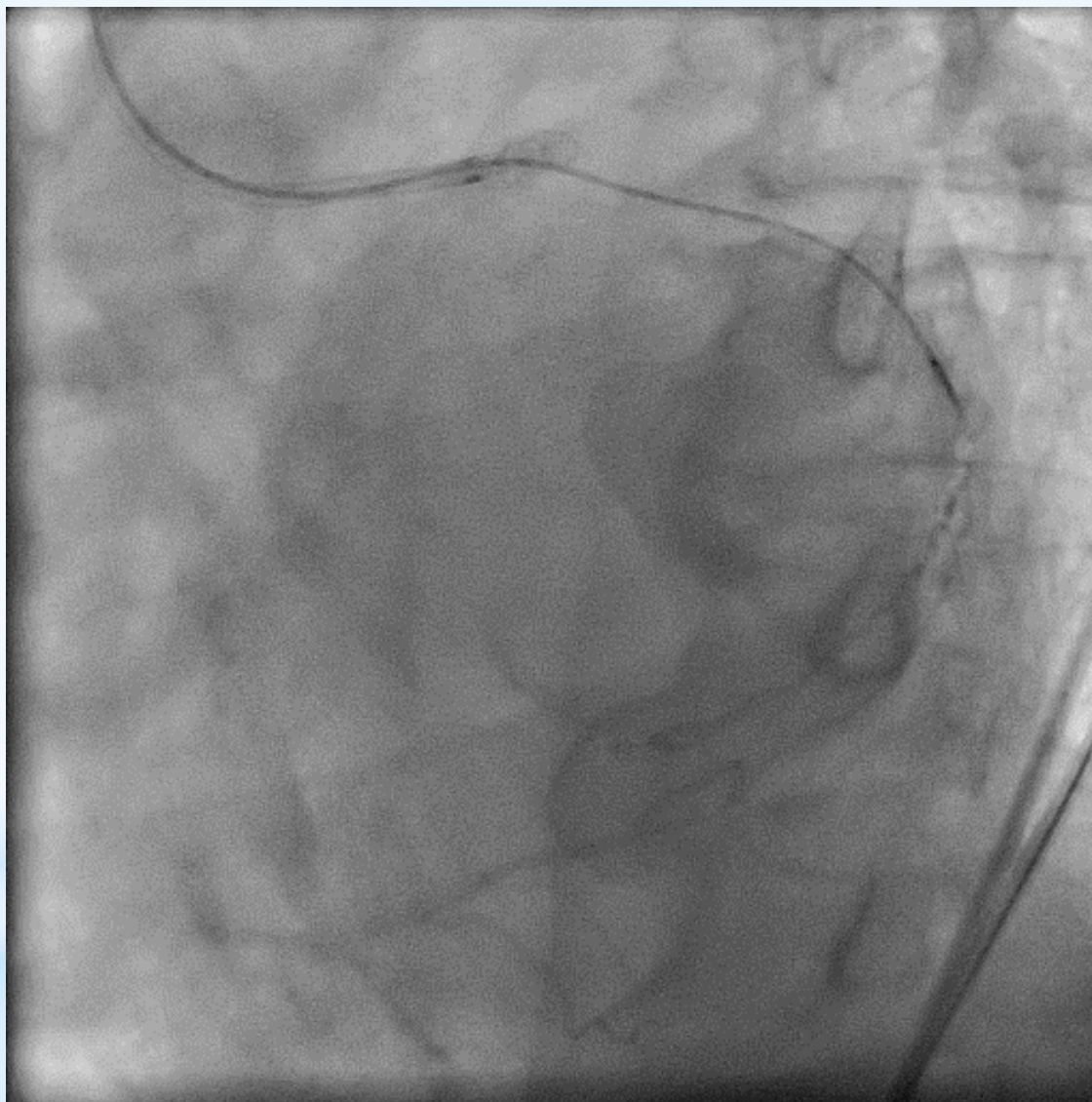

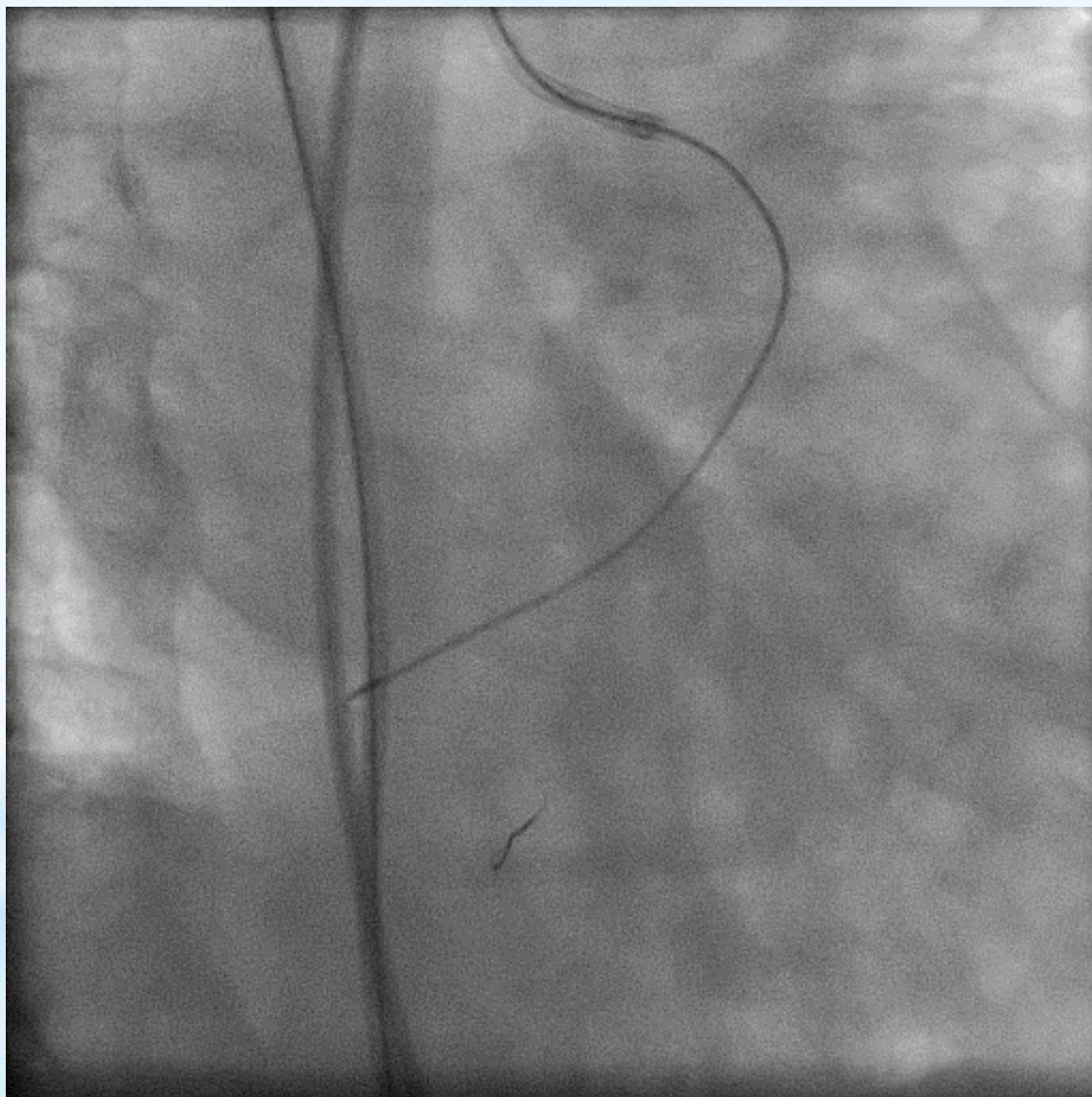

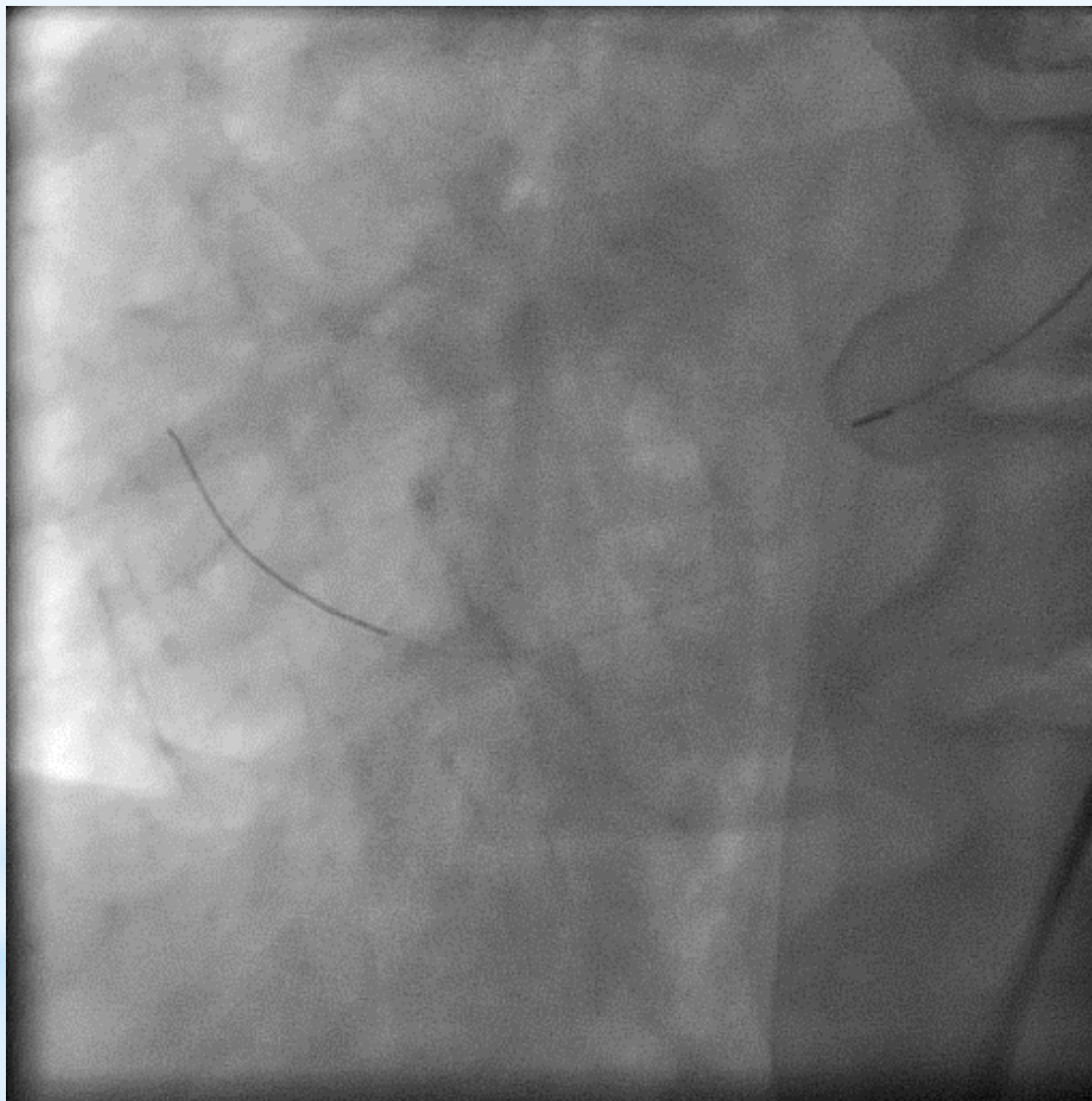

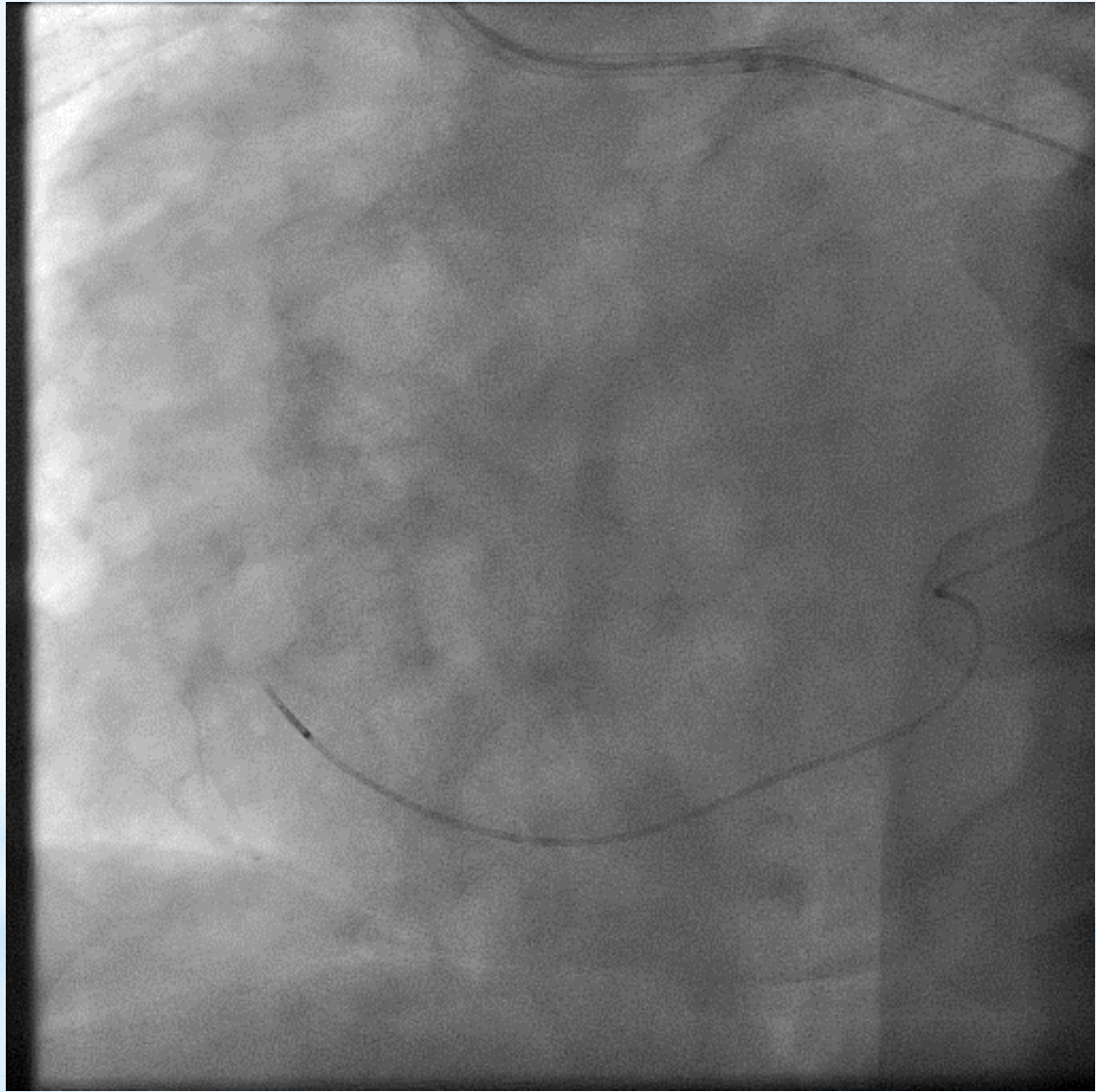

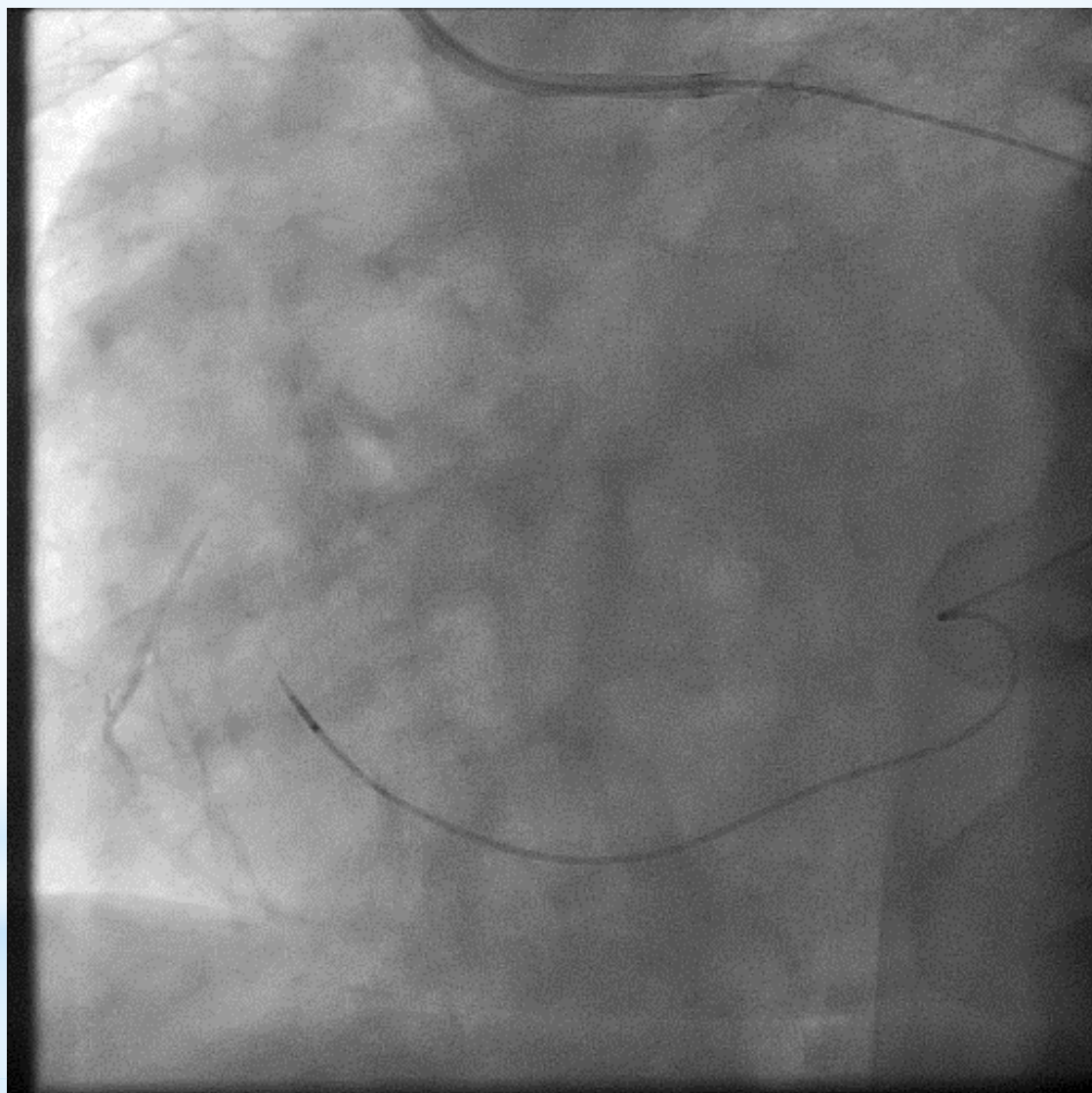

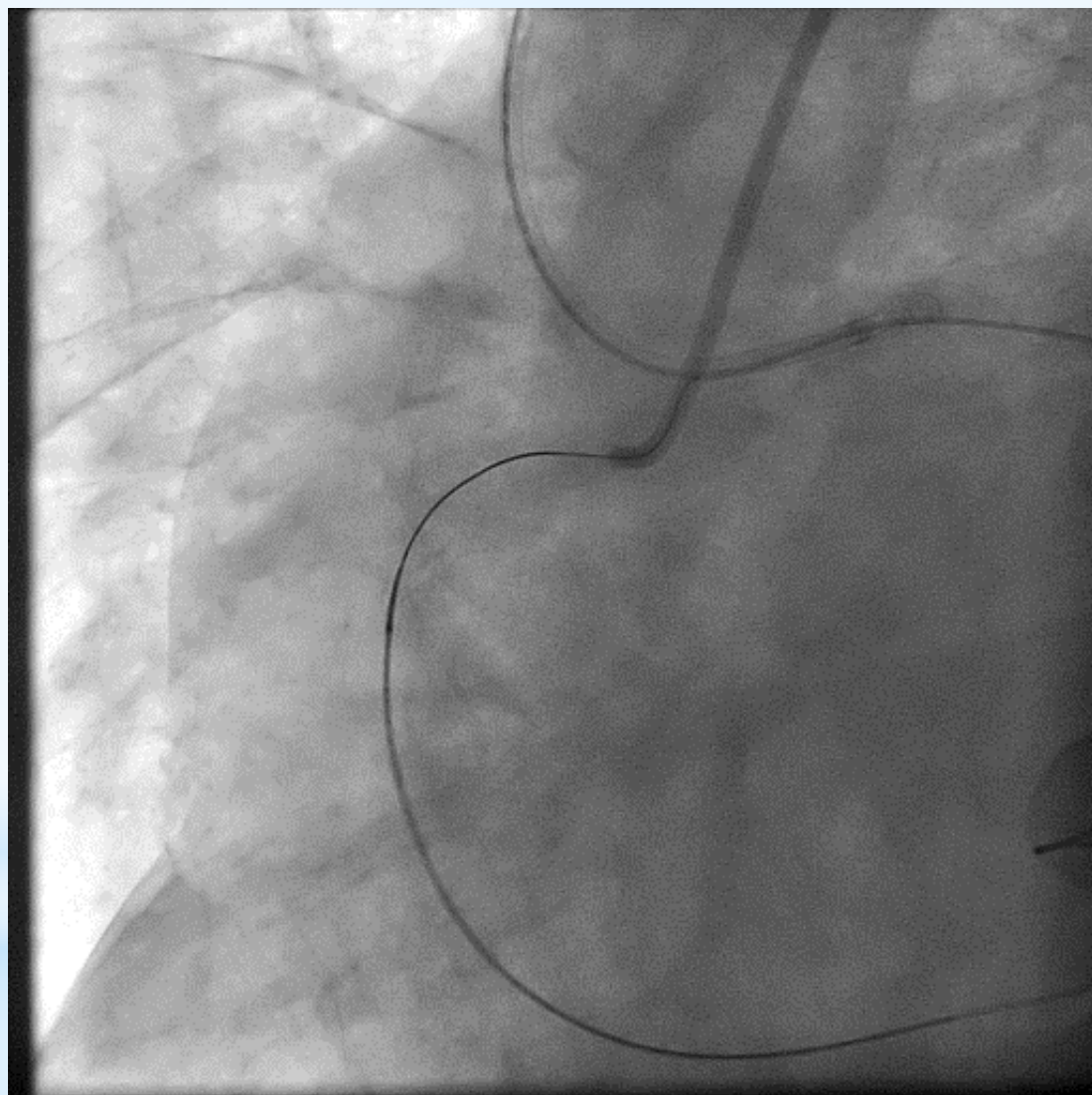

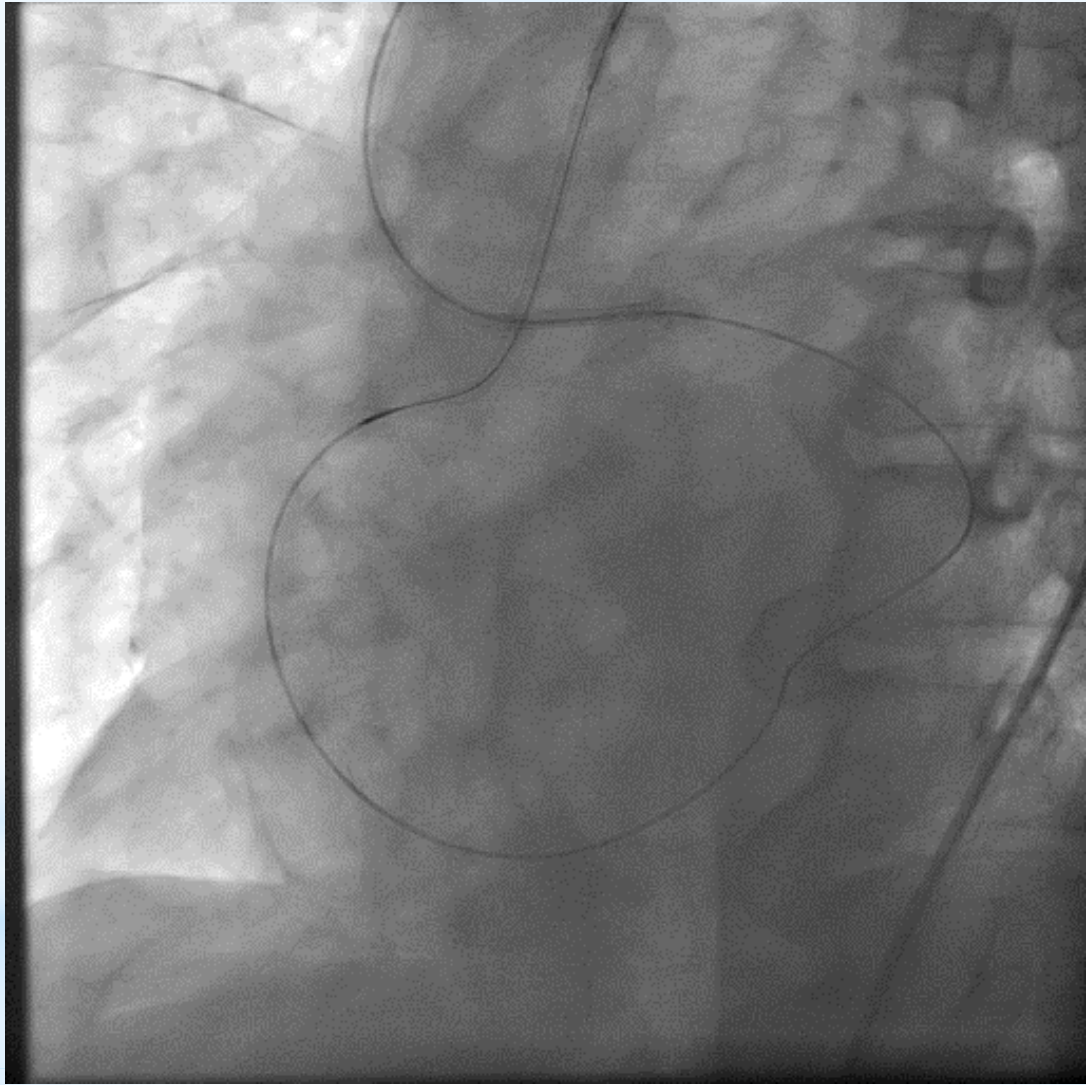

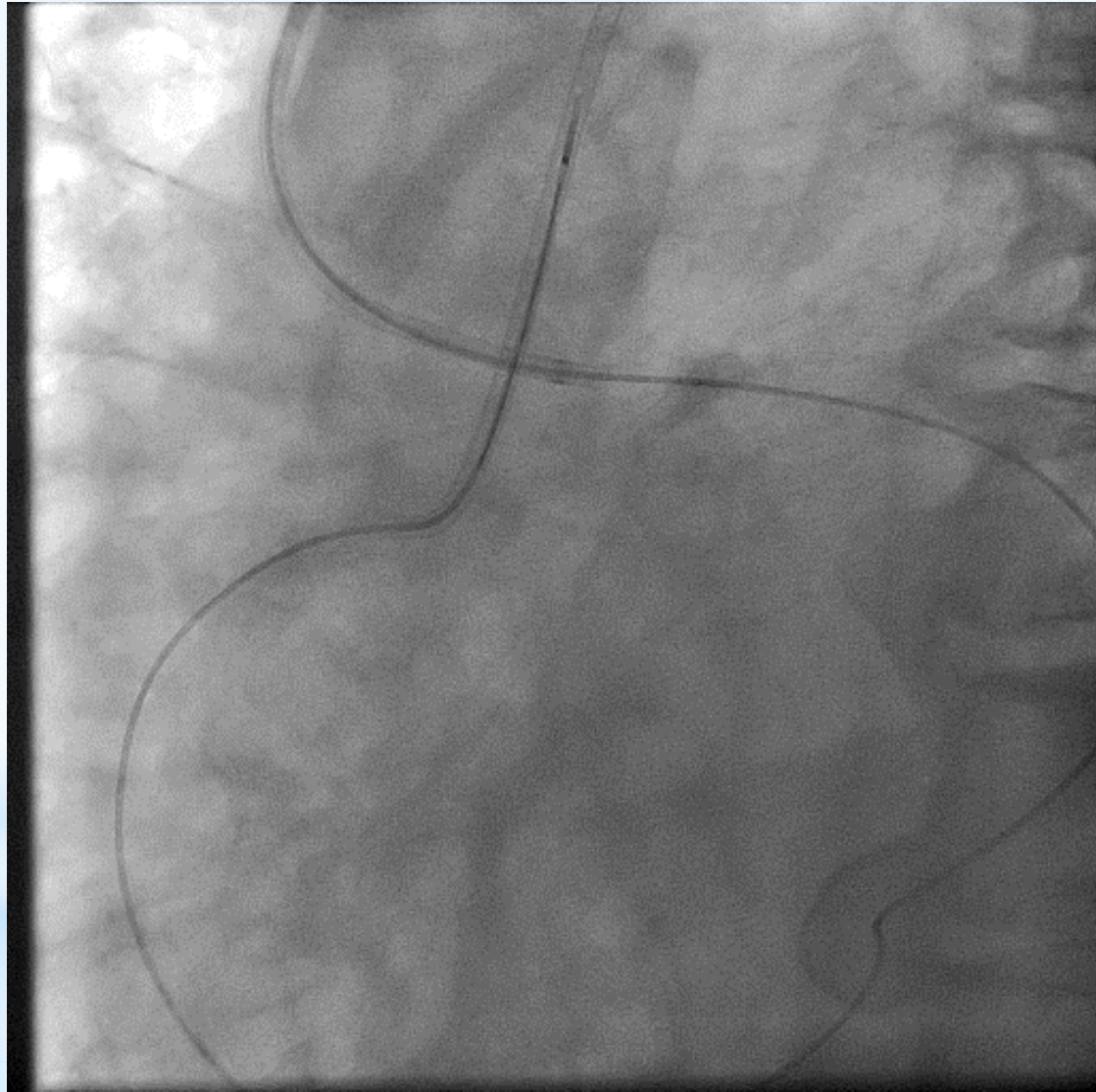

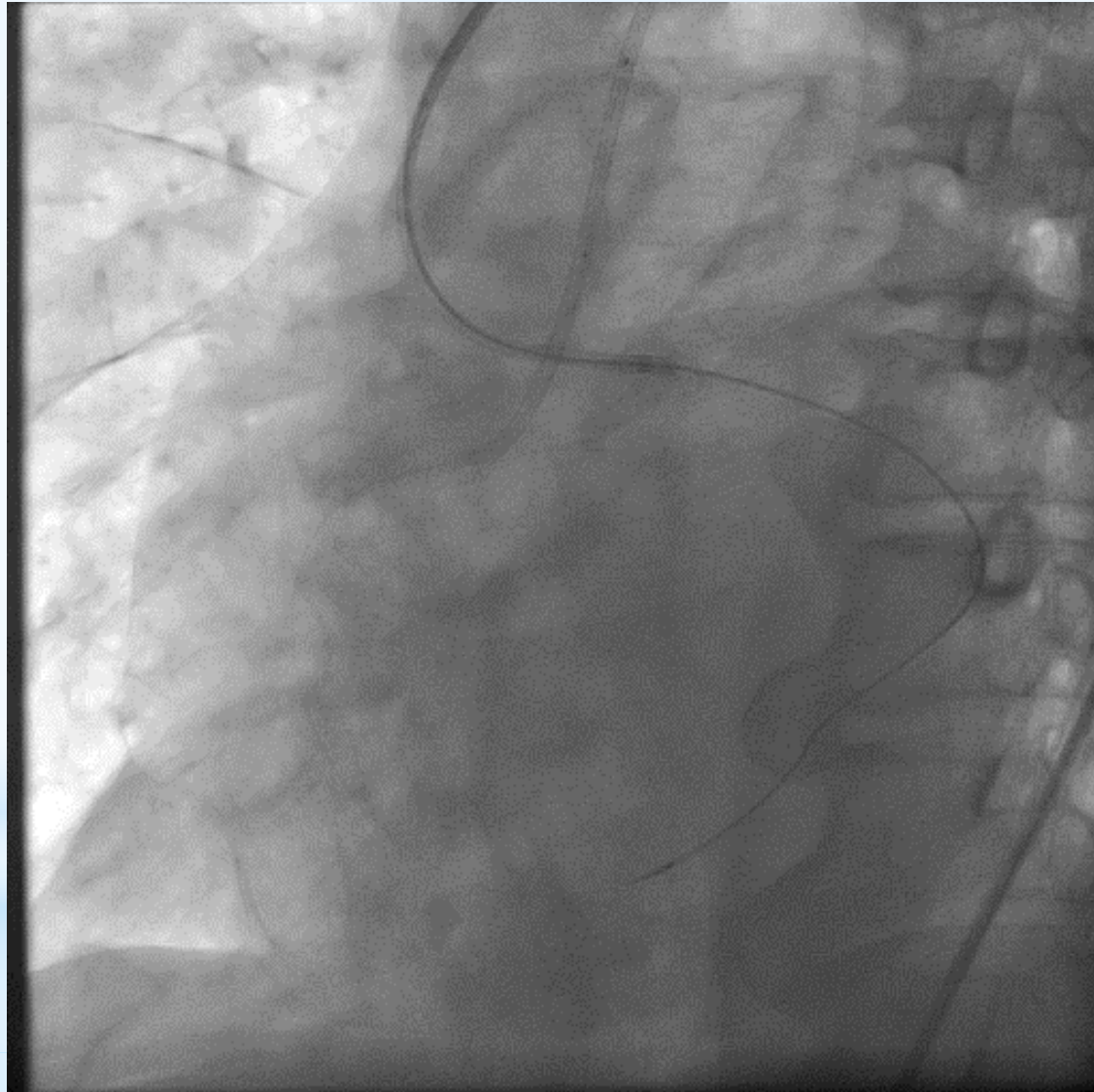

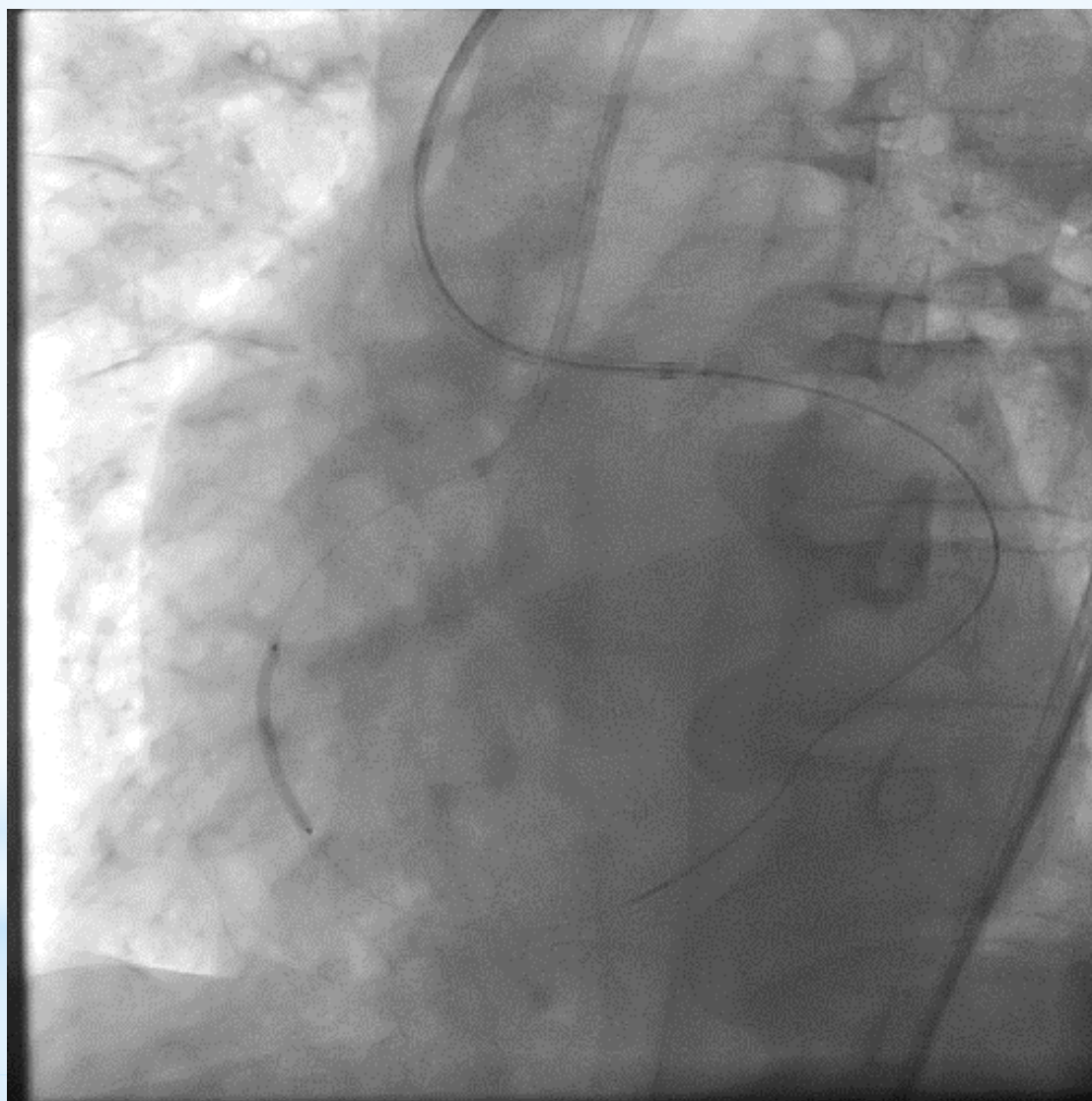

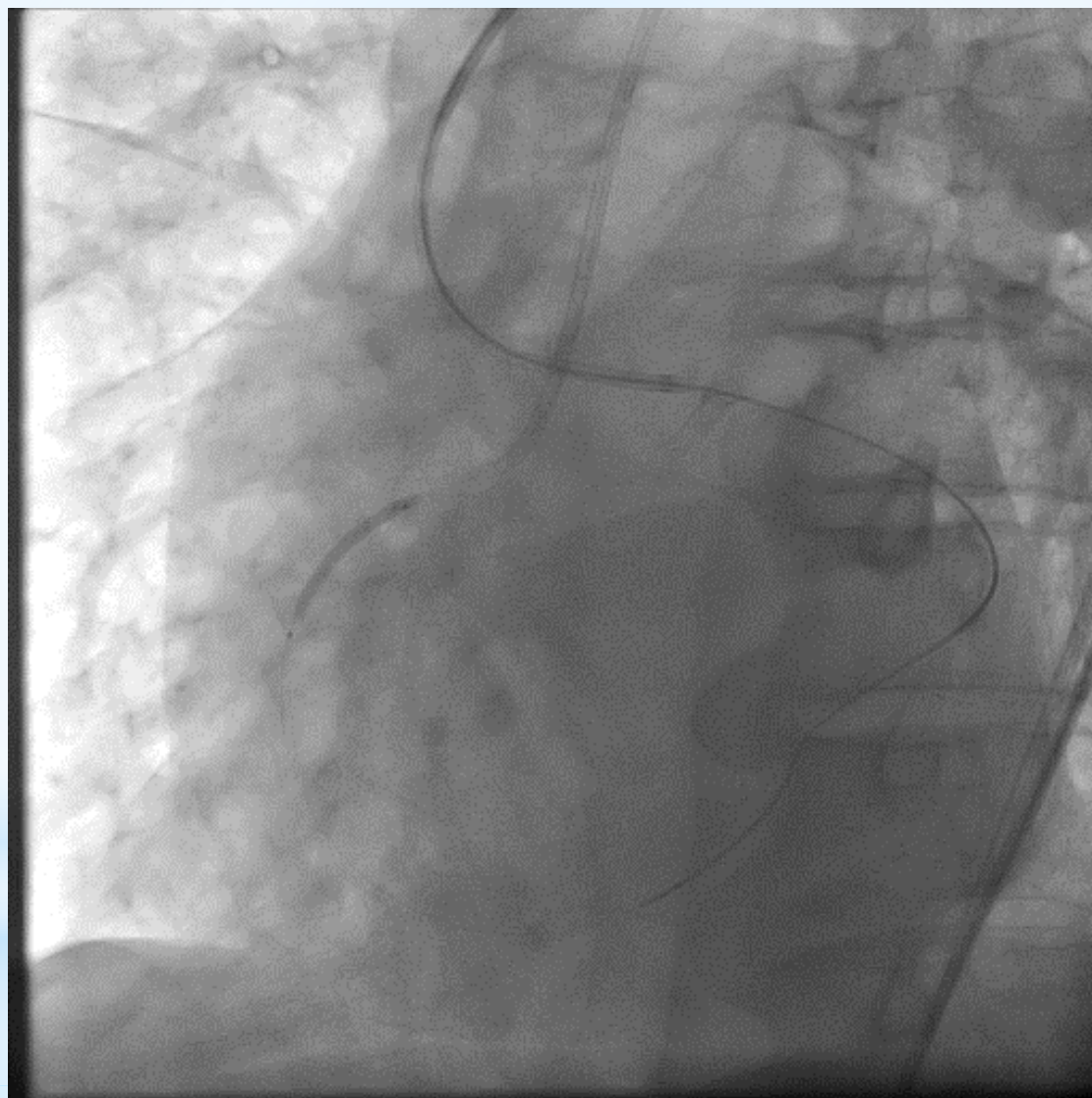

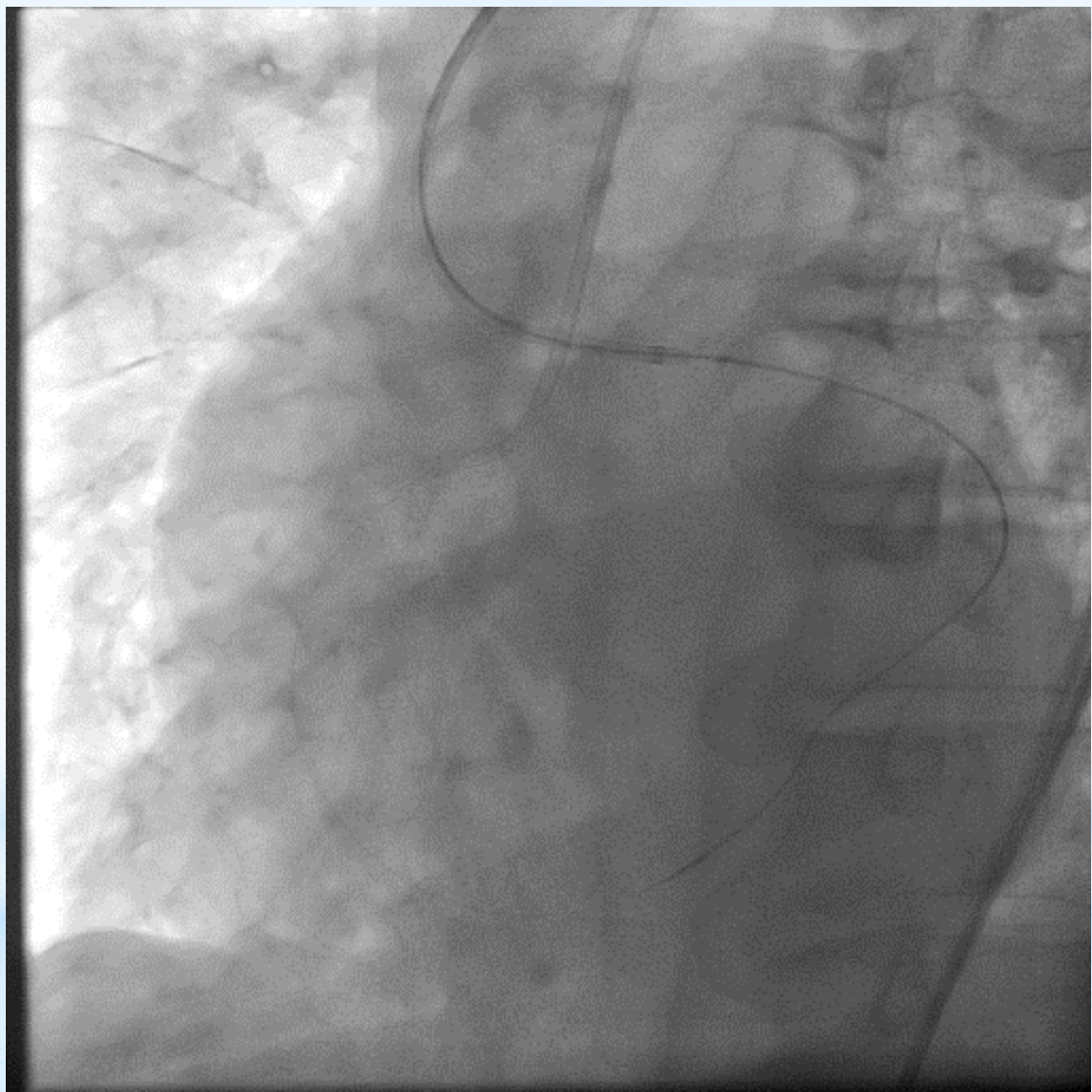

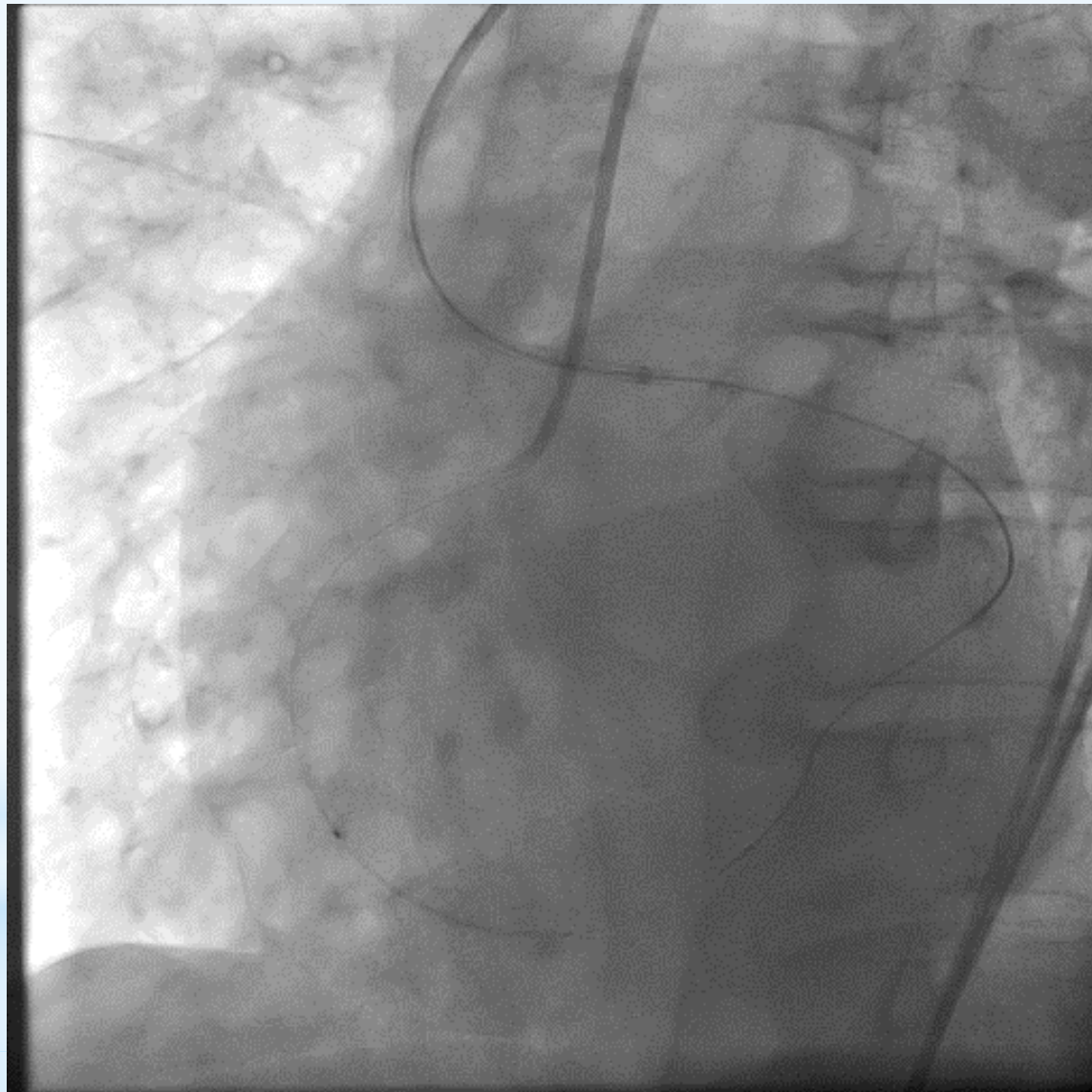

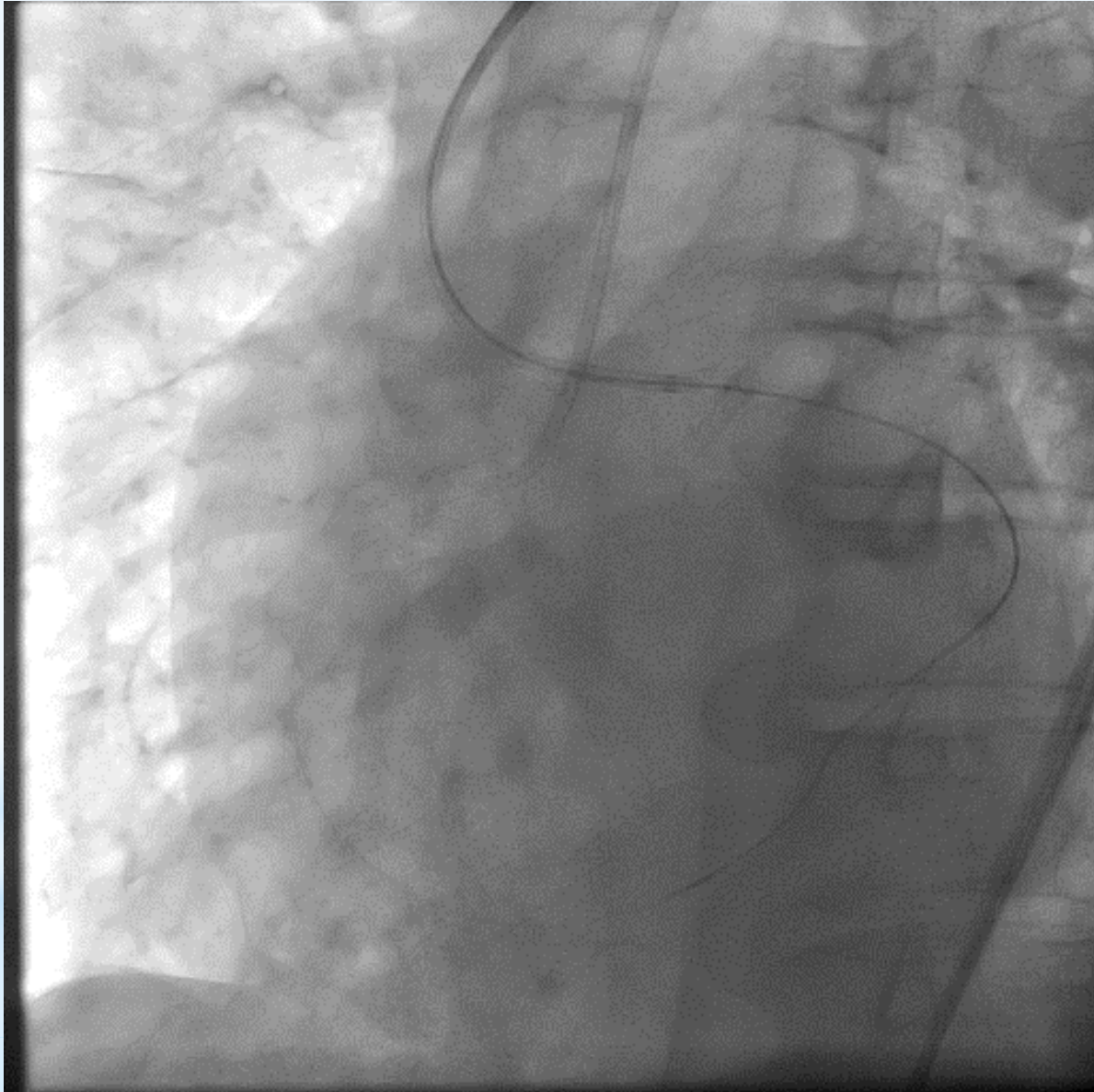

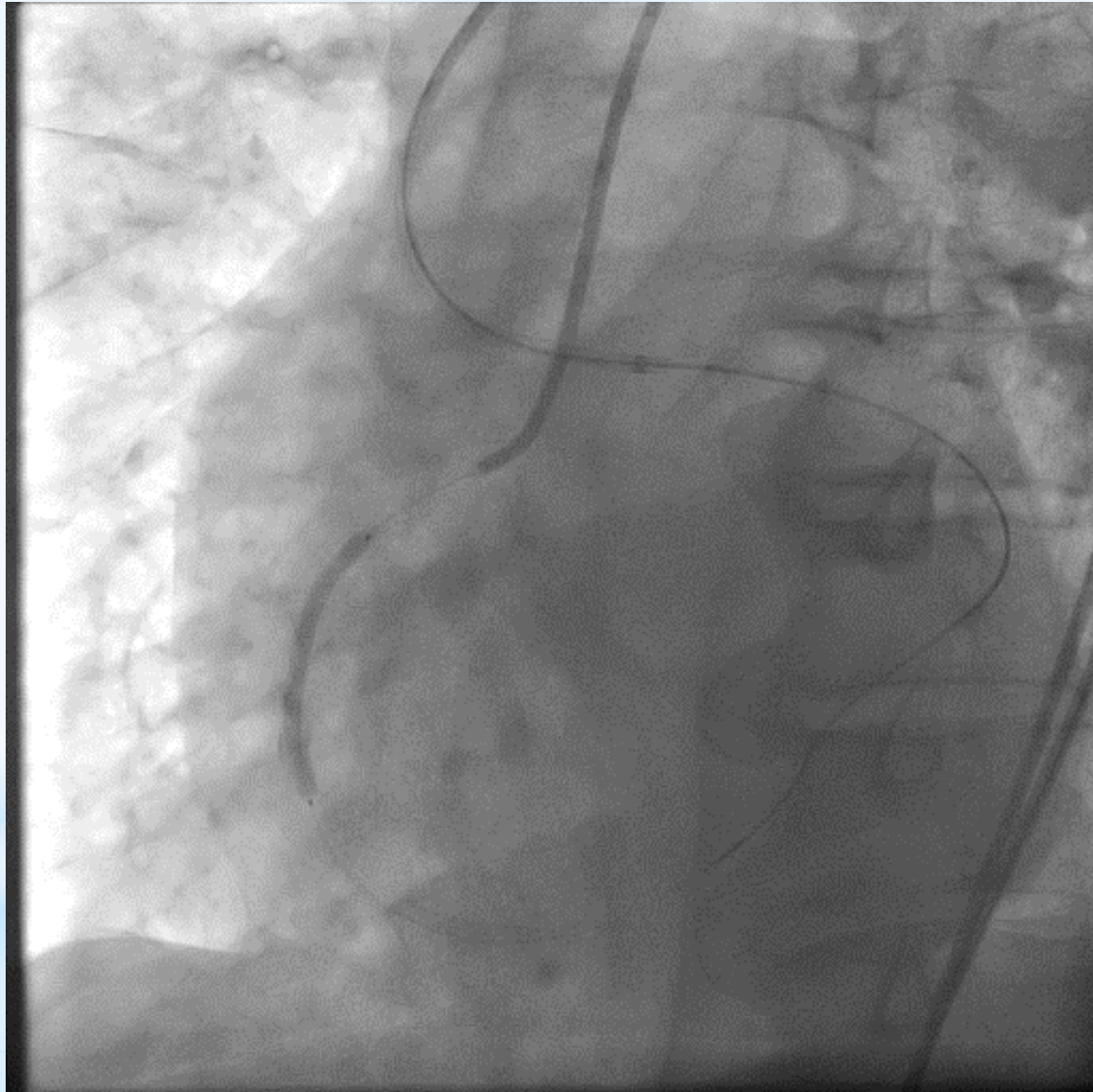

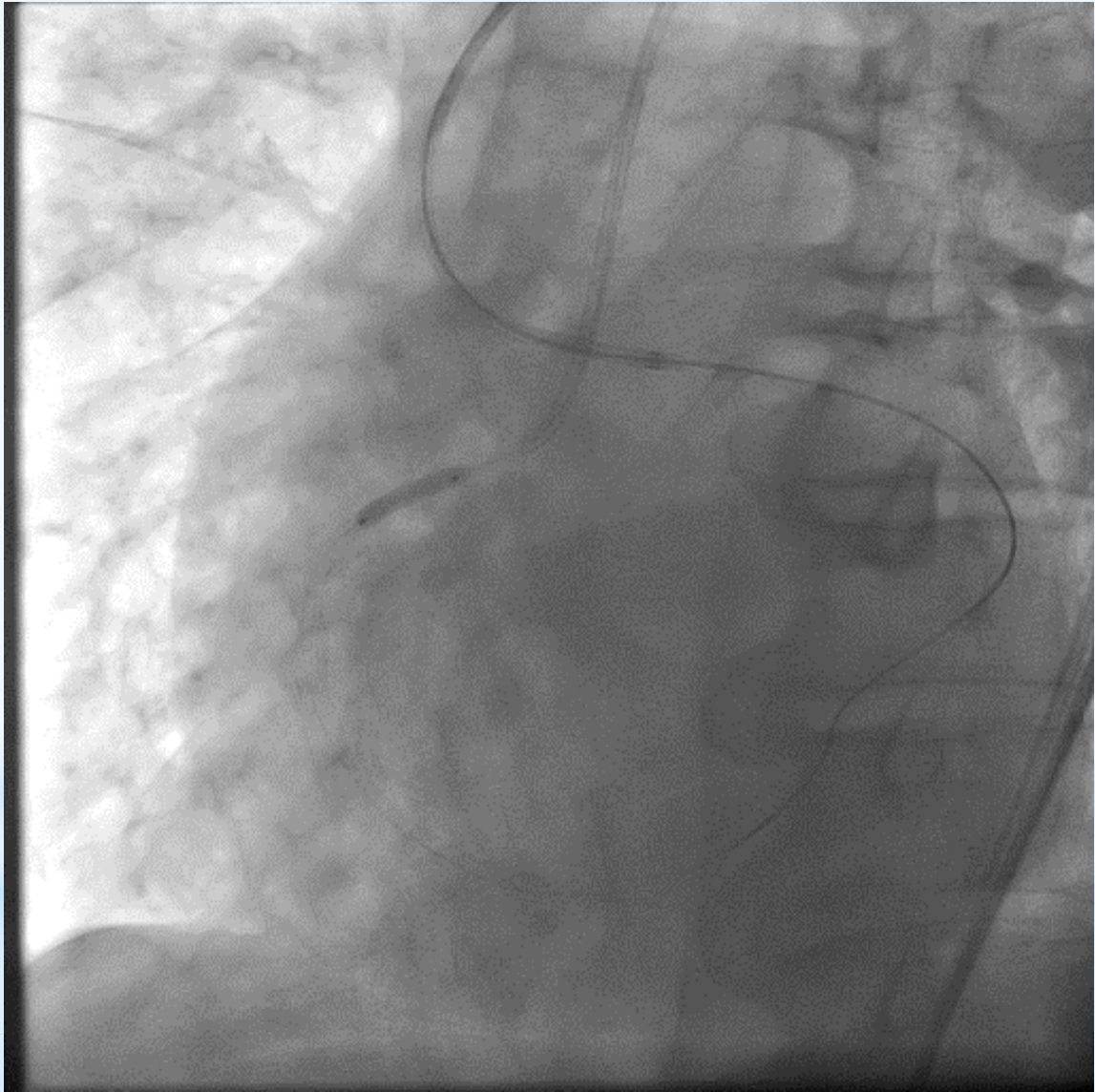

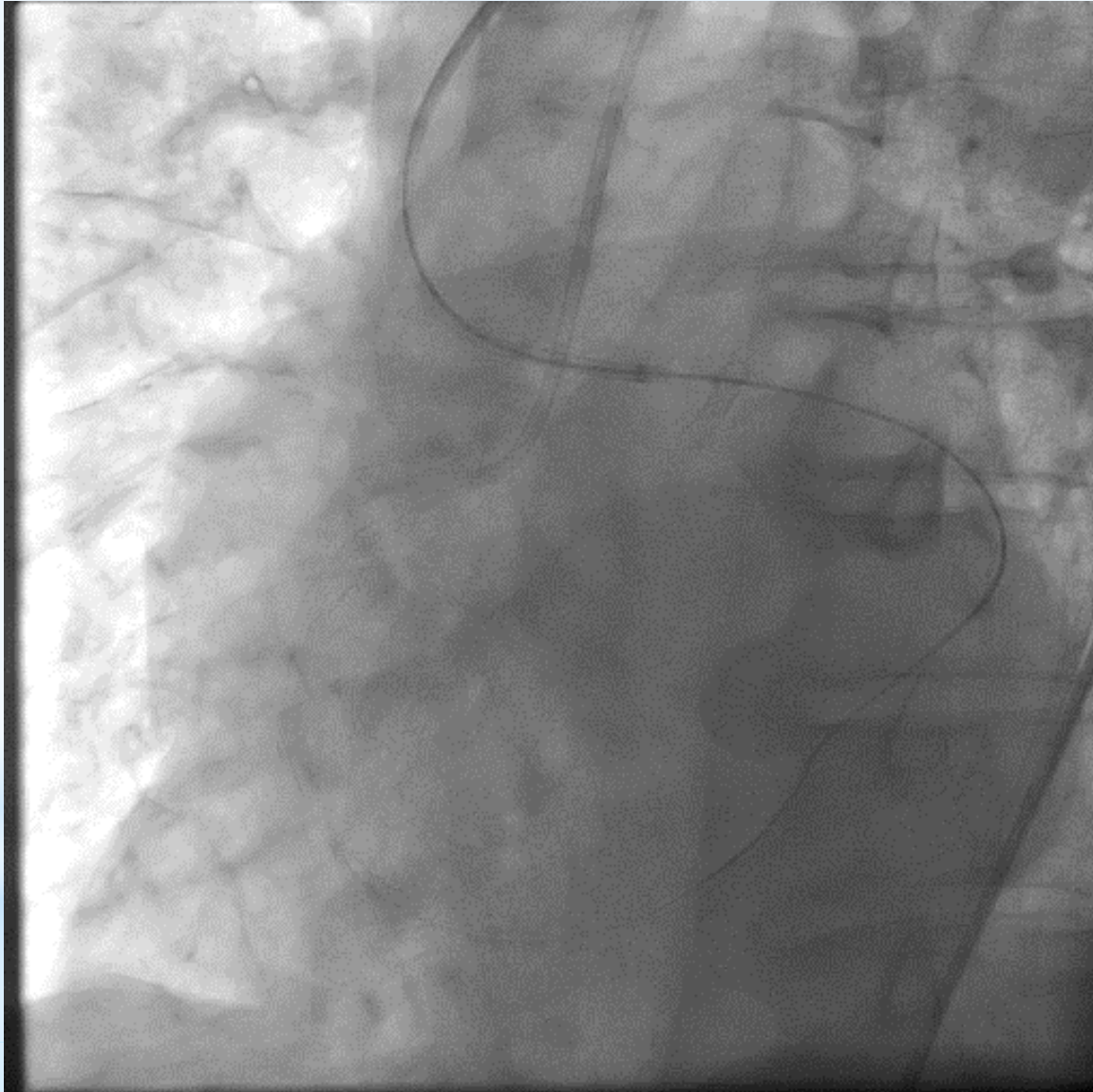

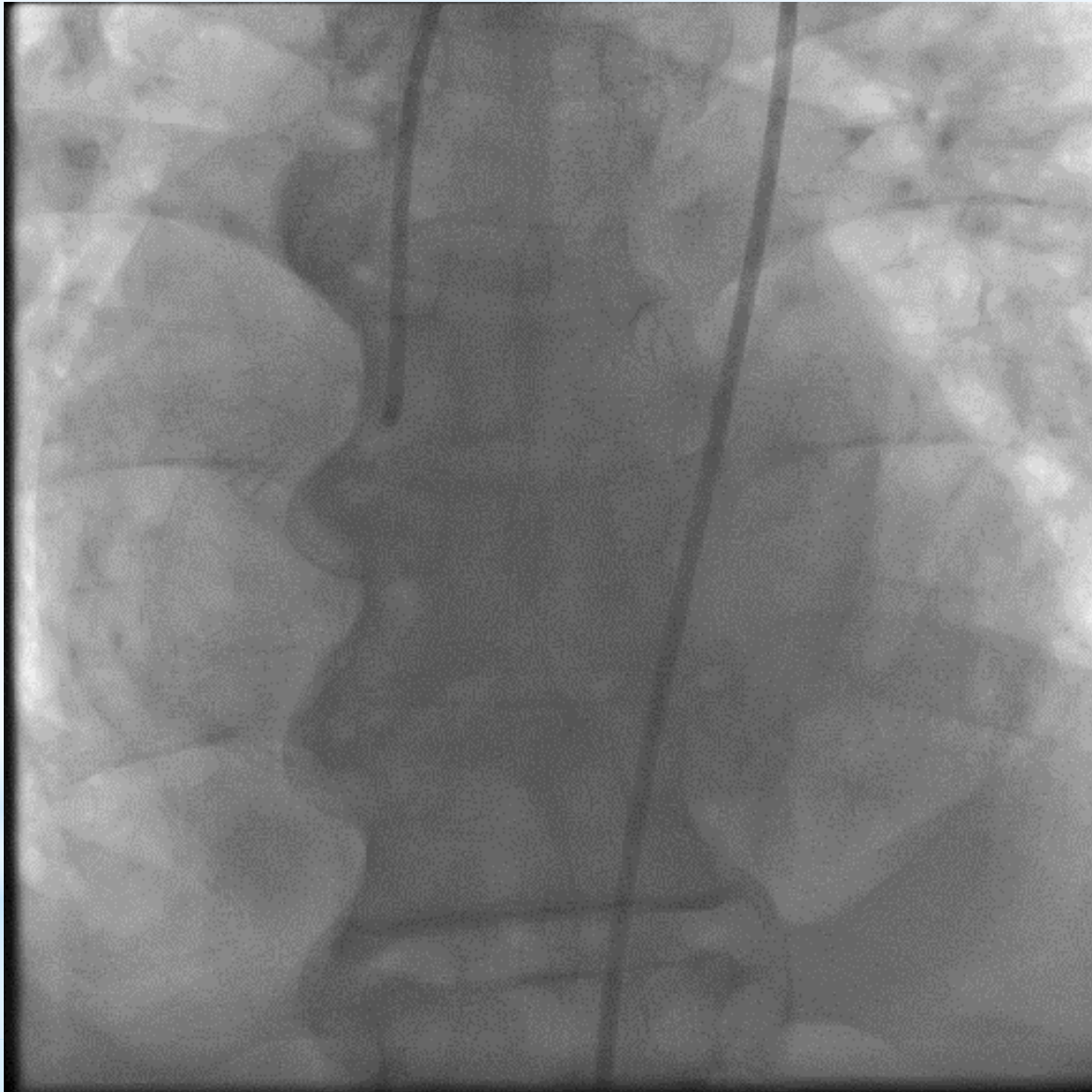

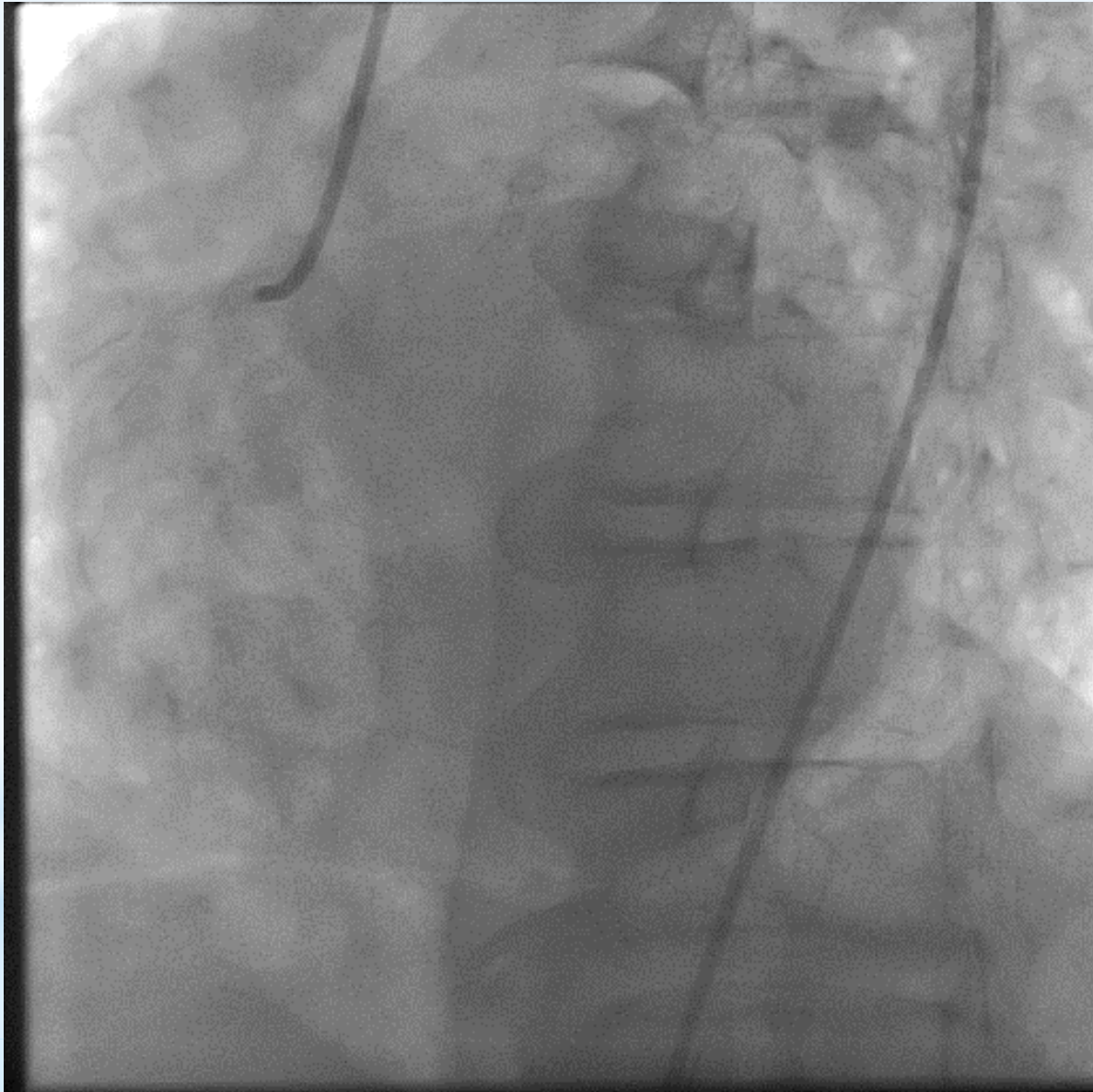

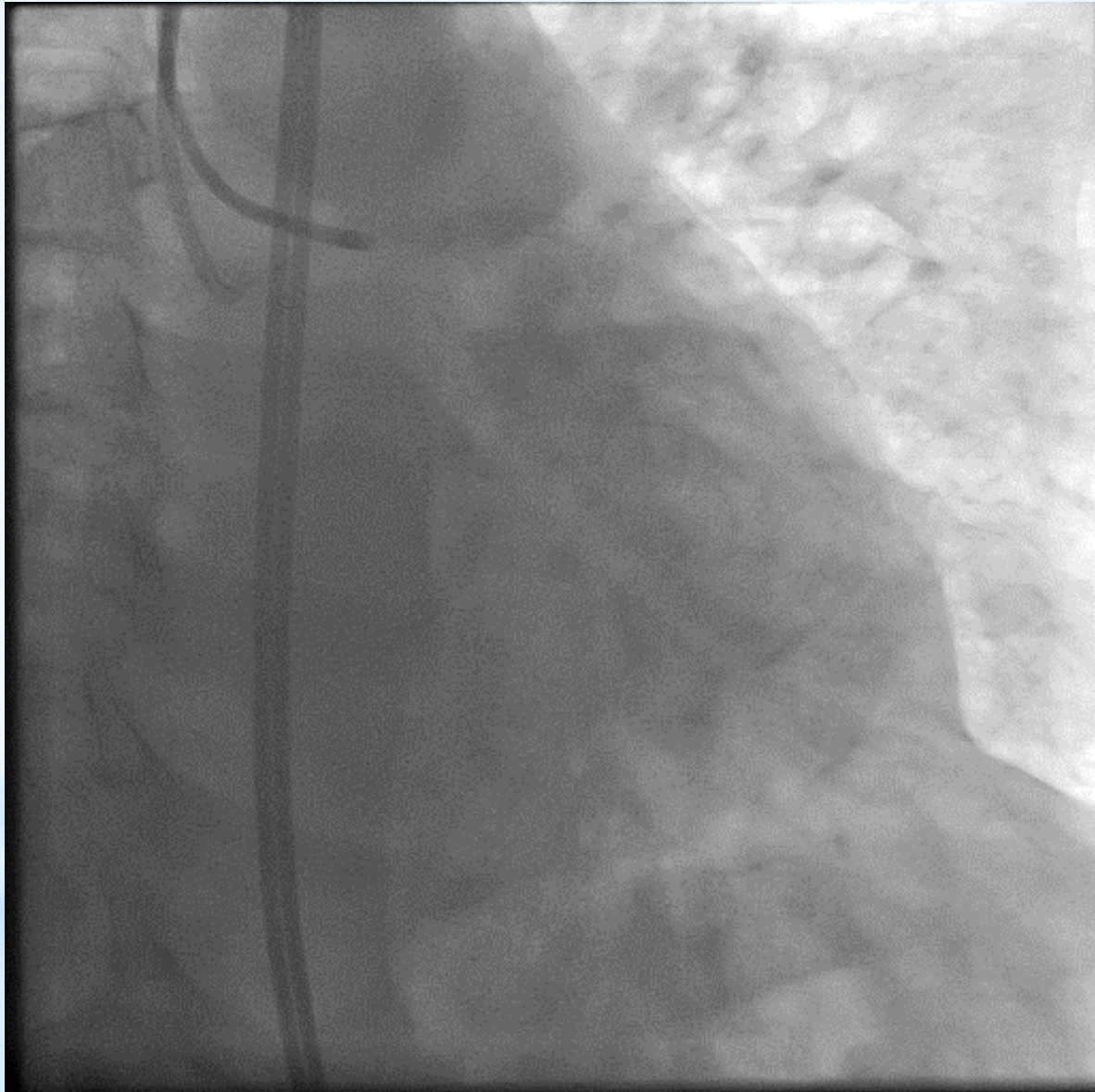

*Teşekkürler