

20 YILLIK RCA-KTO NUN RETROGRAD REVERSE-CART YÖNTEMİ İLE AÇILMASI

FIRAT ÜNİVERSİTESİ KARDİYOLOJİ KLİNİĞİ

DR.M.NECATİ DAĞLI

DR.M.ALİ KOBAT

68 yaşında erkek

20 yıl önce CABG

2003 Ao-PDA STENT

2007 Ao-PDA PTCA

DM (-)

HT (-)

Böbrek fonksiyonları normal

EKO:EF:%30 LV sistolid disfonksiyon

Göğüs ağrısı (+)

CCS Klas III

Başka merkezlerde CX ve RCA antegrad
başarısız KTO girişimi

KAG

- LAD D₂ sonrası %100
- RCA proksimal %100
- Ao-PDA ostial %100
- Cx OM₁ sonrası %100
- LİMA-LAD açık

- 

- Sağ femorale 7F ve sol femoral 6F sheat
 - RCA ya 6F AR2 Sol ana koronere 7F EBU kateter

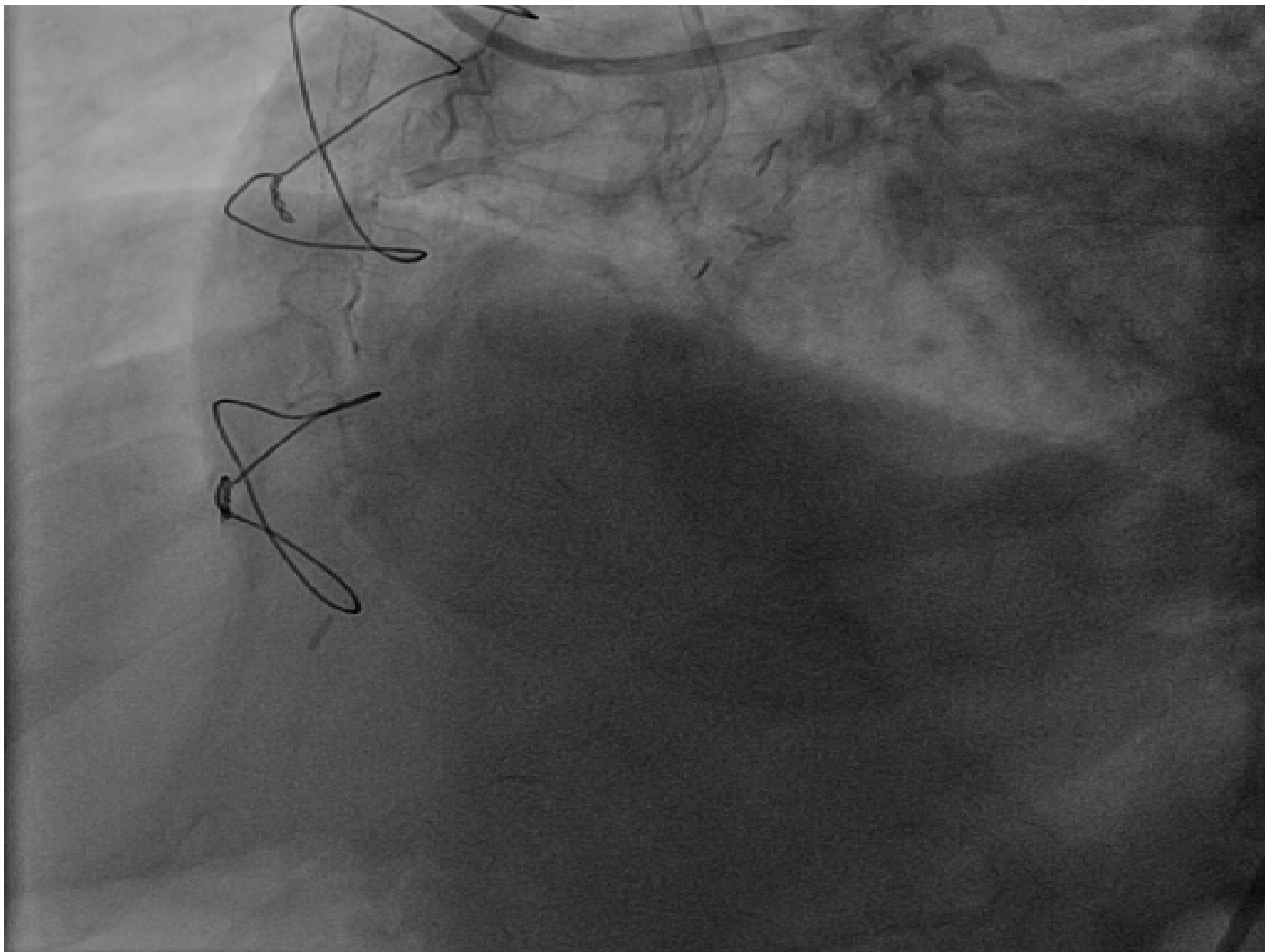

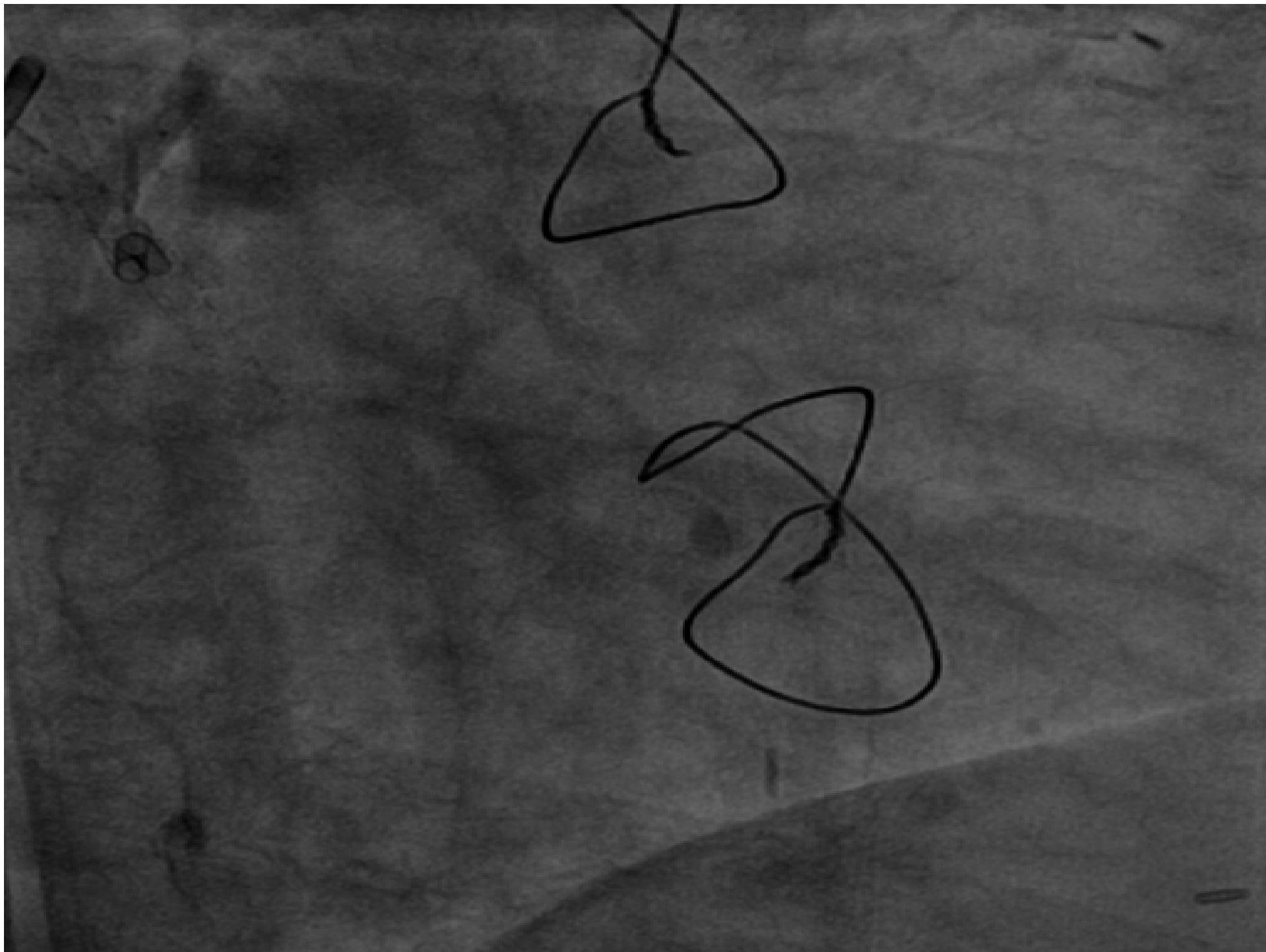

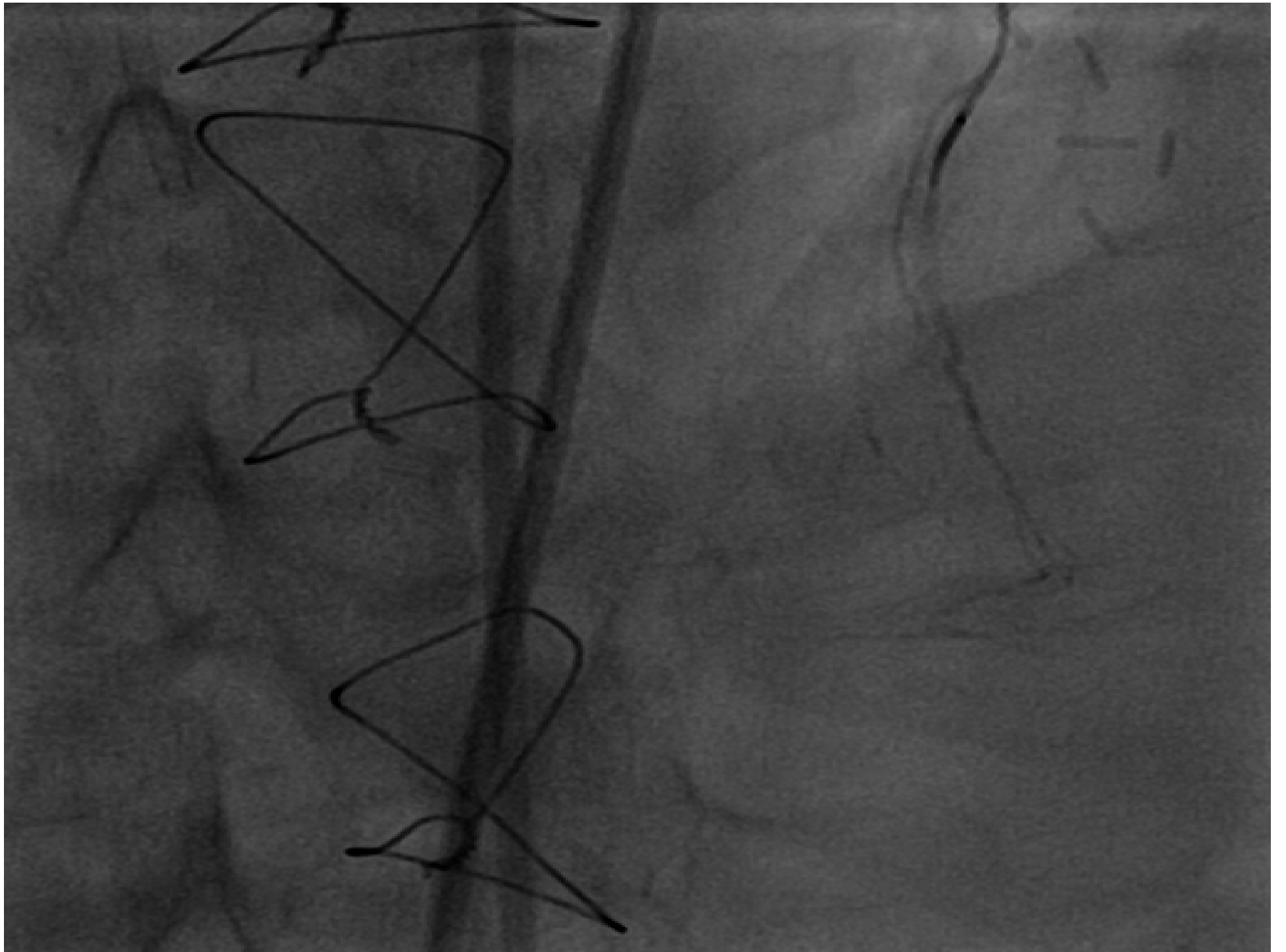

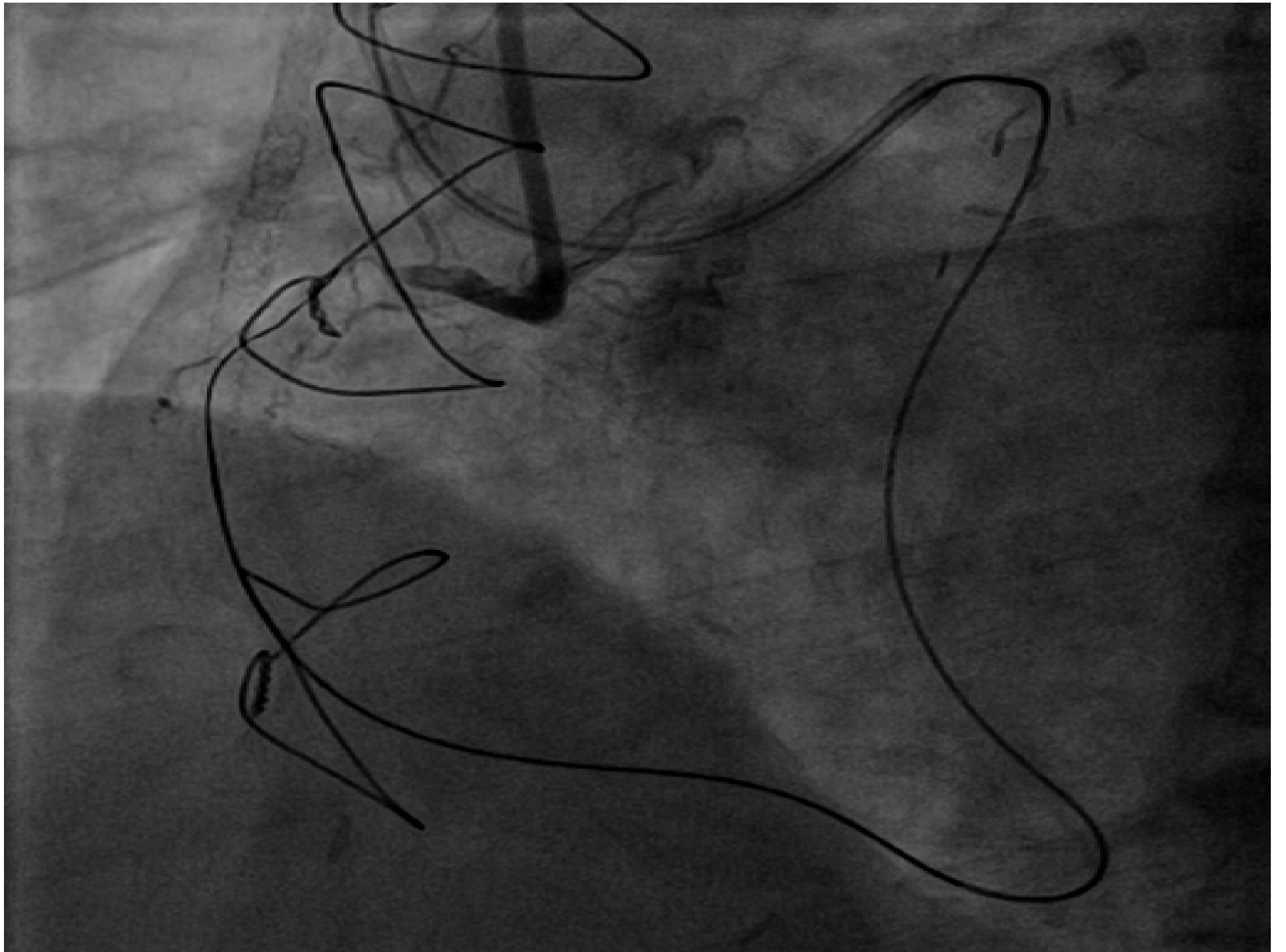

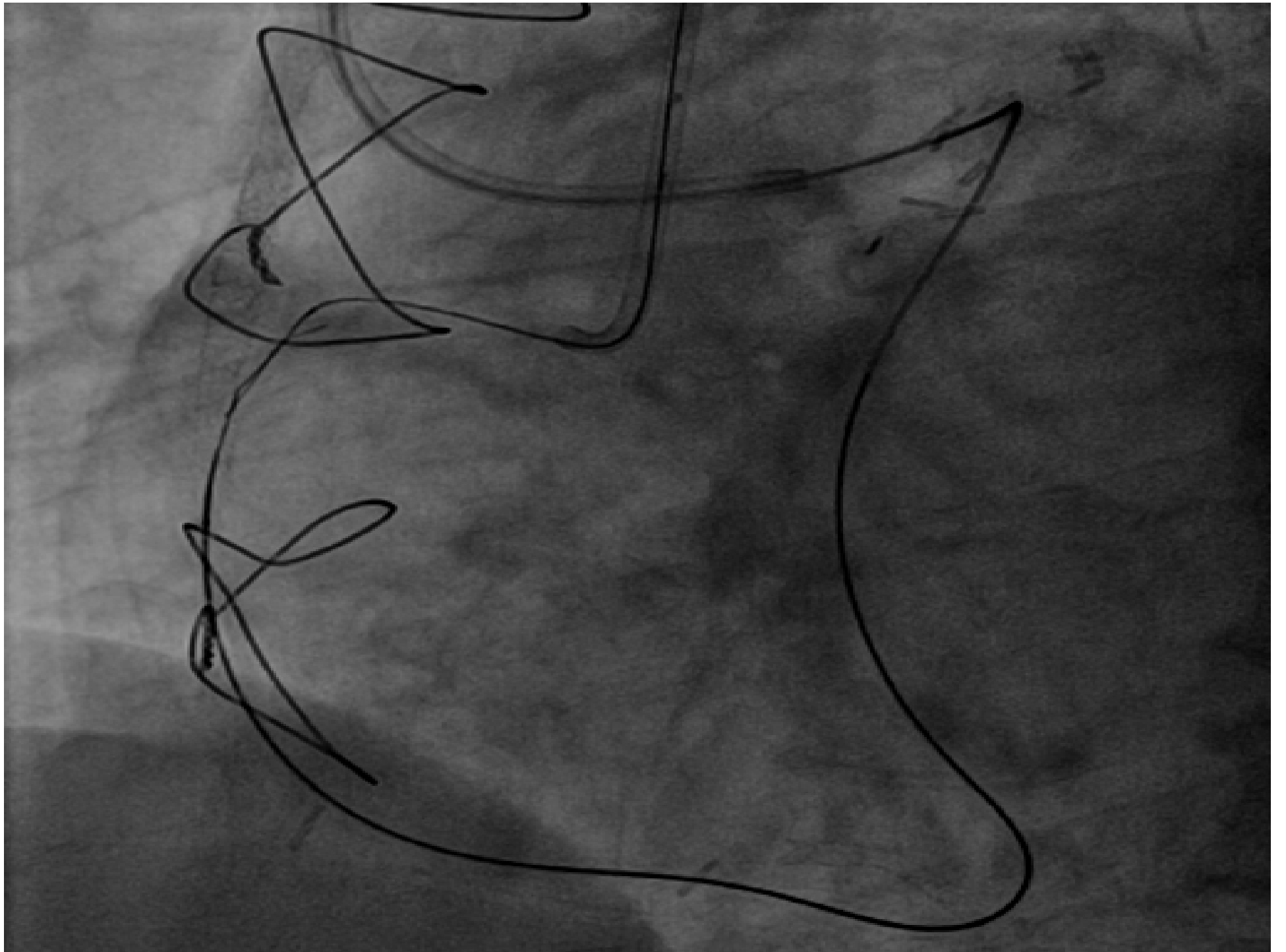

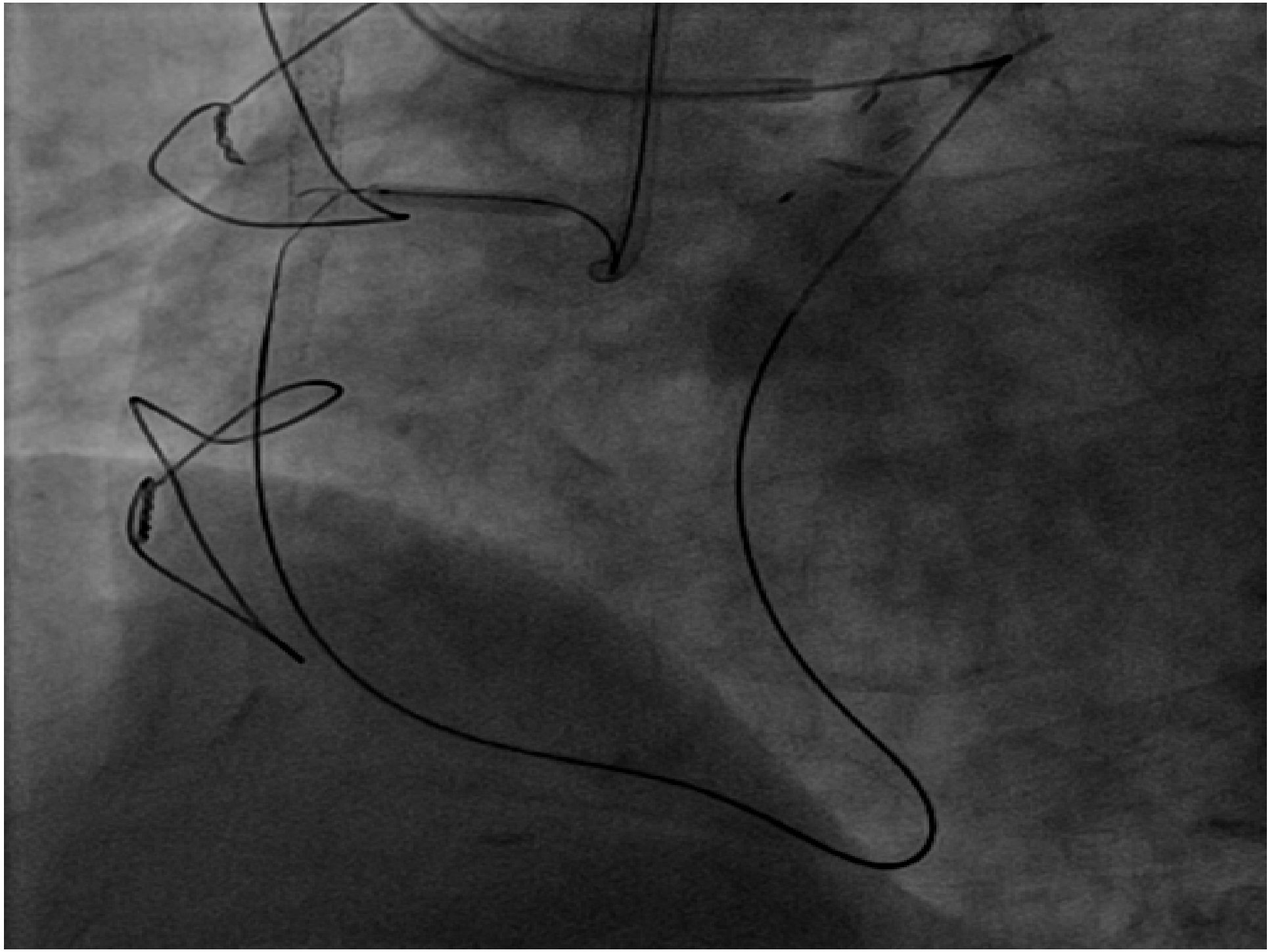

ExtremePACS AVI sekansı

AHMET SUT
2014-1057PCI CTO (M)
11.08.2014 10:51:12
XA

53 Kesit



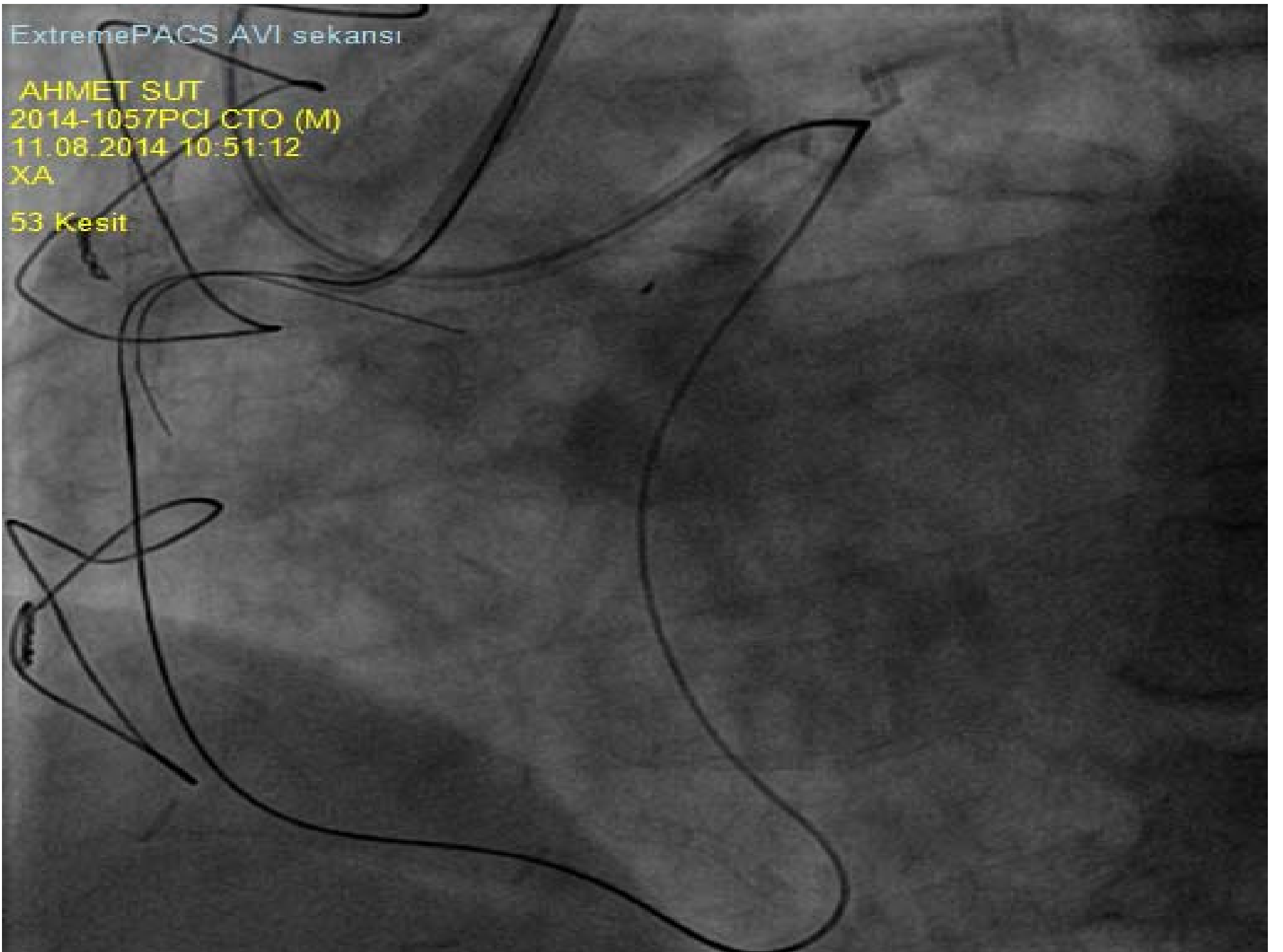

ExtremePACS AVI sekansı

AHMET SUT

2014-1057PCI CTO (M)

11.08.2014 10:51:12

XA

12 Kesit



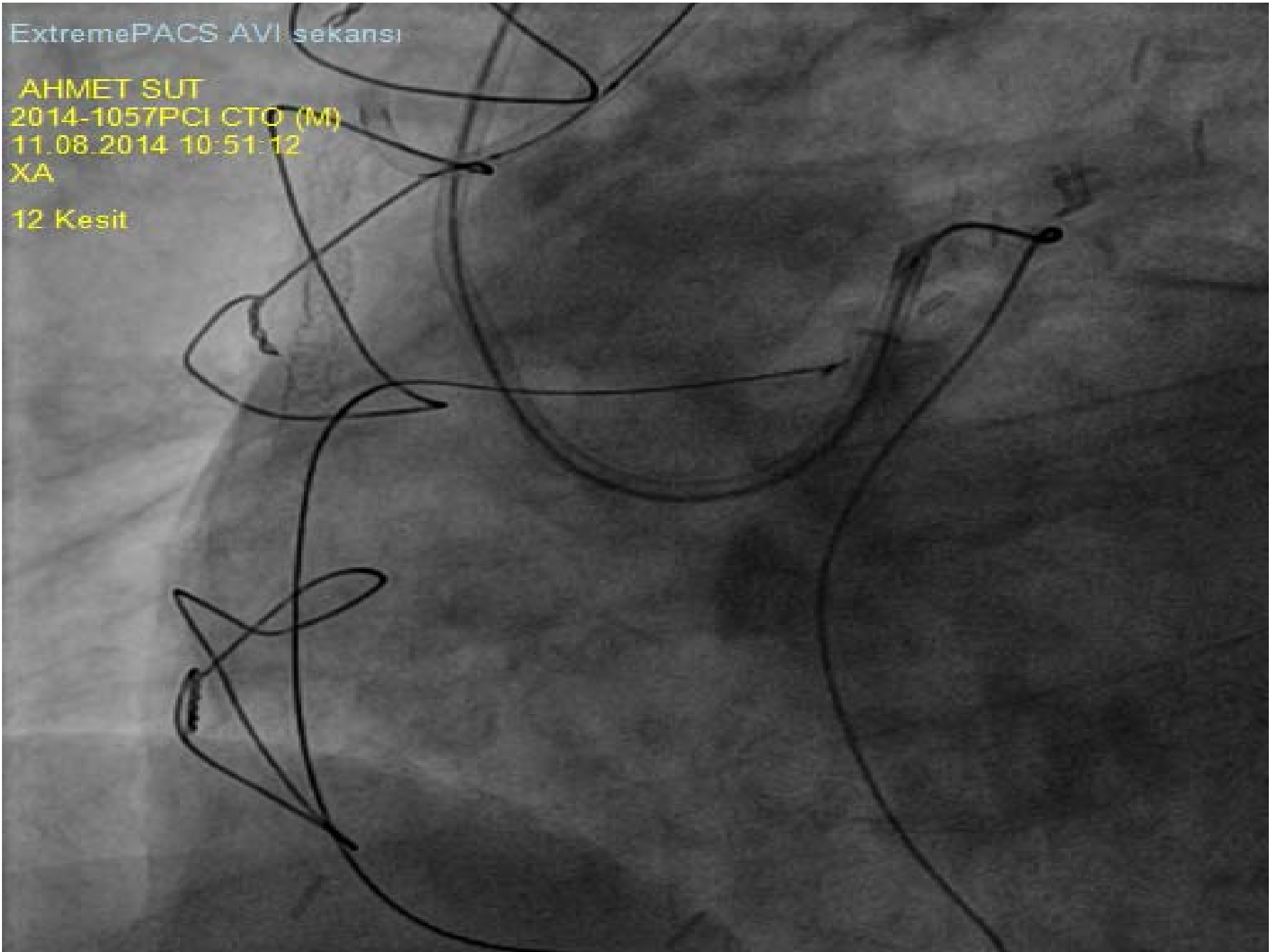

ExtremePACS AVI sekansı

AHMET SUT

2014-1057PCI CTO (M)

11.08.2014 10:51:12

XA

60 Kesit



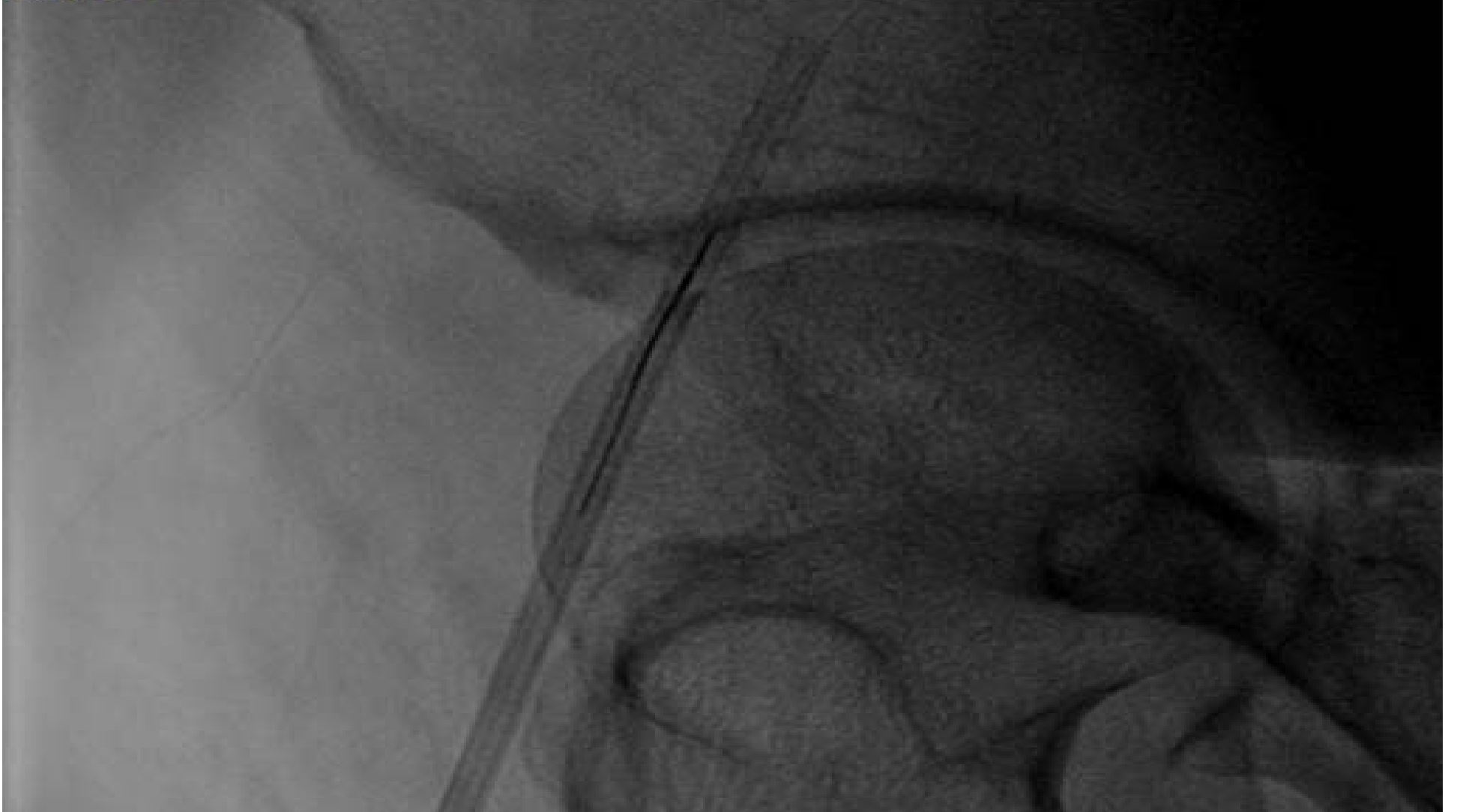

ExtremePACS AVI sekansı

AHMET SUT

2014-1057PCI CTO (M)

11.08.2014 10:51:12

XA

85 Kesit



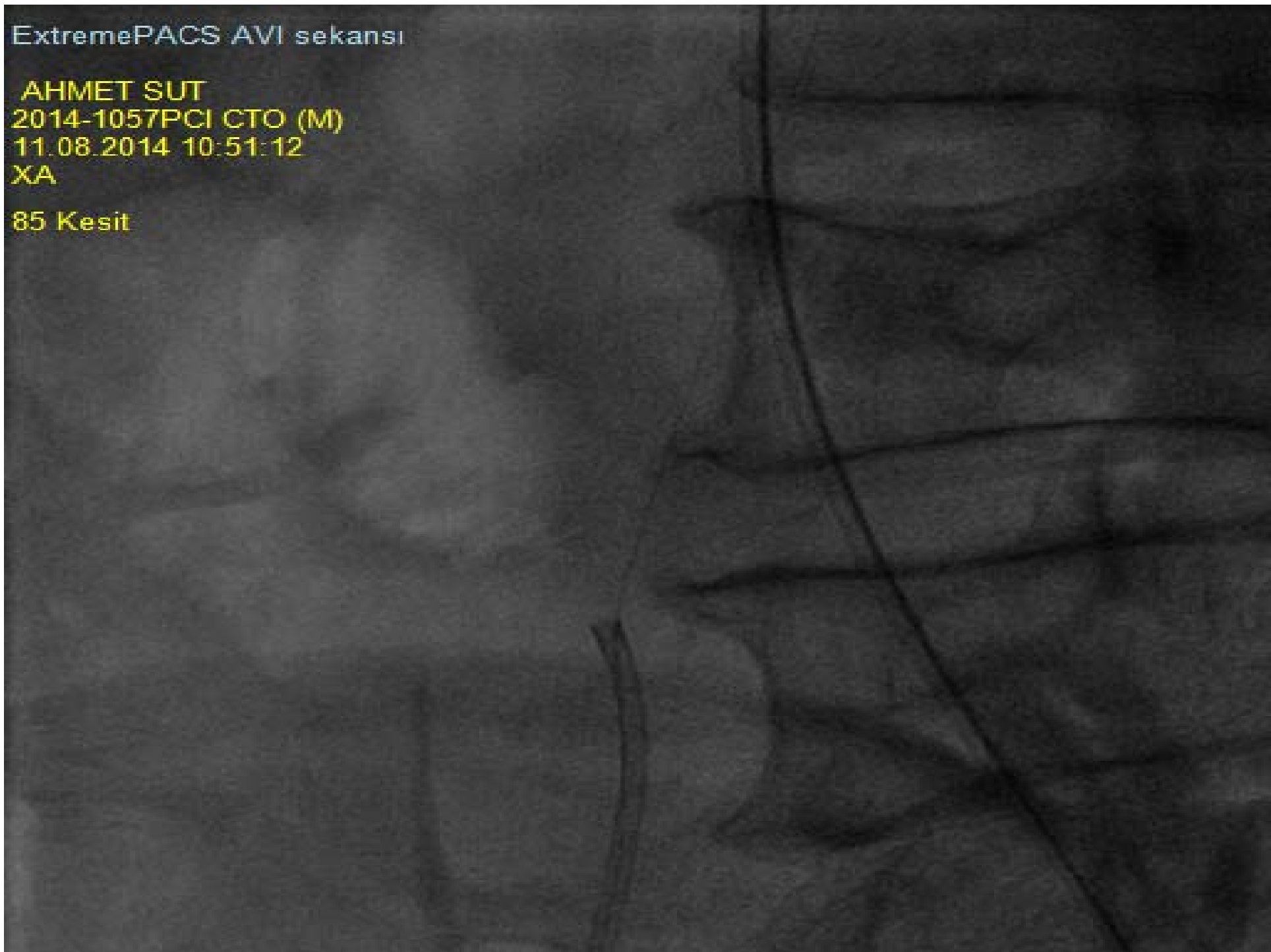

ExtremePACS AVI sekansı

AHMET SUT

2014-1057PCI CTO (M)

11.08.2014 10:51:12

XA

61 Kesit



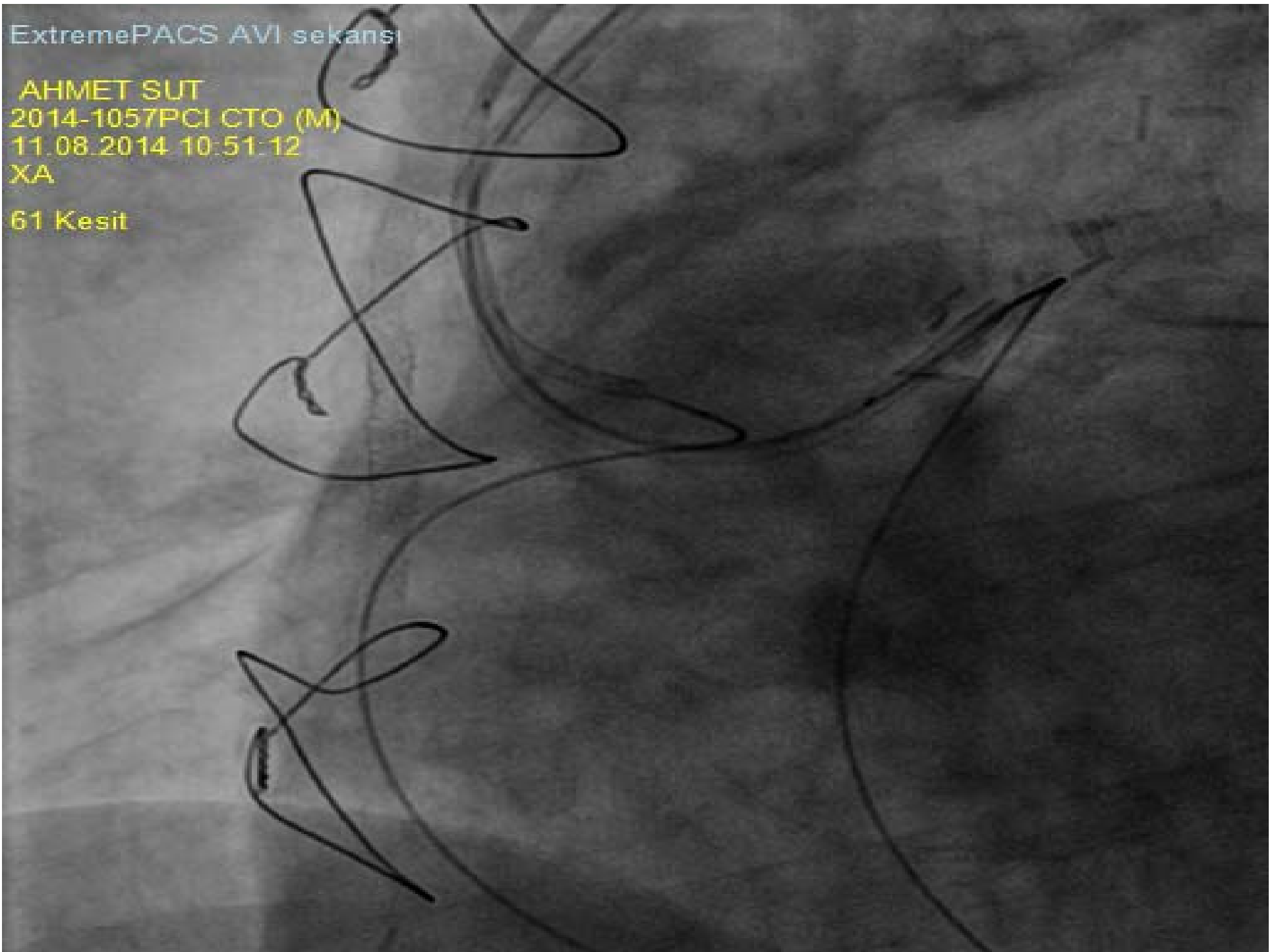

ExtremePACS AVI sekansı

AHMET SUT

2014-1057PCI CTO (M)

11.08.2014 10:51:12

XA

8 Kesit



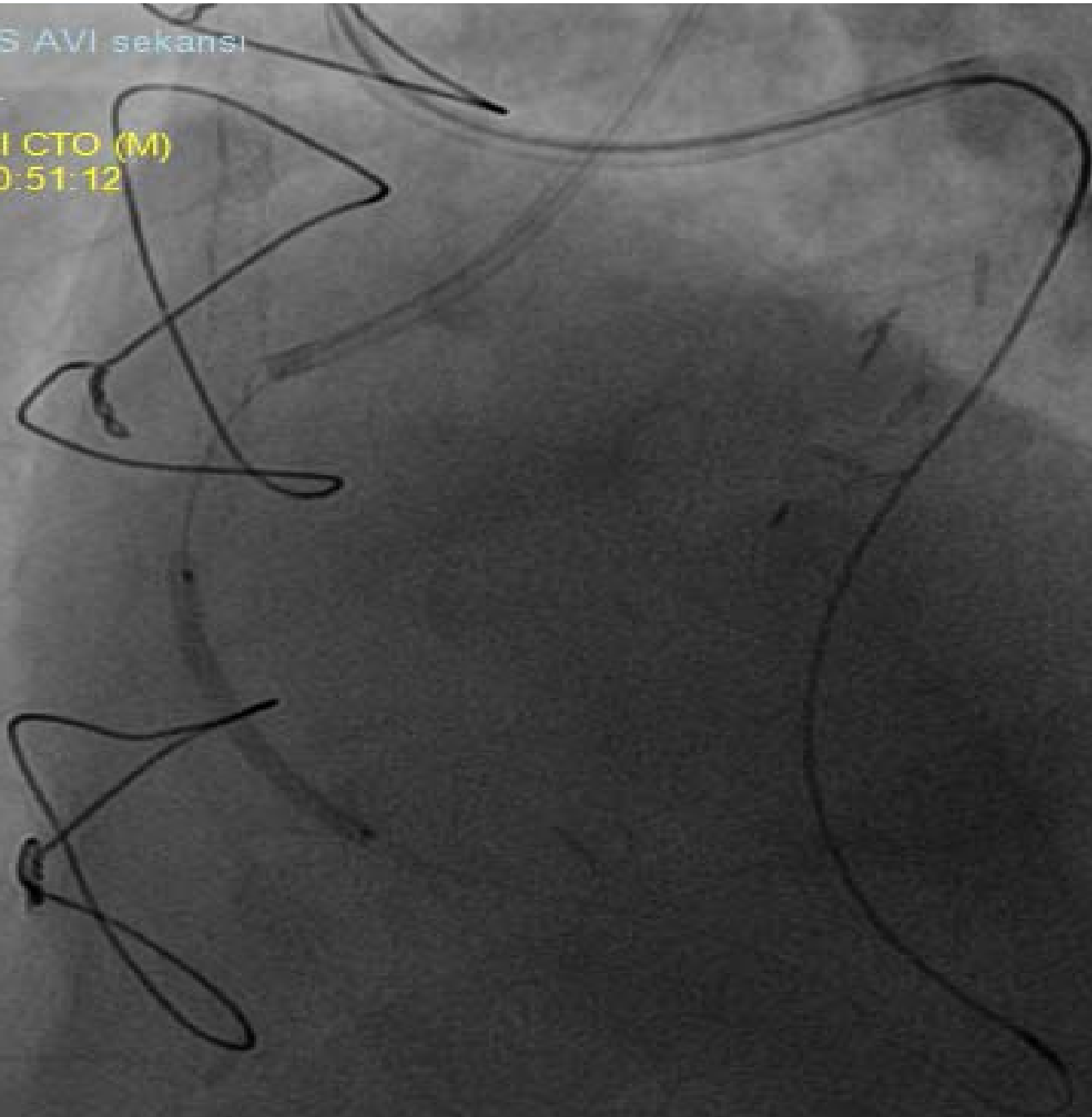

ExtremePACS AVI sekansı

AHMET SUT
2014-1057PCI CTO (M)
11.08.2014 10:51:12
XA

131 Kesit



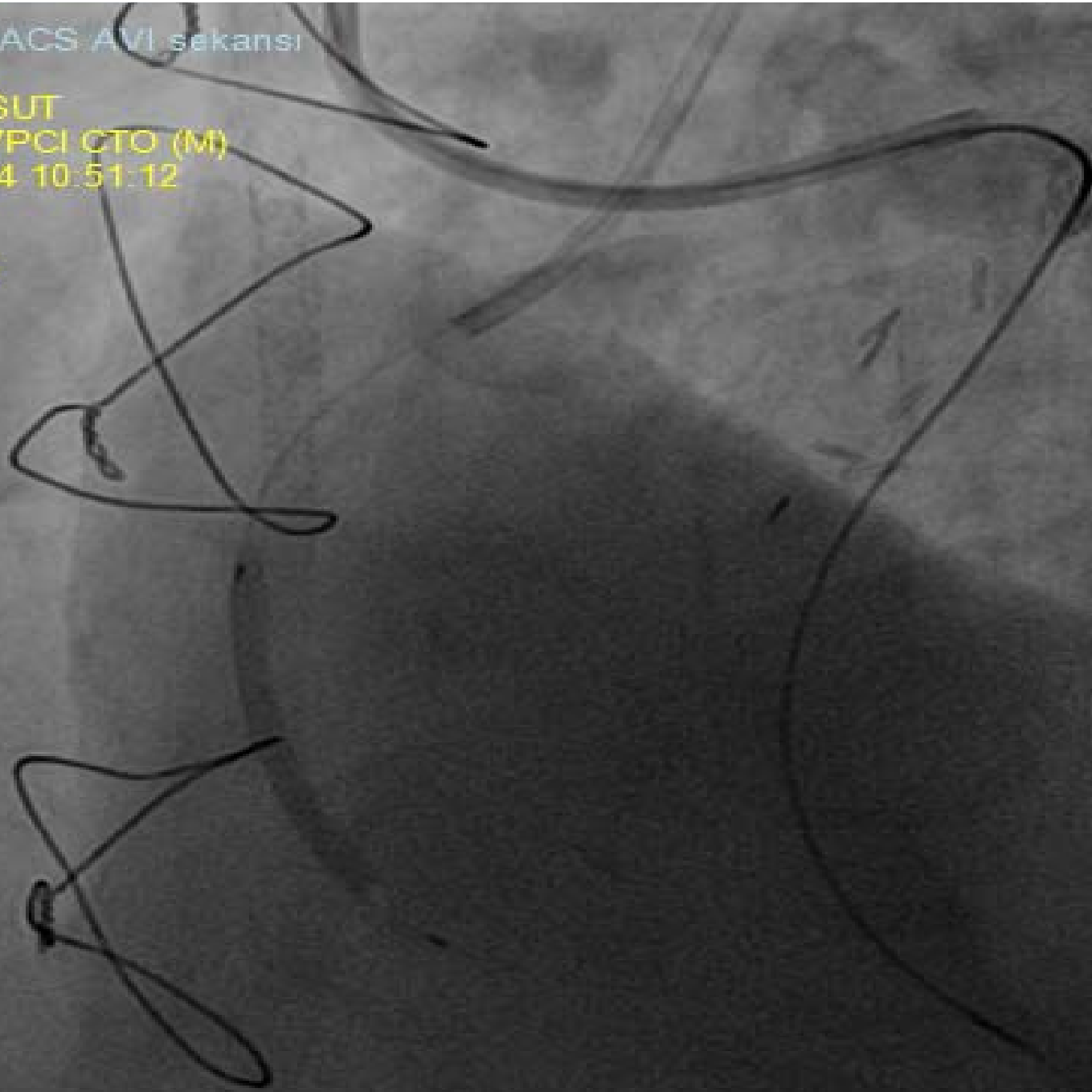

ExtremePACS AVI sekansı

AHMET SUT

2014-1057PCI CTO (M)

11.08.2014 10:51:12

XA

13 Kesit



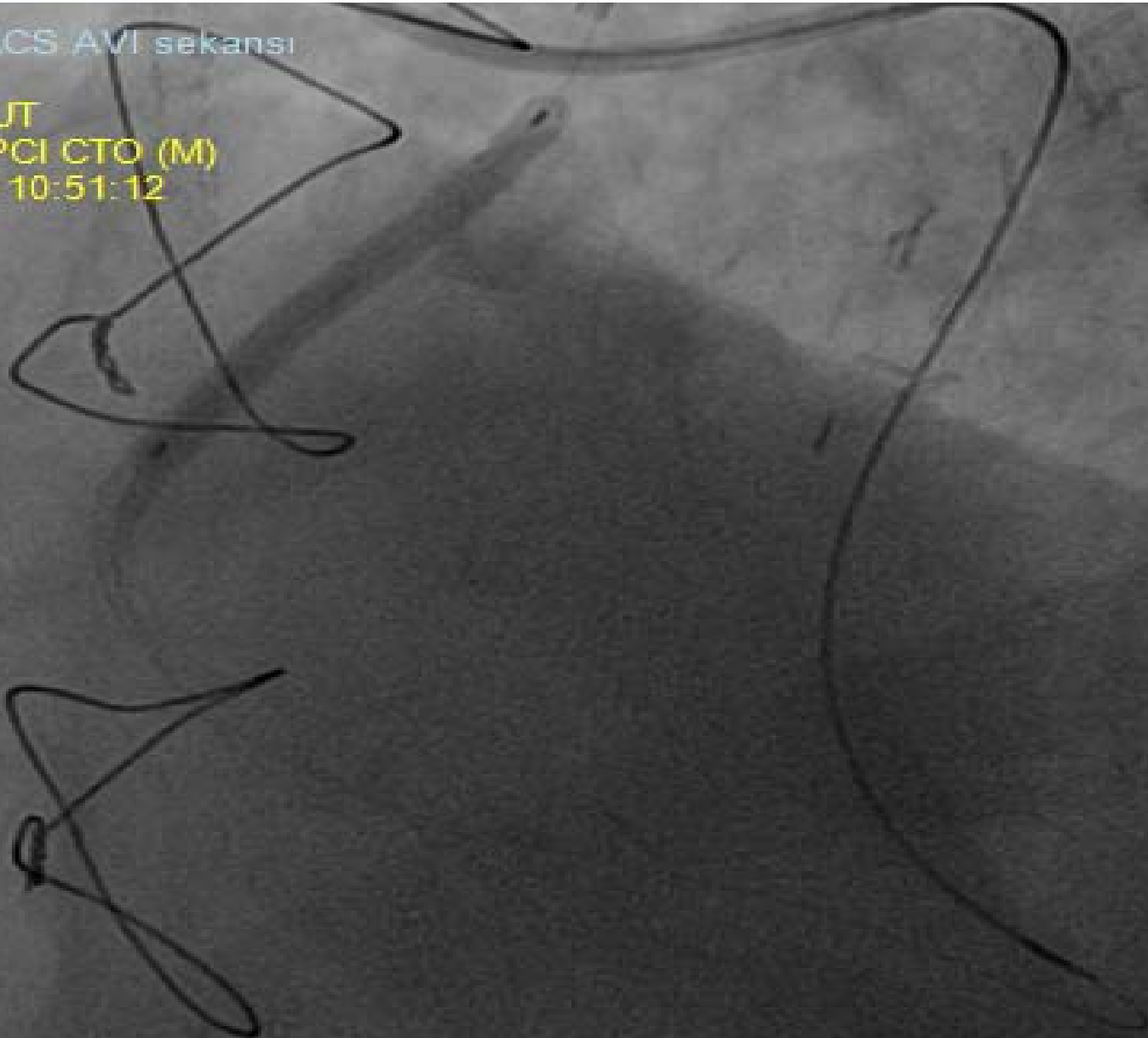

ExtremePACS AVI sekansı

AHMET SUT

2014-1057PCI CTO (M)

11.08.2014 10:51:12

XA

62 Kesit



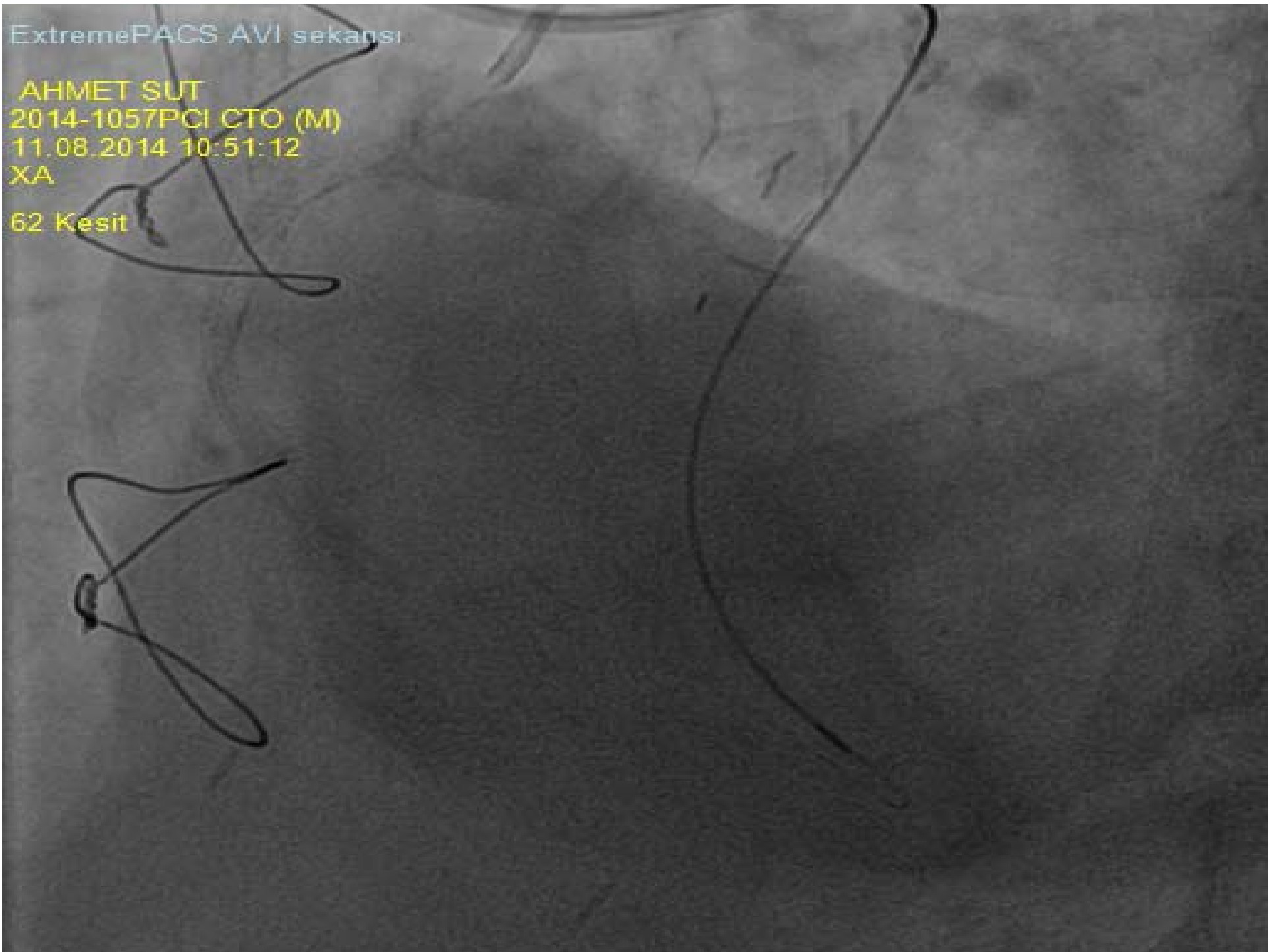

ExtremePACS AVI sekansı

AHMET SUT

2014-1057PCI CTO (M)

11.08.2014 10:51:12

XA

68 Kesit

ExtremePACS AVI sekansı

AHMET SUT
2014-2418-CTO (M)
19.09.2014 11:26:22
XA

64 Kesit



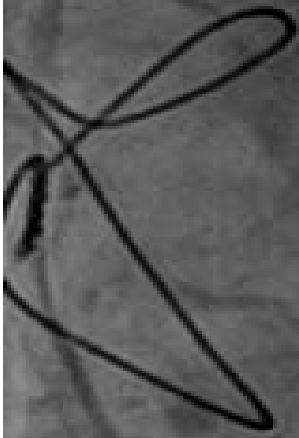

ExtremePACS AVI sekansı

AHMET SUT

2014-2418-CTO (M)

19.09.2014 11:26:22

XA

97 Kesit



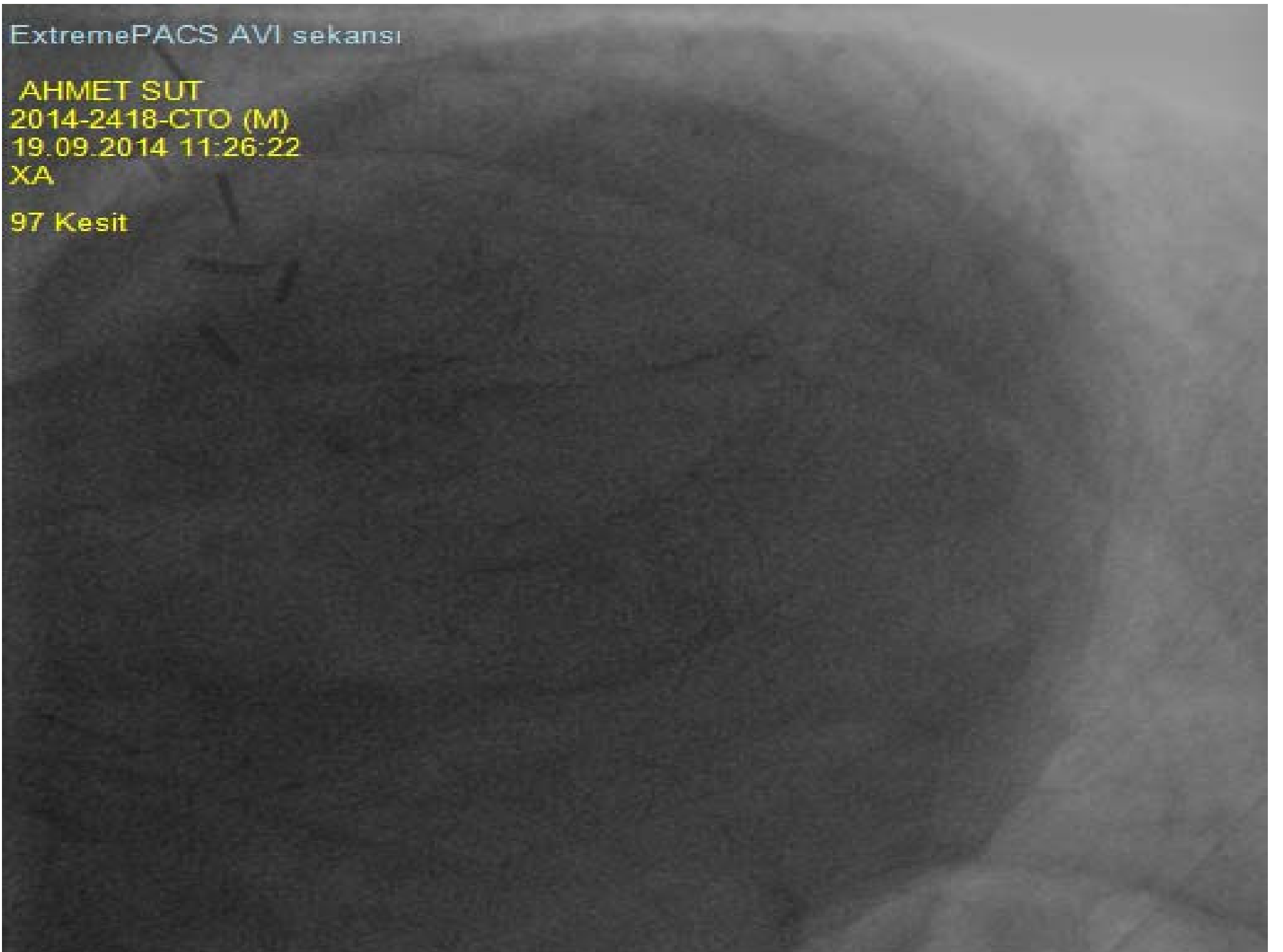

ExtremePACS AVI sekansı

AHMET SUT
2014-2418-CTO (M)
19.09.2014 11:26:22
XA

129 Kesit



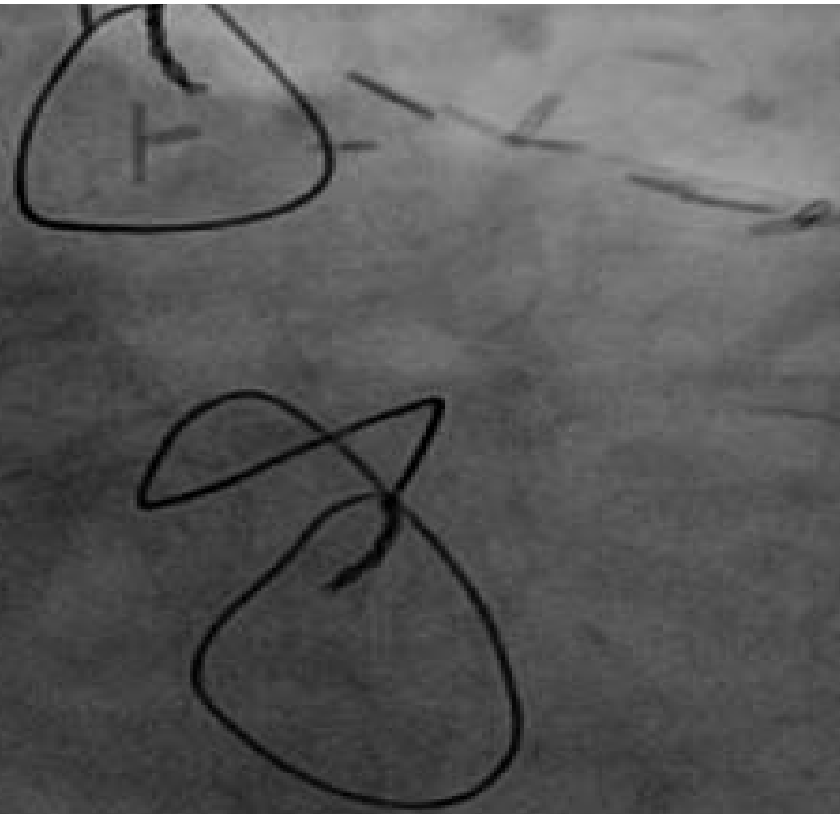

ExtremePACS AVI sekansı

AHMET SUT
2014-2418-CTO (M)
19.09.2014 11:26:22
XA

146 Kesit



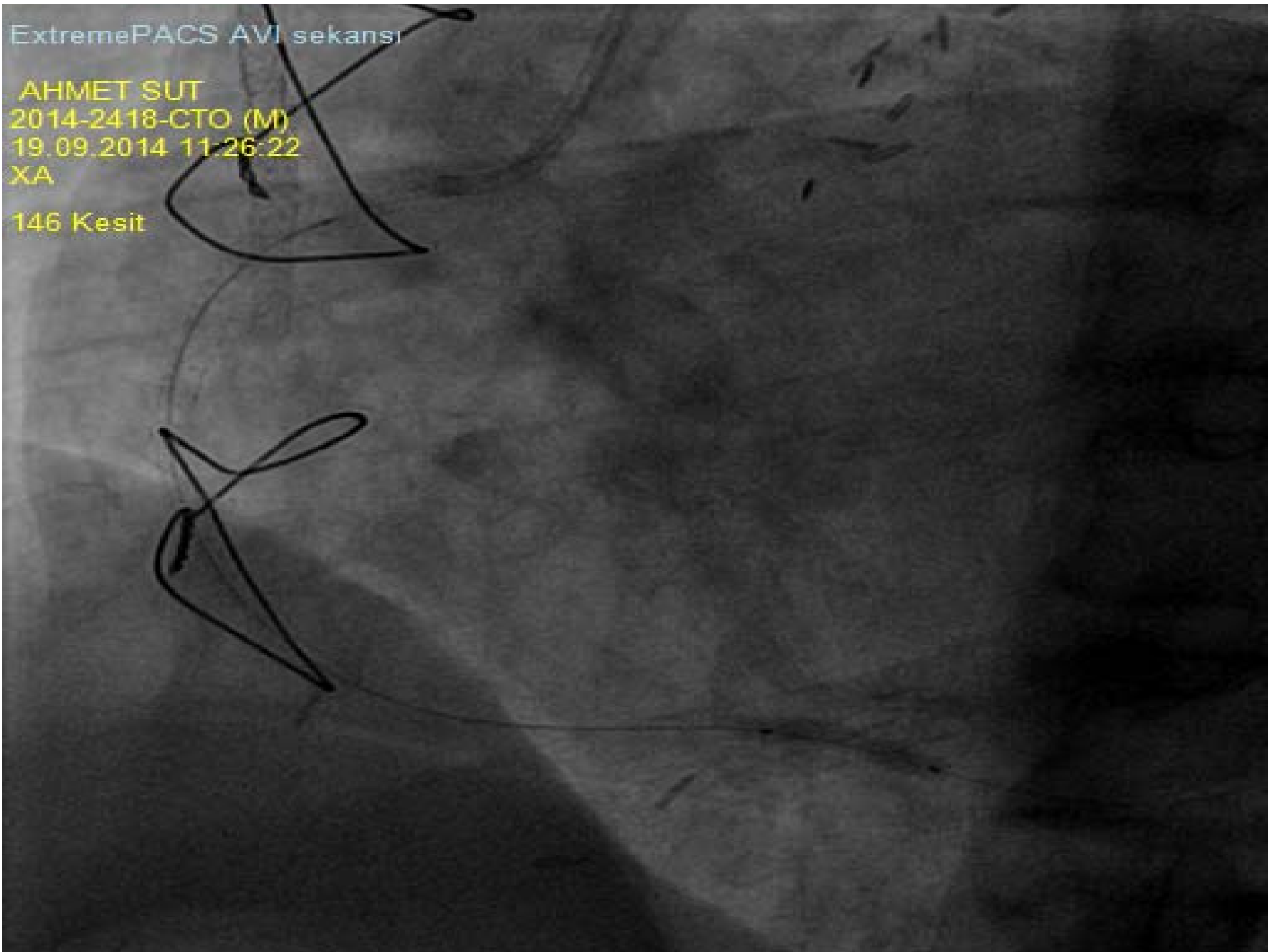

ExtremePACS AVI sekansı

AHMET SUT
2014-2418-CTO (M)
19.09.2014 11:26:22
XA

64 Kesit



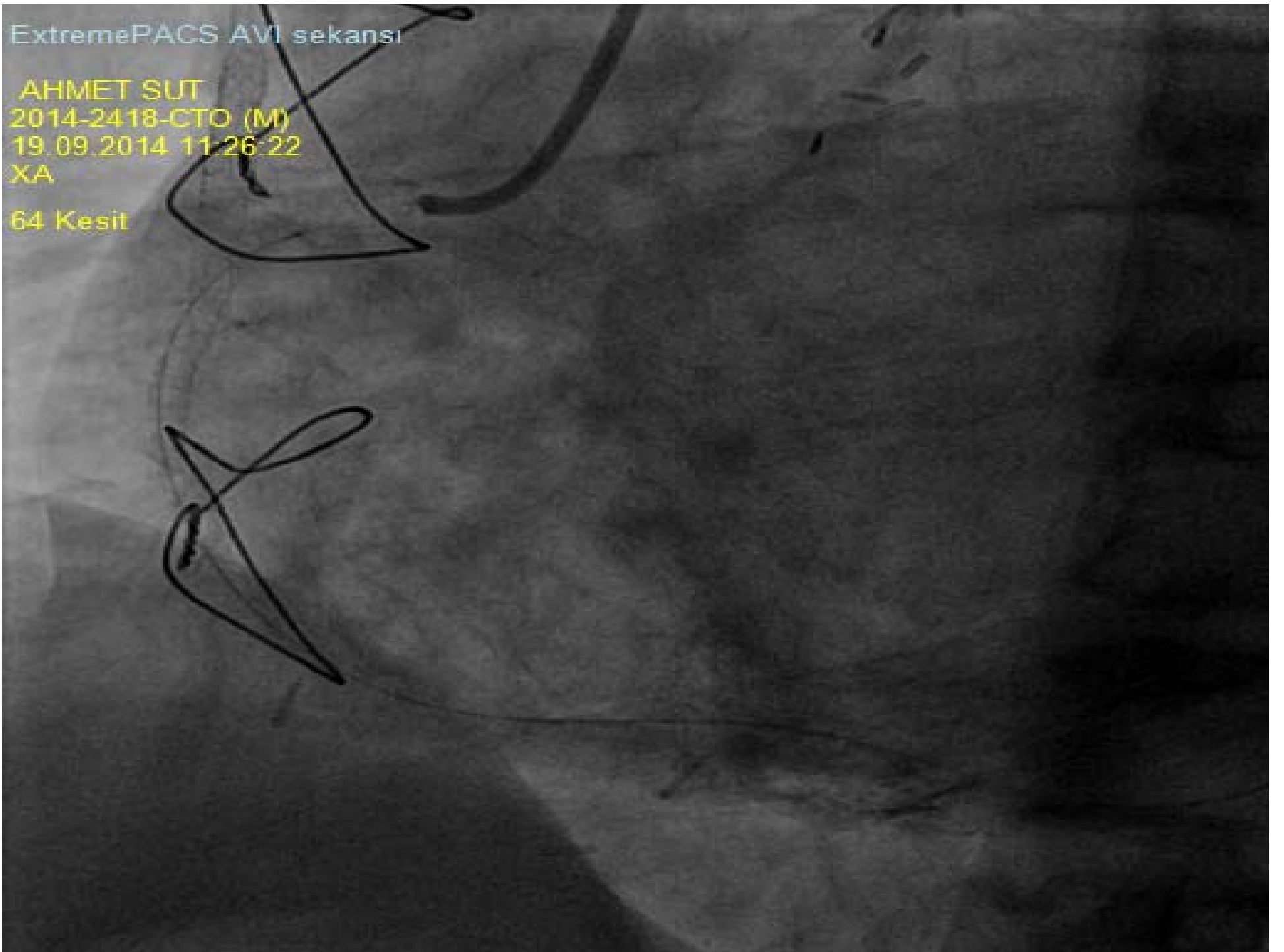

ExtremePACS AVI sekansı

AHMET SUT
2014-2418-CTO (M)
19.09.2014 11:26:22
XA

86 Kesit

ExtremePACS AVI sekansı

AHMET SUT
2014-2418-CTO (M)
19.09.2014 11:26:22
XA

37 Kesit



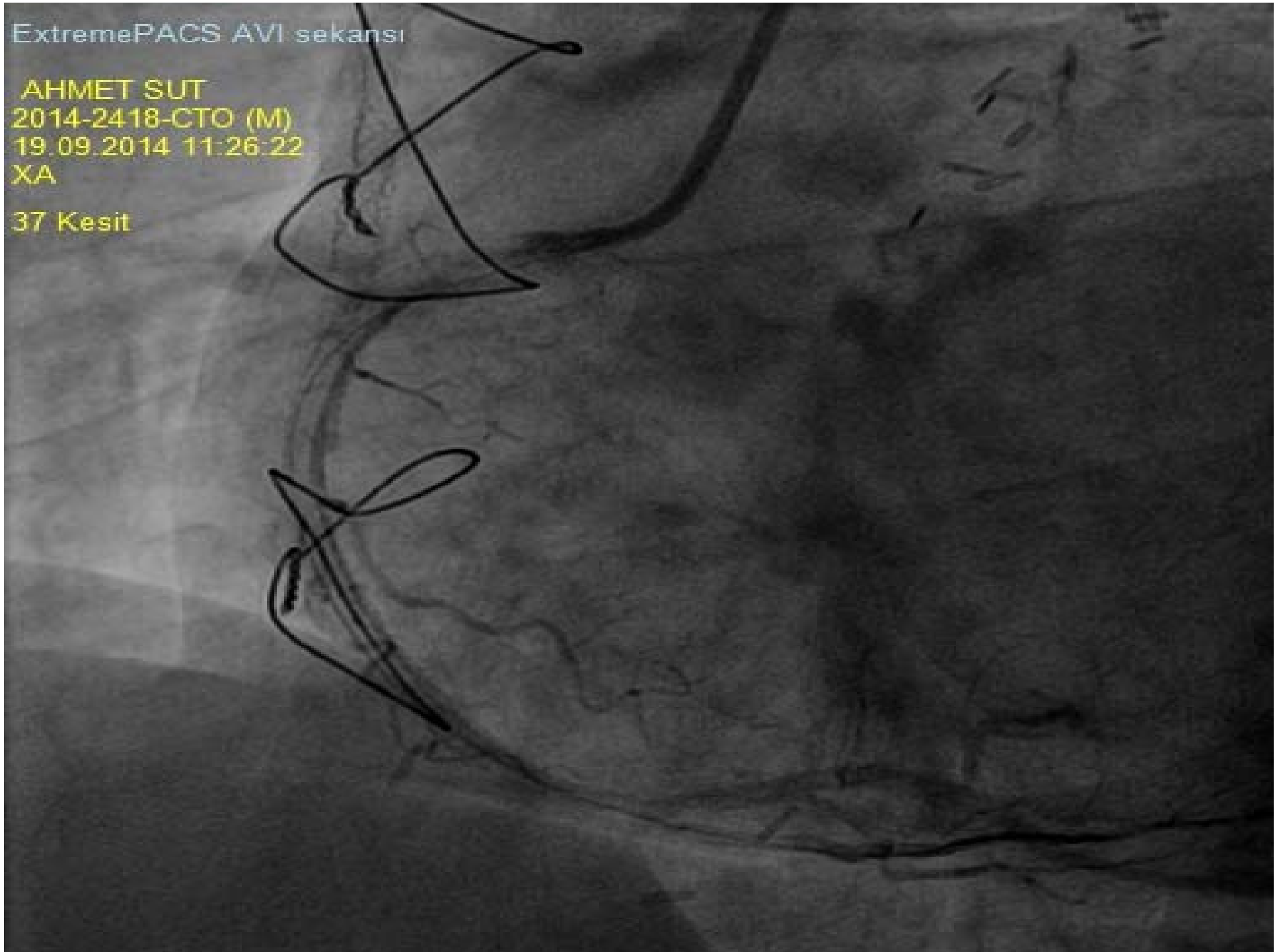

ExtremePACS AVI sekansı

AHMET SUT
2014-2418-CTO (M)
19.09.2014 11:26:22
XA

90 Kesit



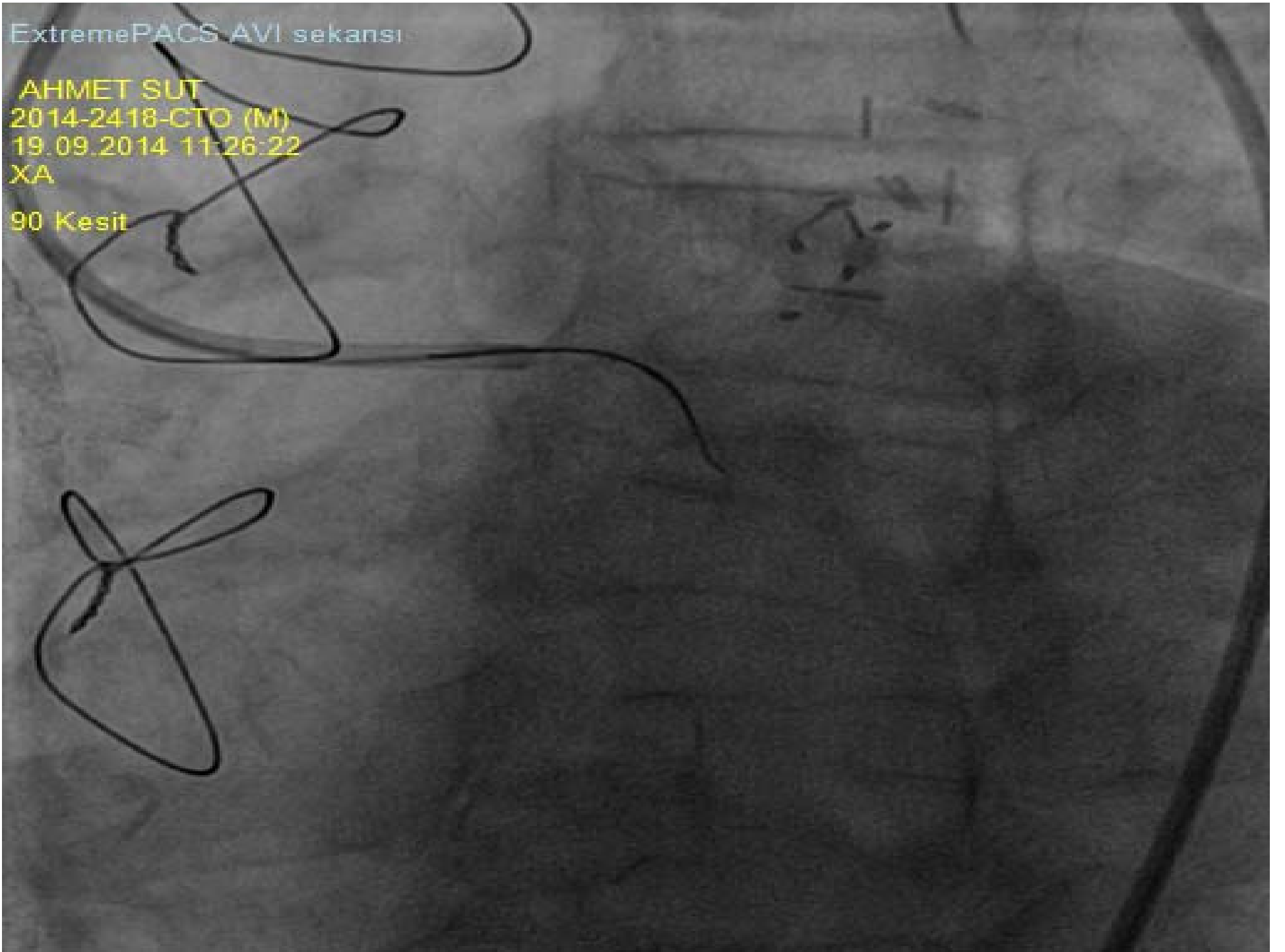

ExtremePACS AVI sekansı

AHMET SUT

2014-2418-CTO (M)

19.09.2014 11:26:22

XA

83 Kesit



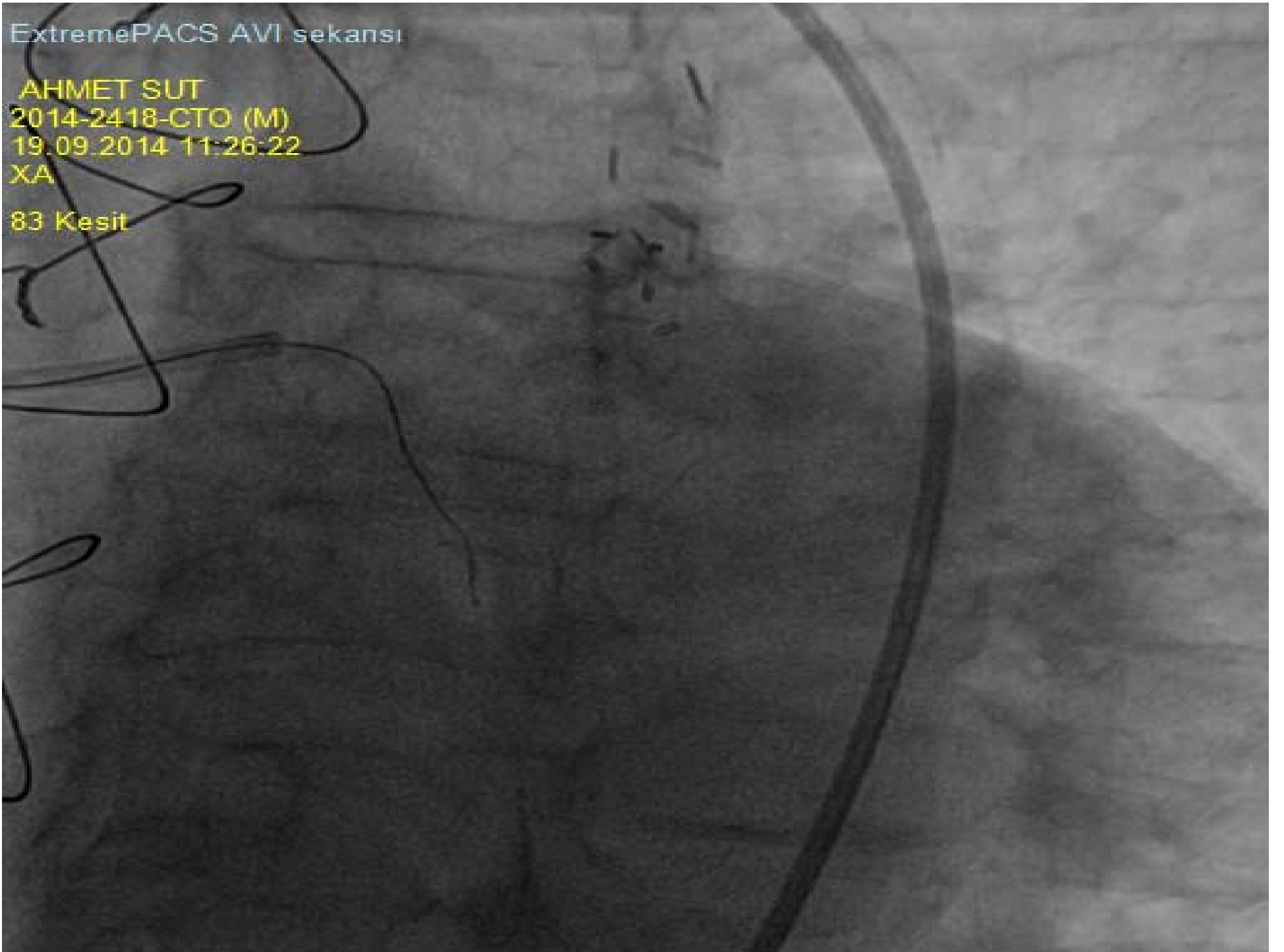

ExtremePACS AVI sekansı

AHMET SUT
2014-2418-CTO (M)
19.09.2014 11:26:22
XA

57 Kesit



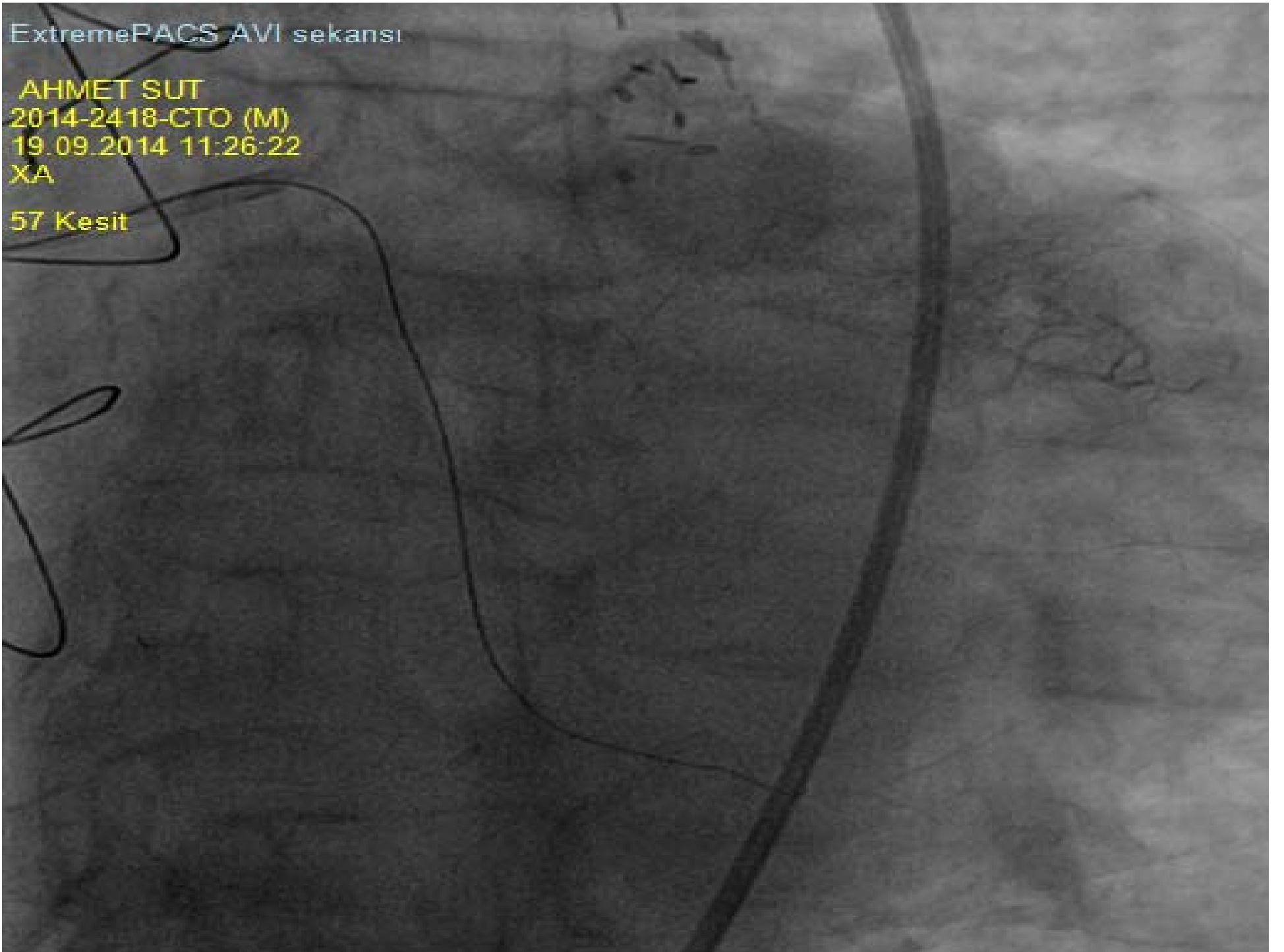

ExtremePACS AVI sekansı

AHMET SUT
2014-2418-CTO (M)
19.09.2014 11:26:22
XA

54 Kesit



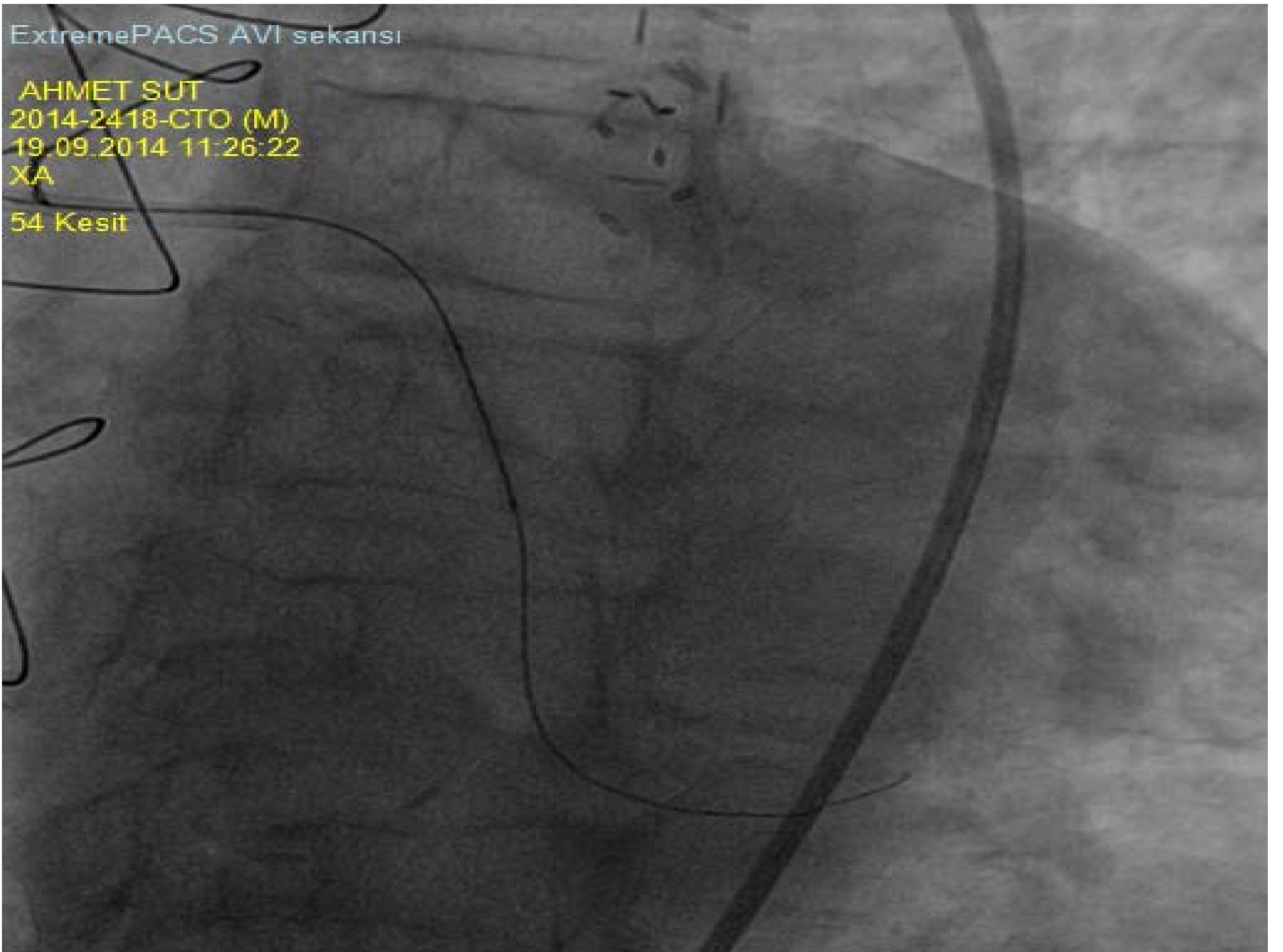

ExtremePACS AVI sekansı

AHMET SUT
2014-2418-CTO (M)
19.09.2014 11:26:22
XA

43 Kesit



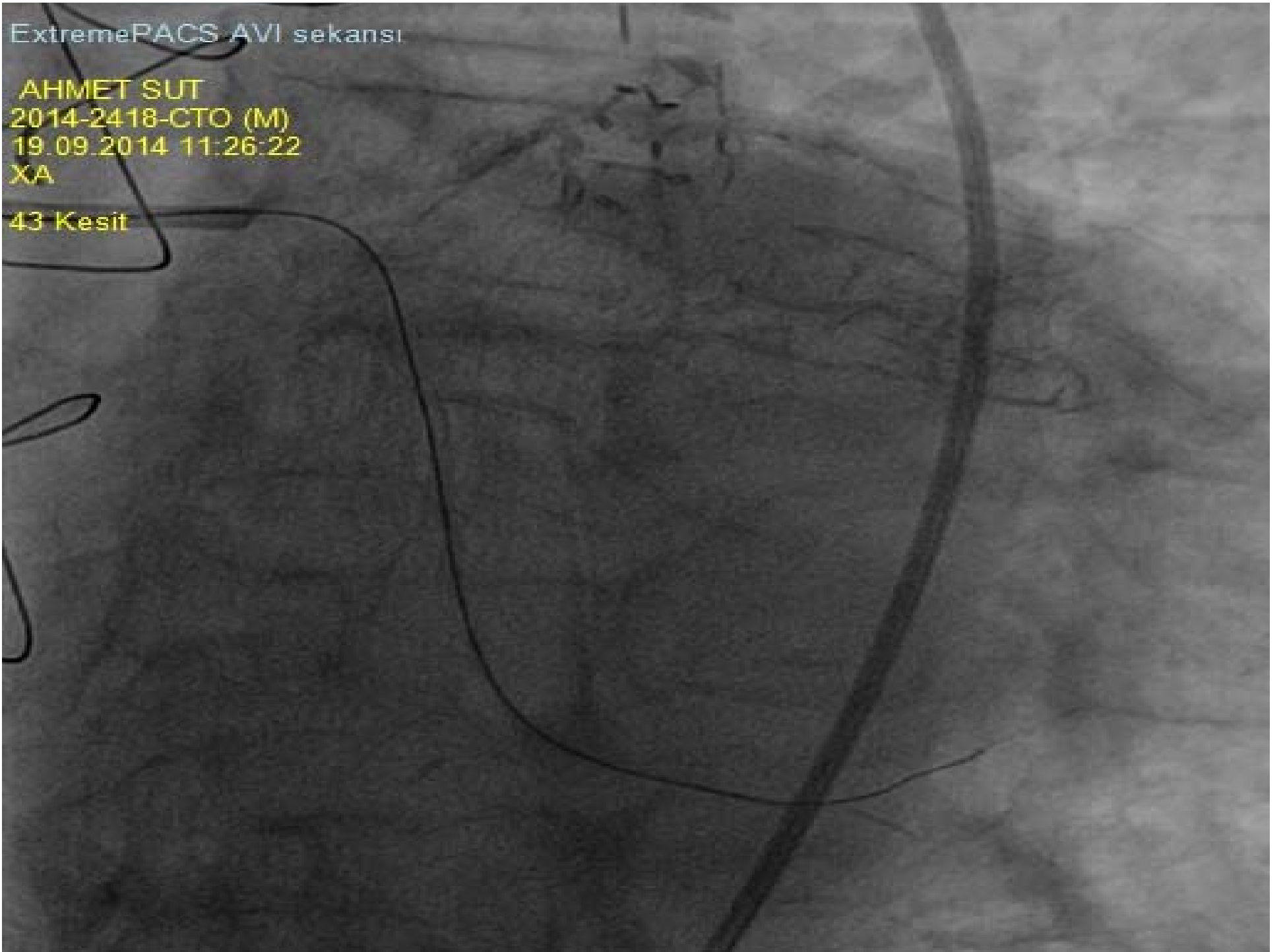

ExtremePACS AVI sekansı

AHMET SUT

2014-2418-CTO (M)

19.09.2014 11:26:22

XA

5 Kesit



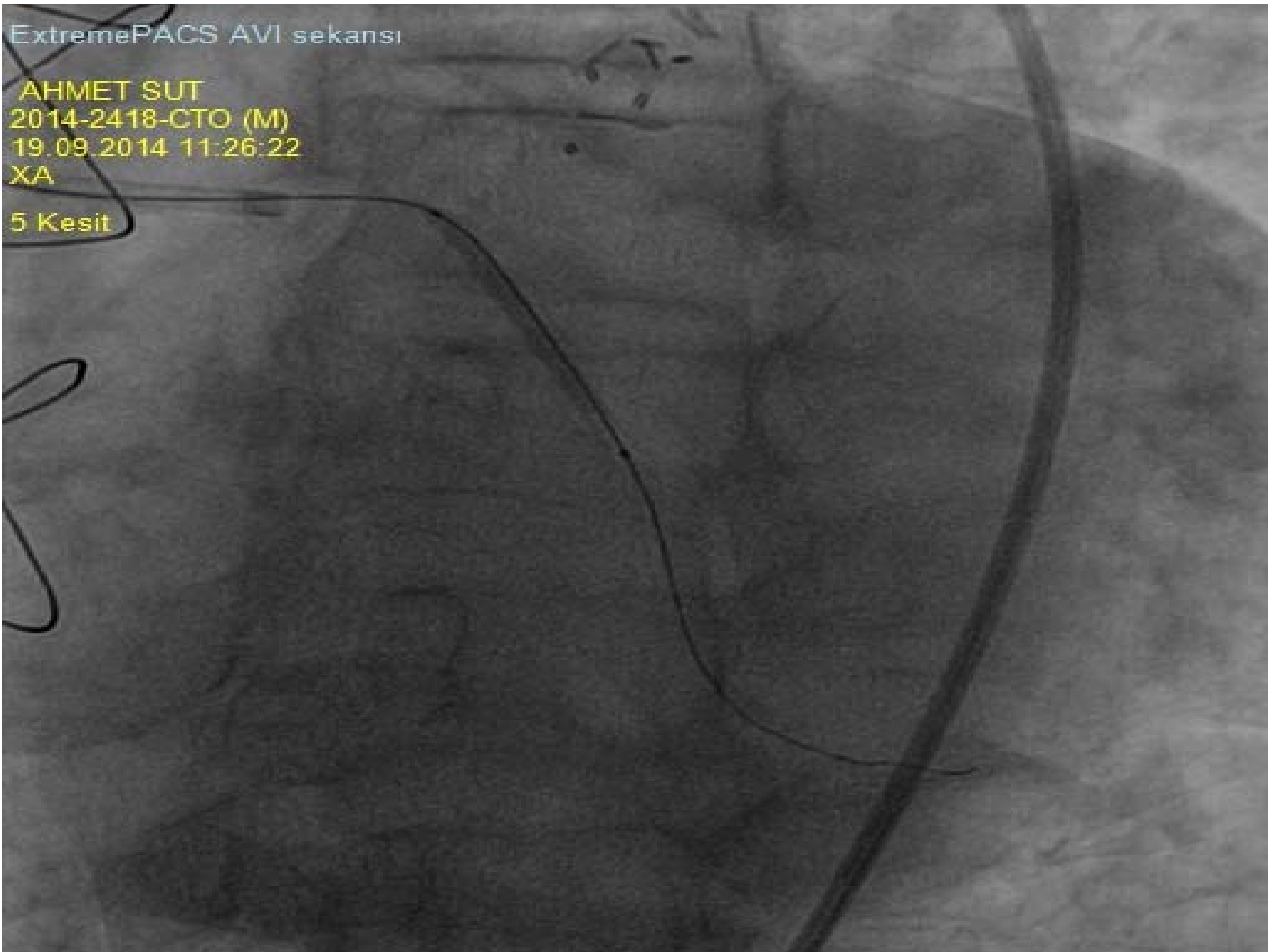

ExtremePACS AVI sekansı

AHMET SUT
2014-2418-CTO (M)
19.09.2014 11:26:22
XA

51 Kesit

